

AD/RF LAT





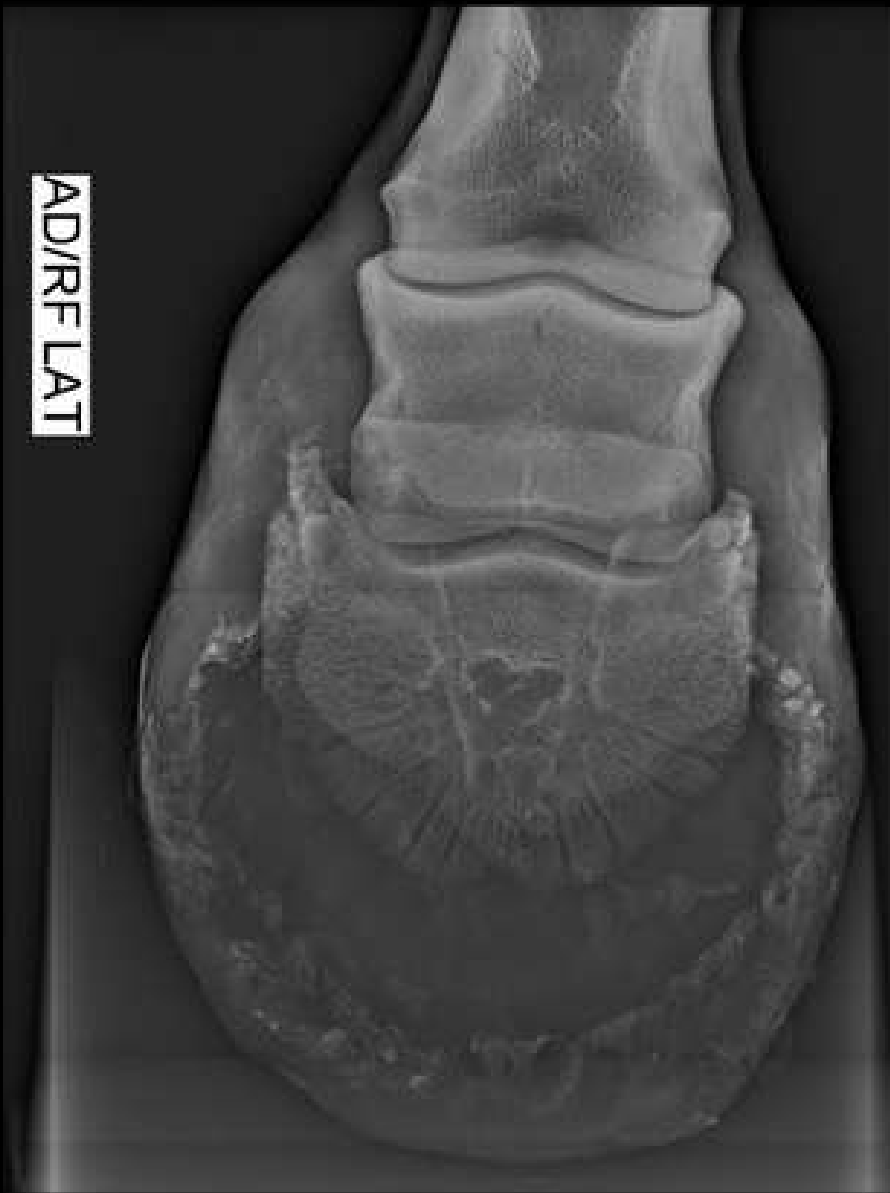

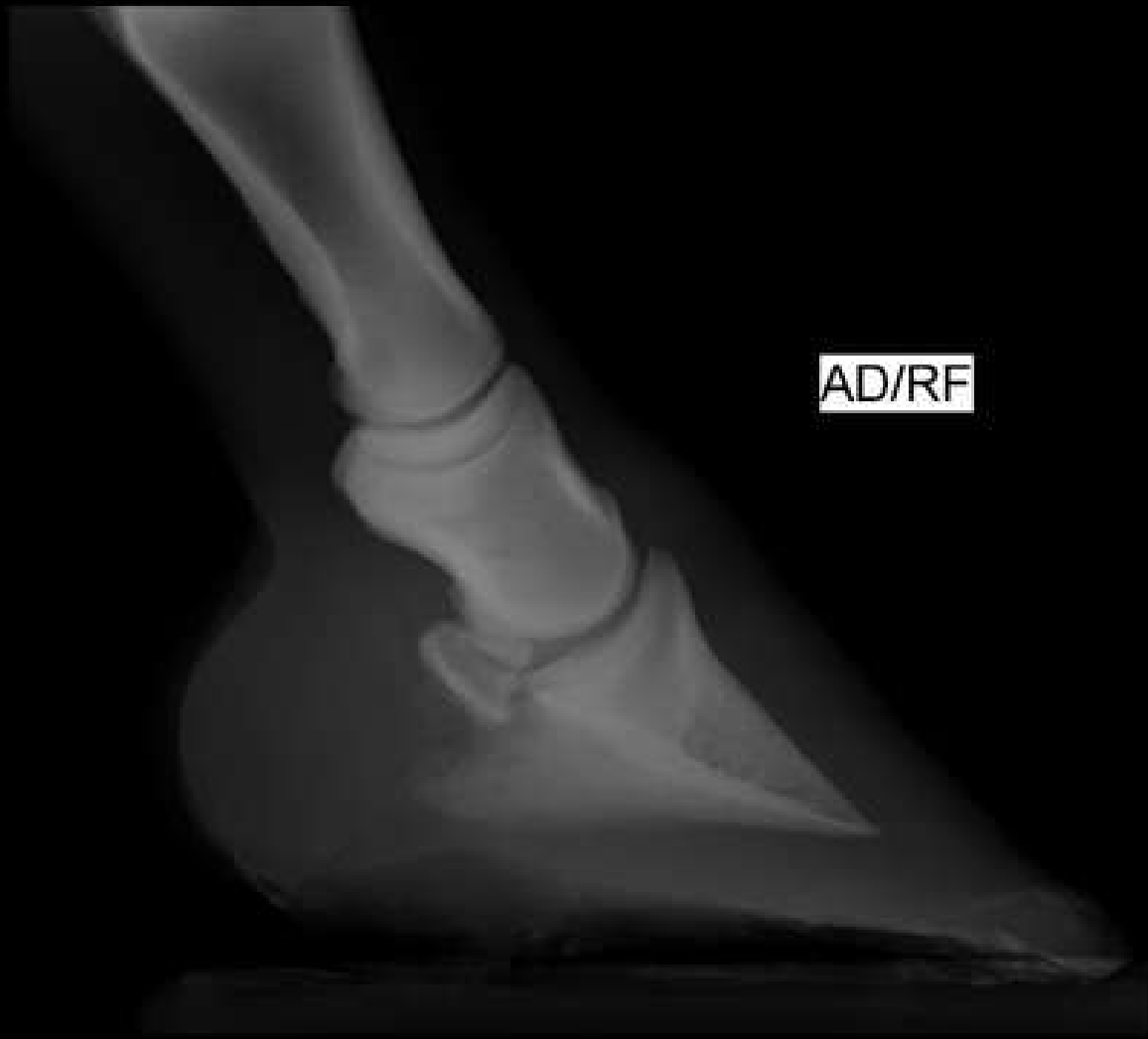

AD/RF

A lateral radiograph of a horse's knee joint. The image shows the distal femur at the top, the patella in the middle, and the tibia below. The joint space is visible between the bones. The text 'AD/RF LAT' is overlaid on the left side of the image.

AD/RF LAT



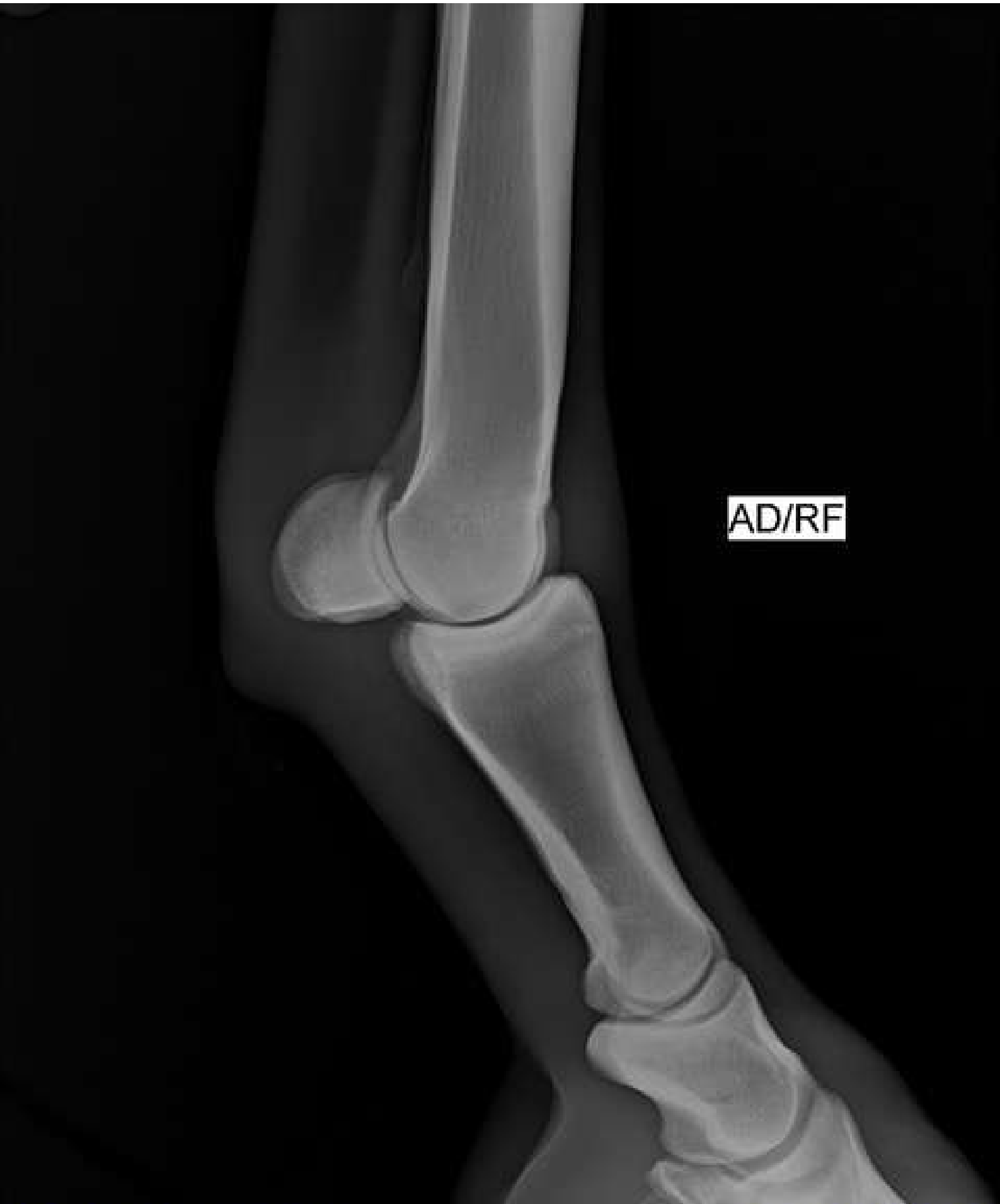

AD/RF

PD/RH LAT



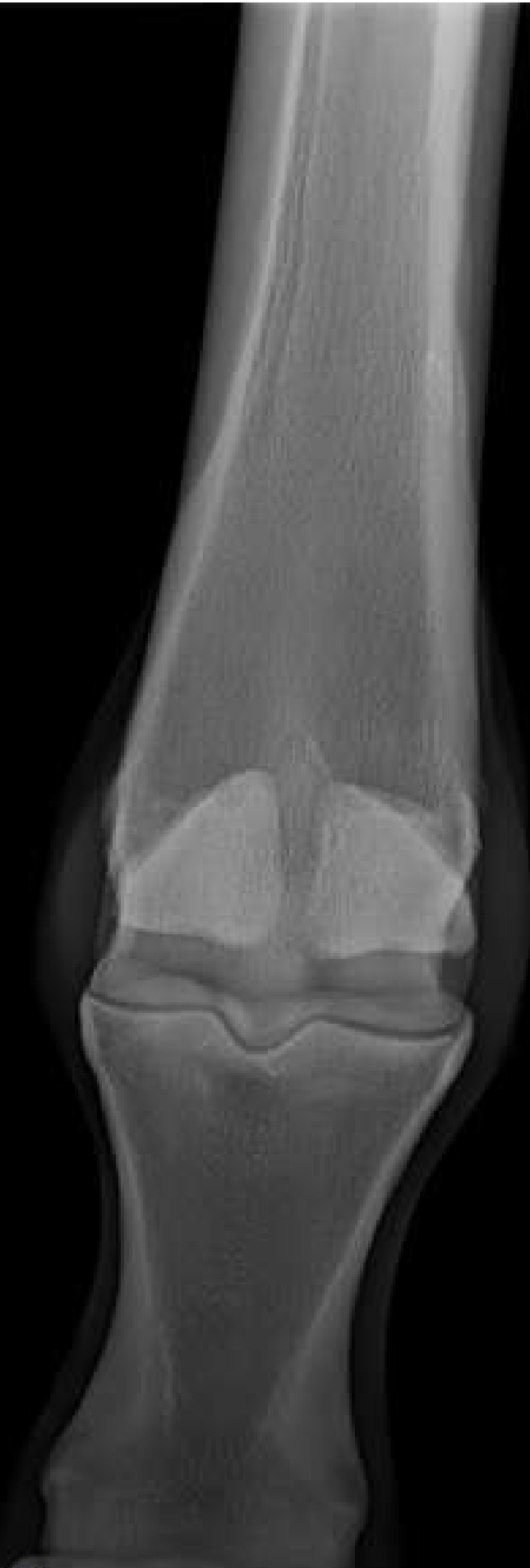

PD/RH



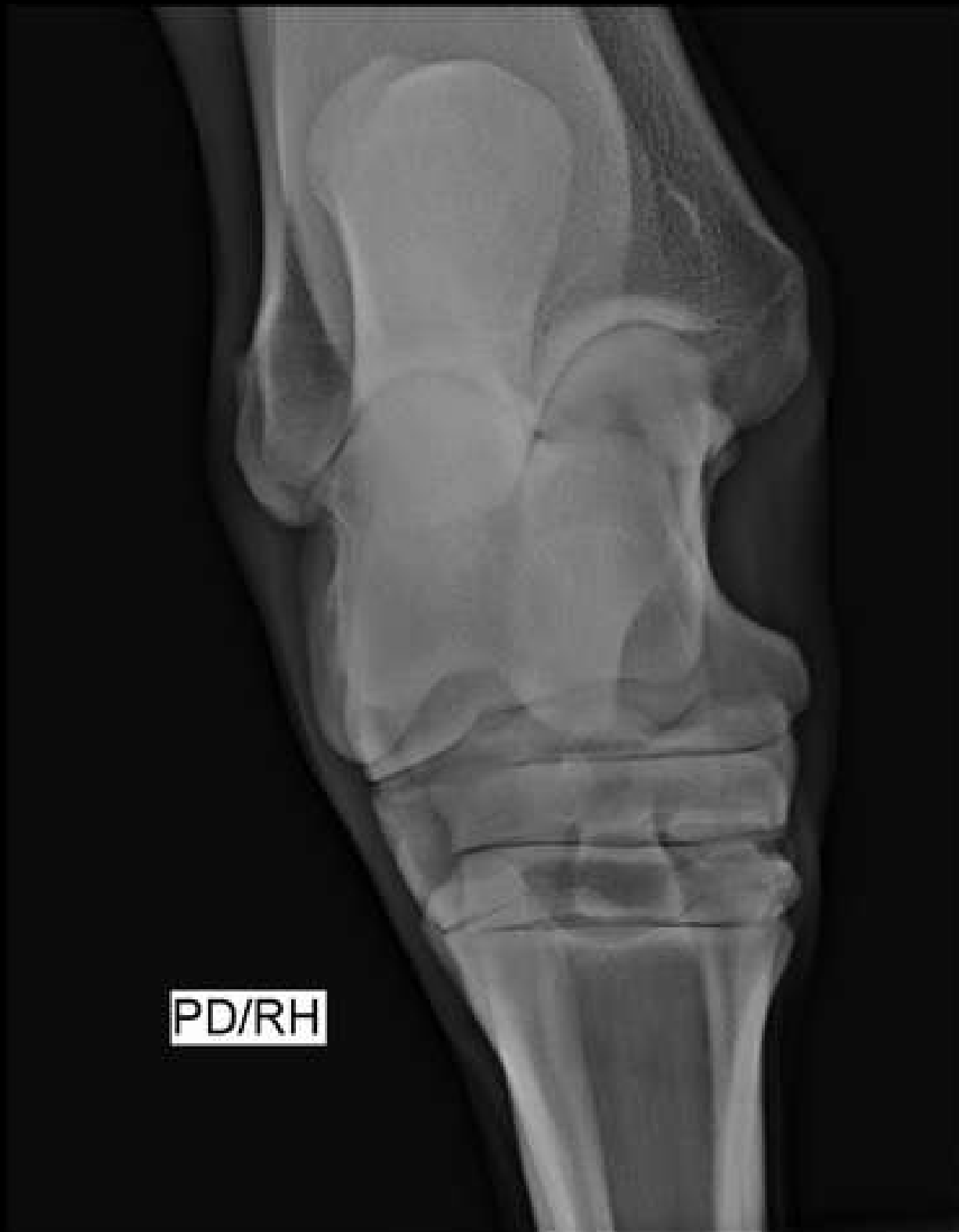

PD/RH



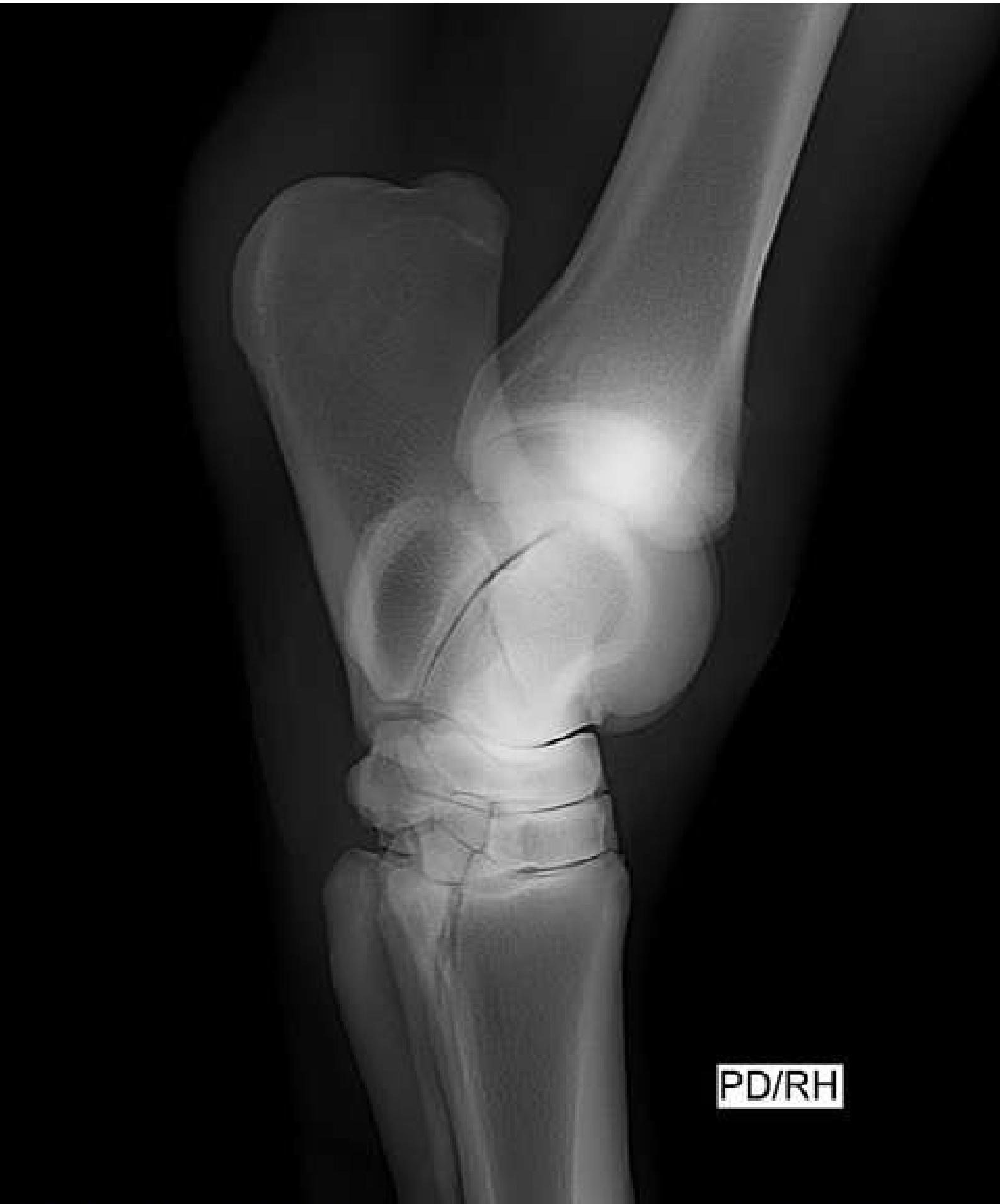

PD/RH



PD/RH

PD/RH



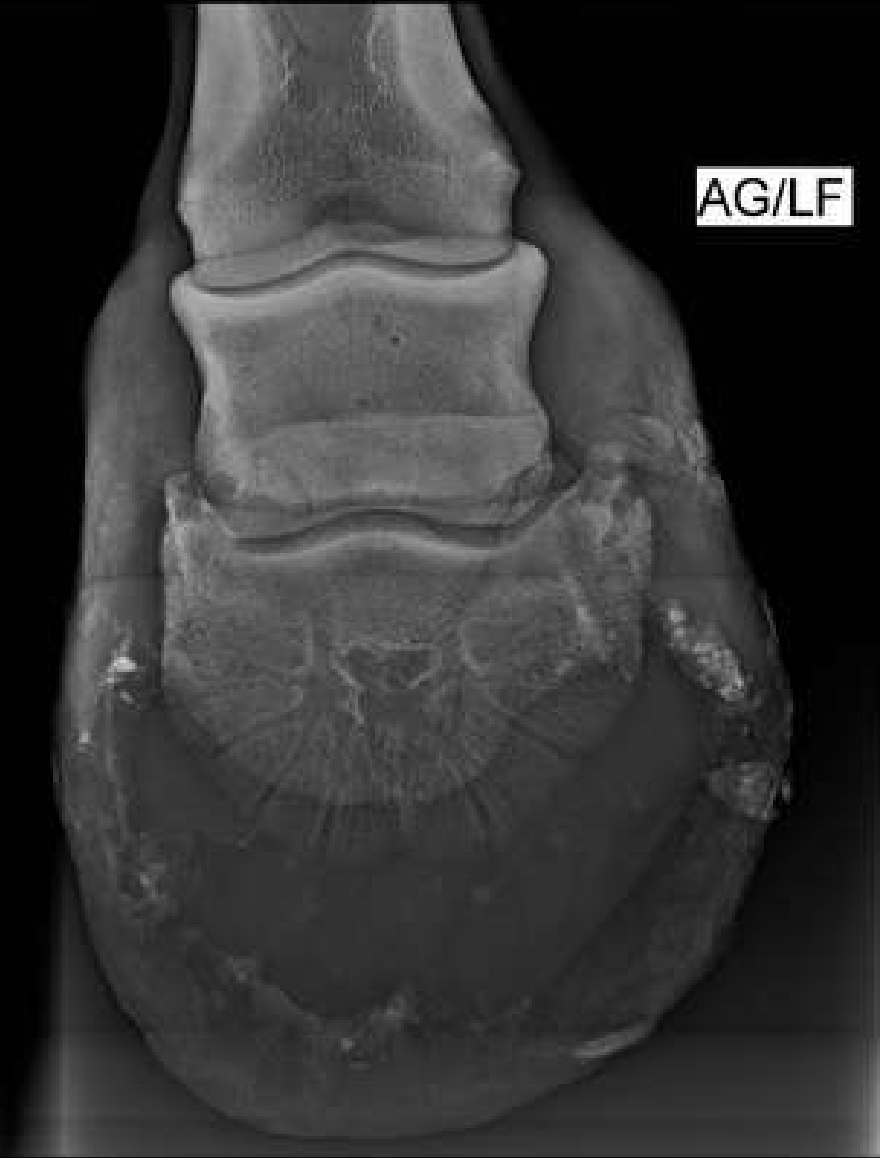

AG/LF

AG/LF





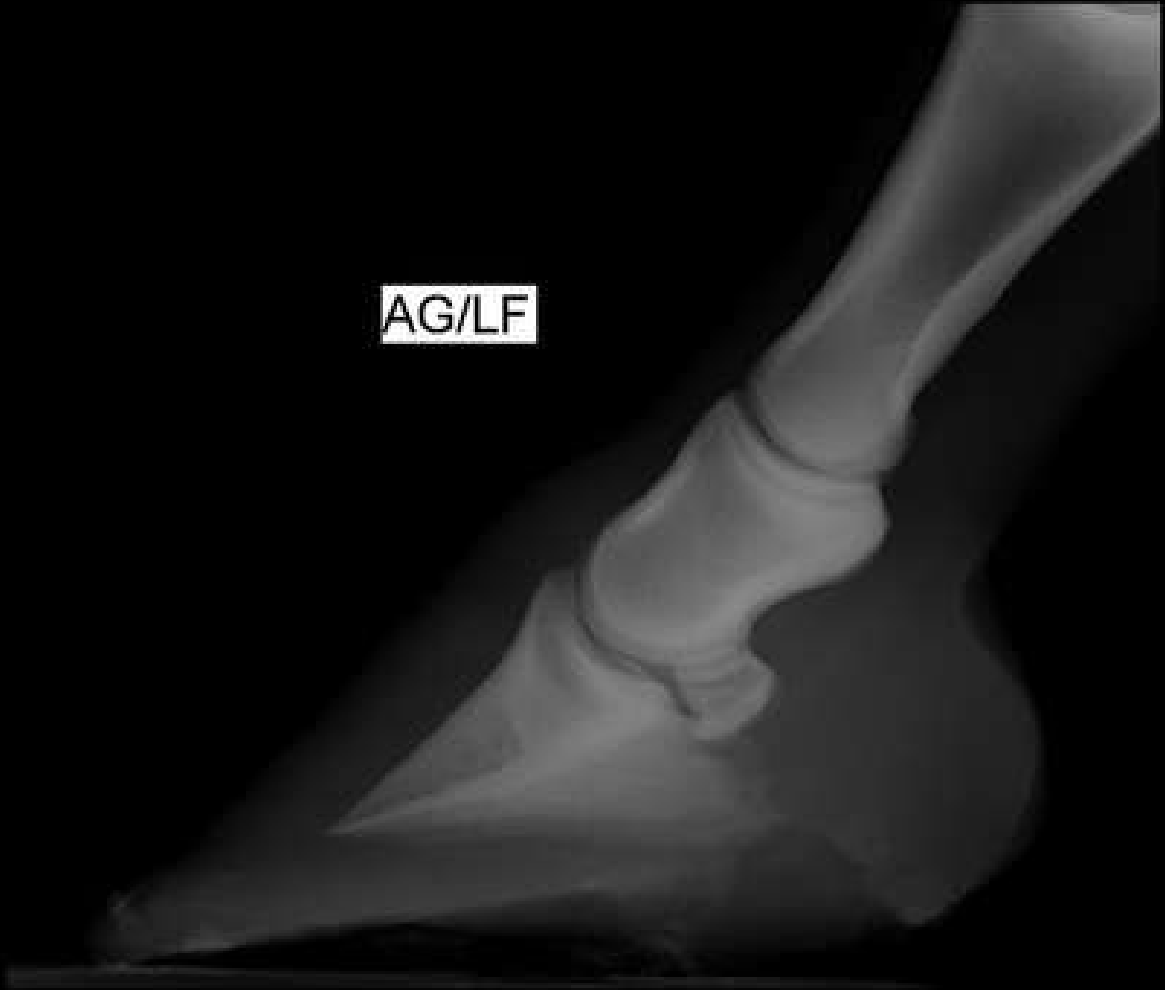

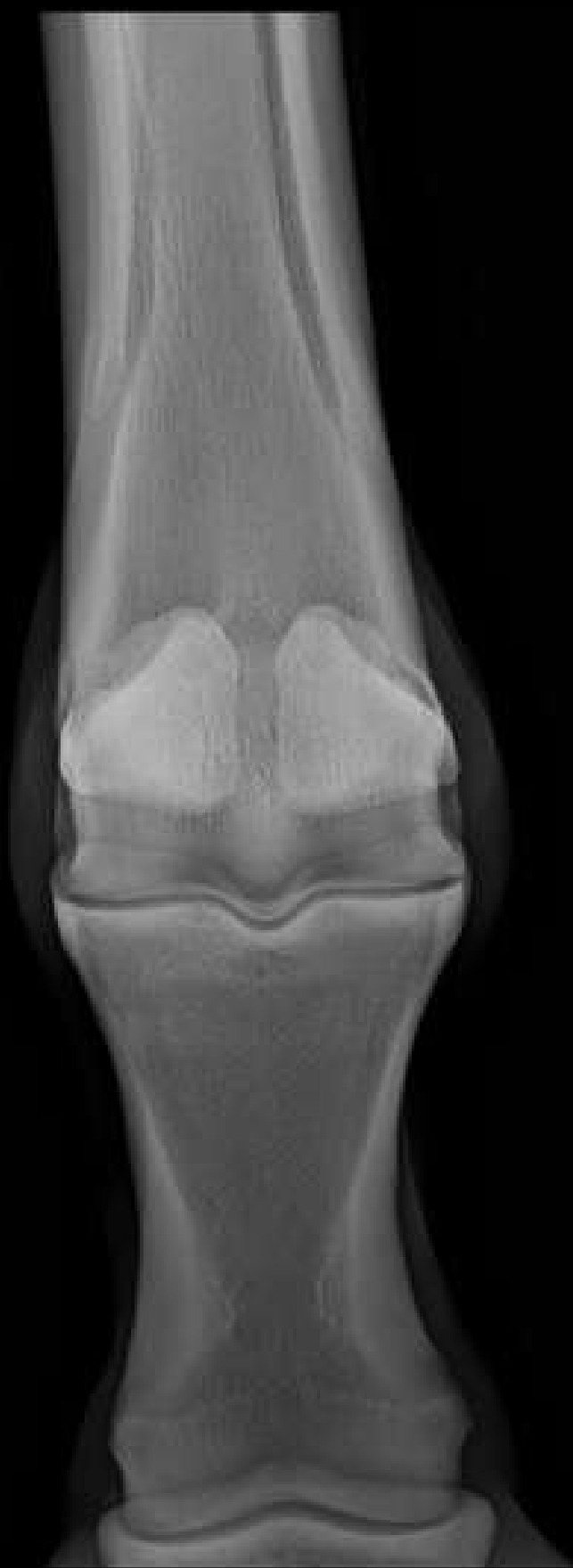

AG/LF LAT



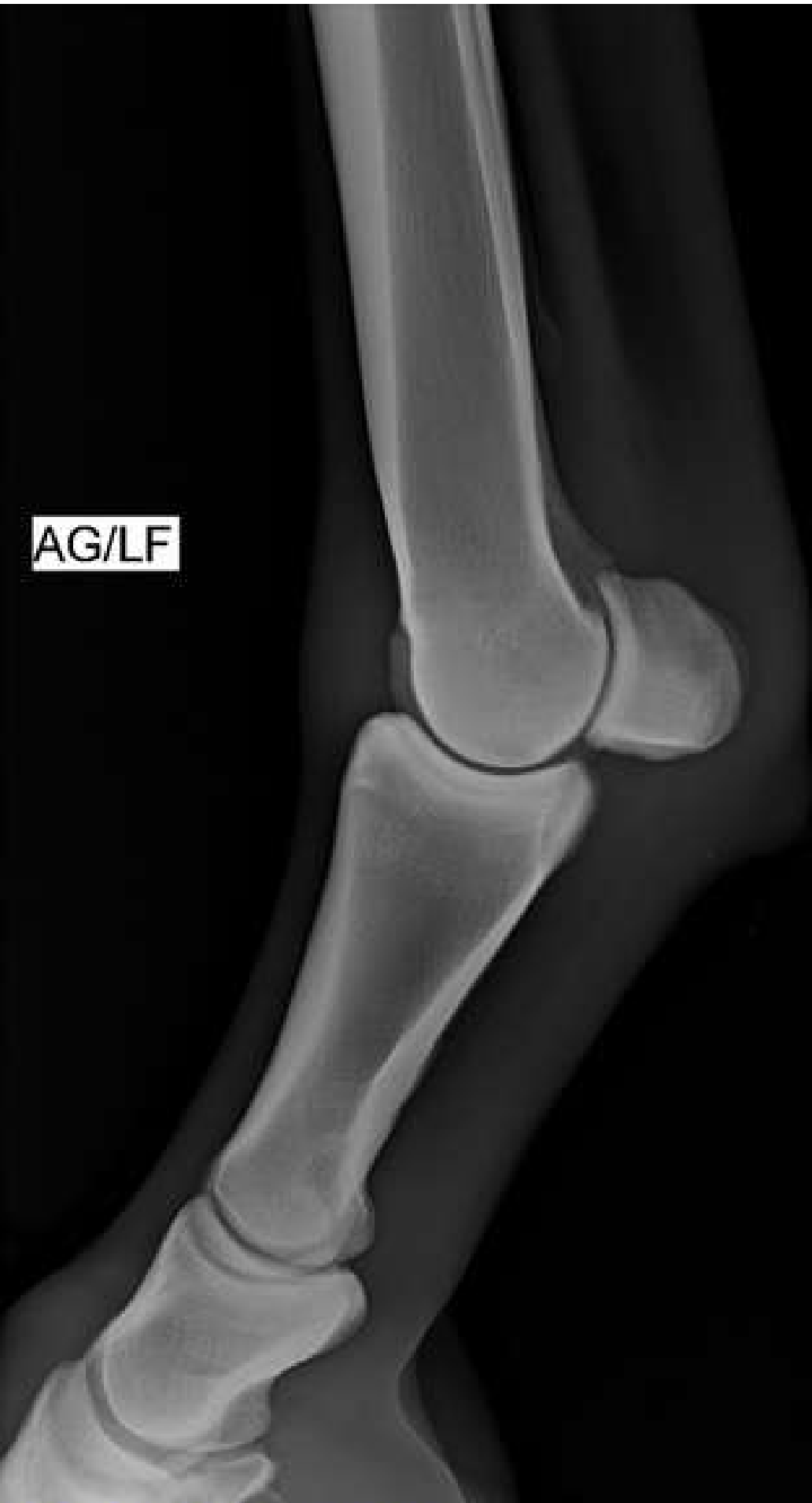

AG/LF

PG/LH LAT



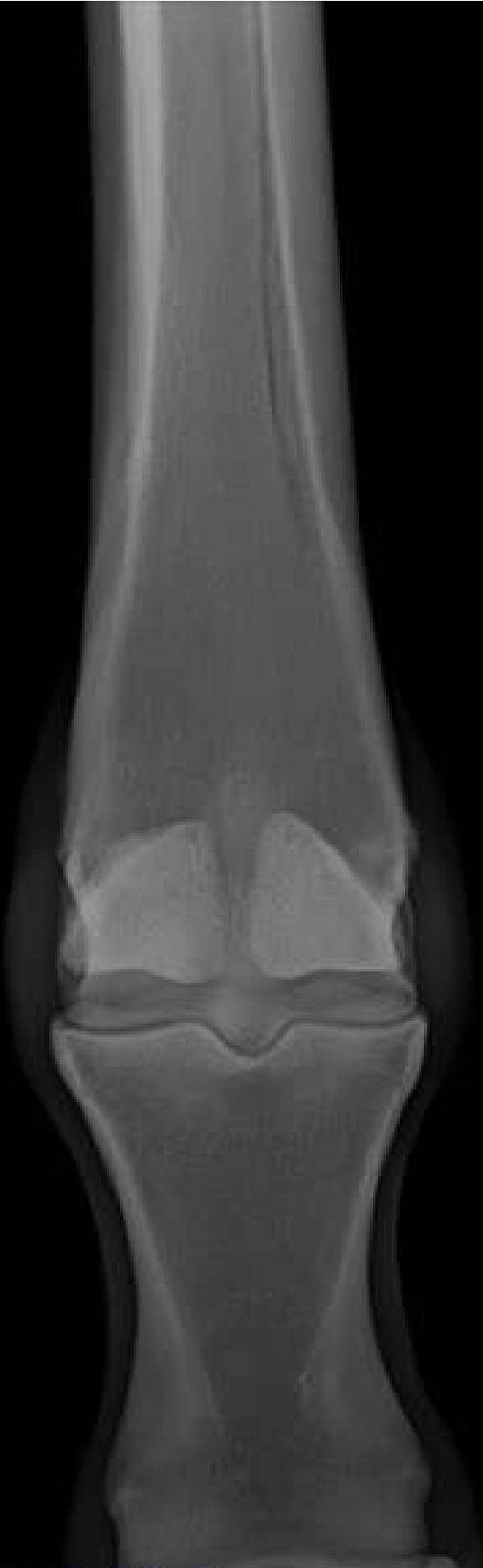

PG/LH







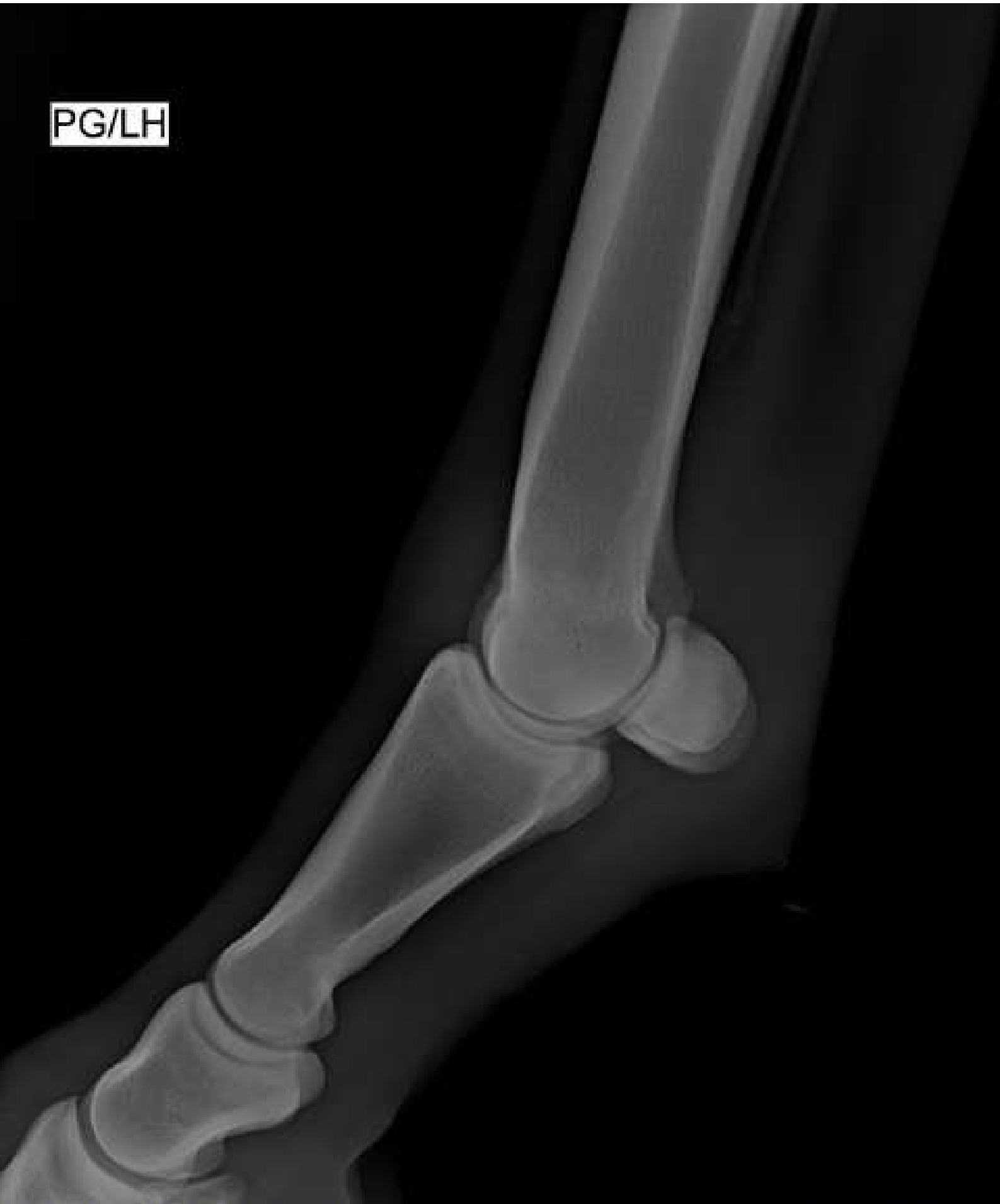

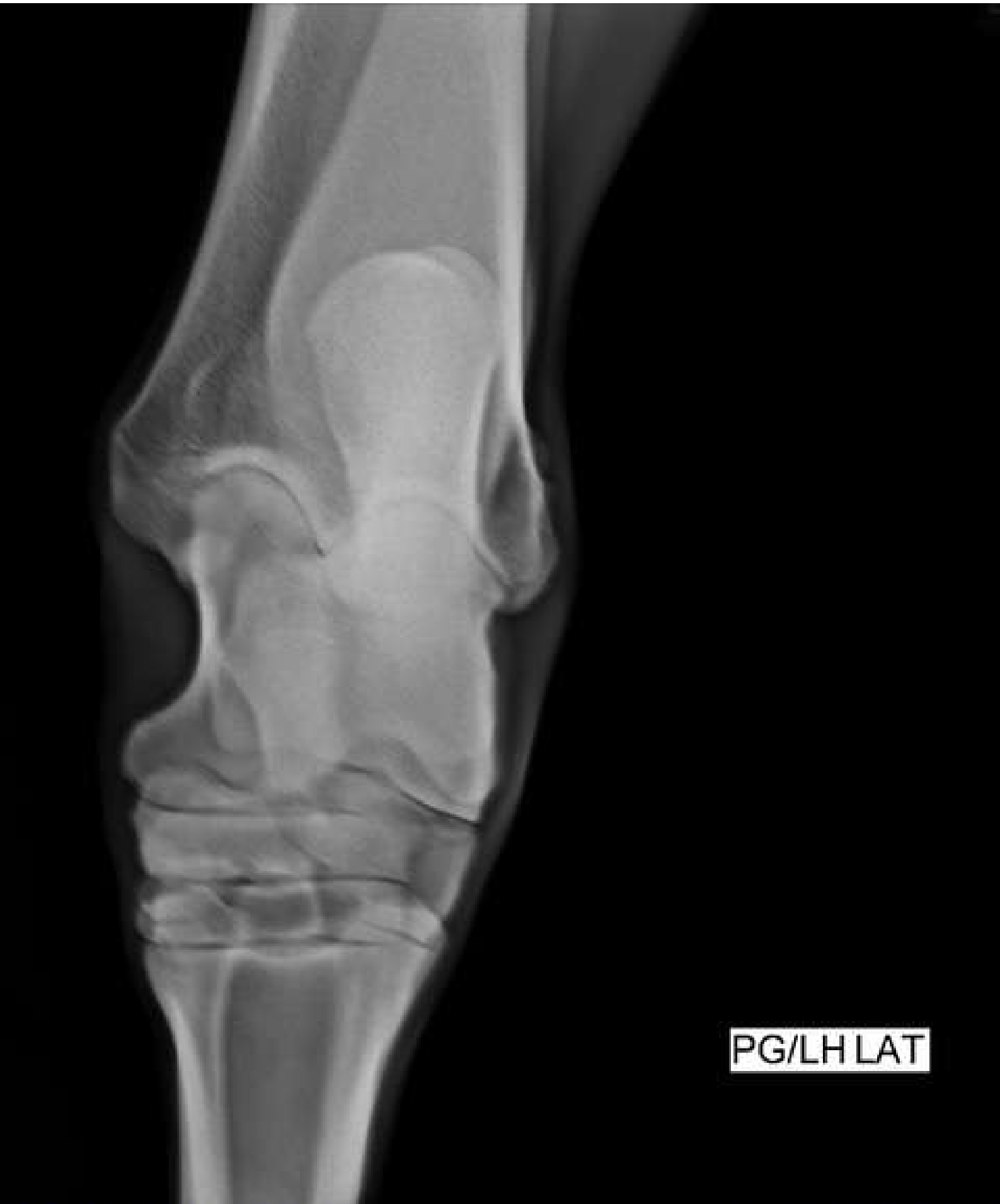

PG/LH LAT



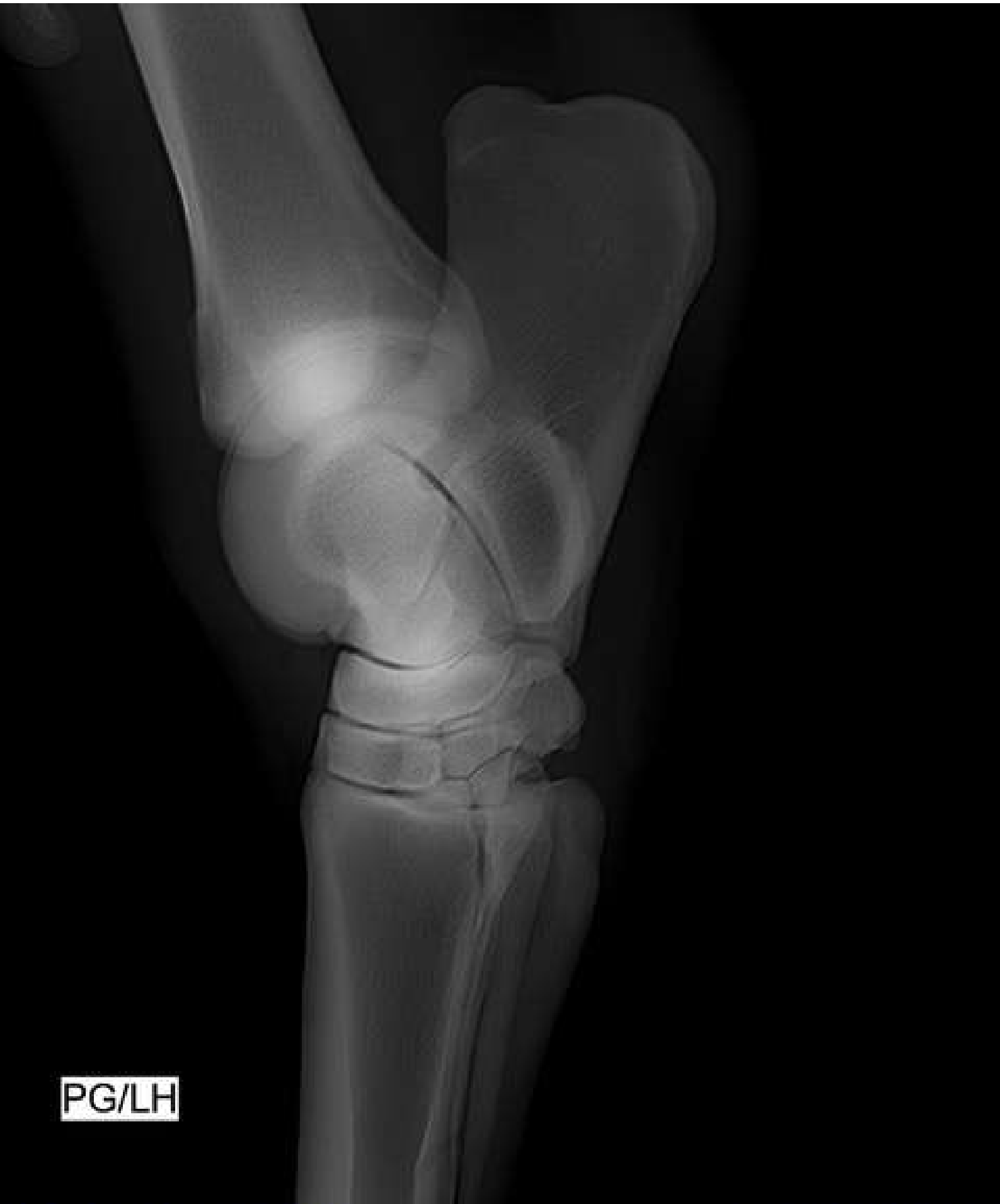

PG/LH

PG/LH



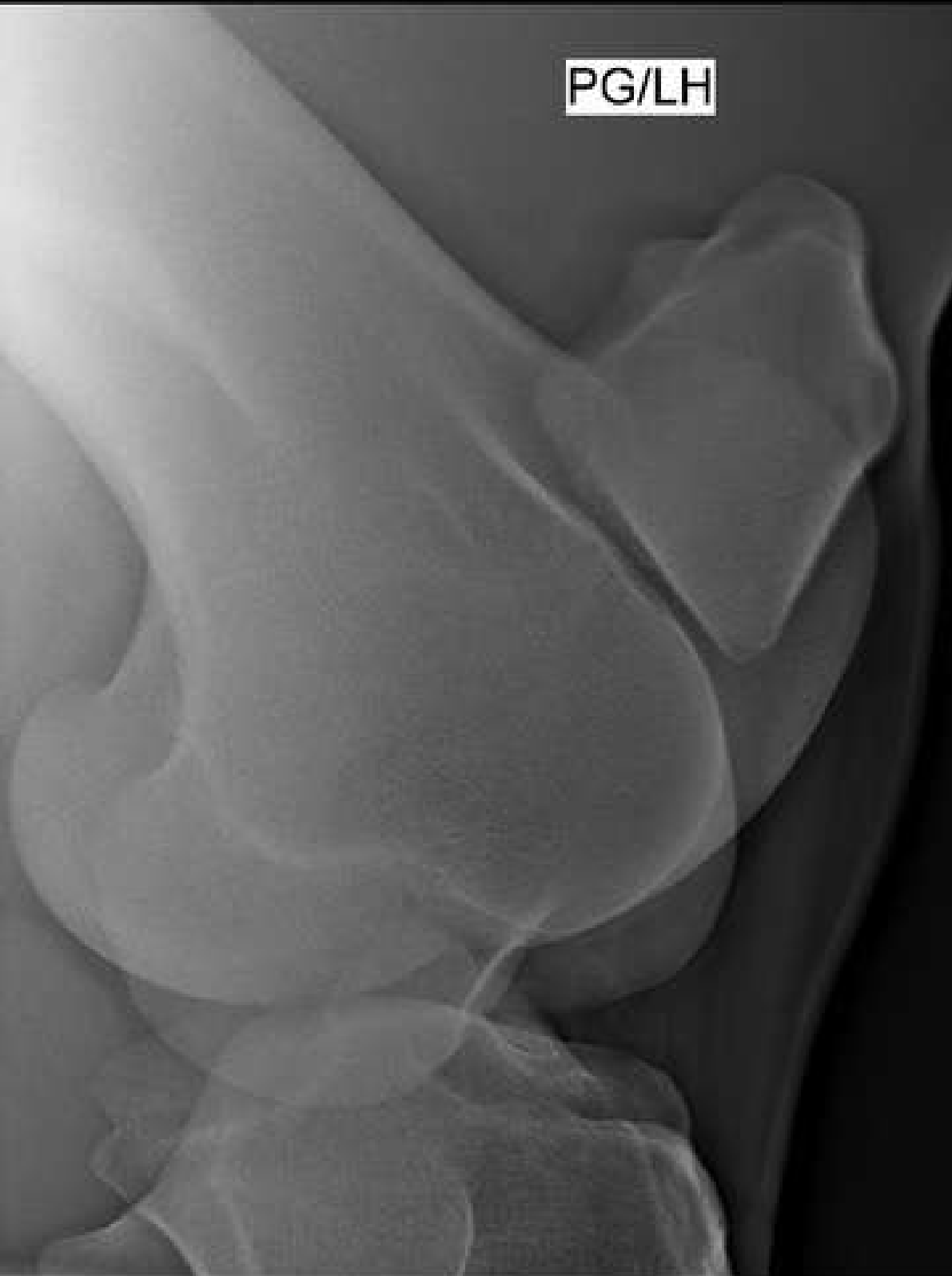

PG/LH