

BAKKER - ECLYPSE DES FORETS  
31371

Equitom Orthopedie  
L\_FOREFOOT\_LM  
09-Aug-24  
2:05:50 PM

L

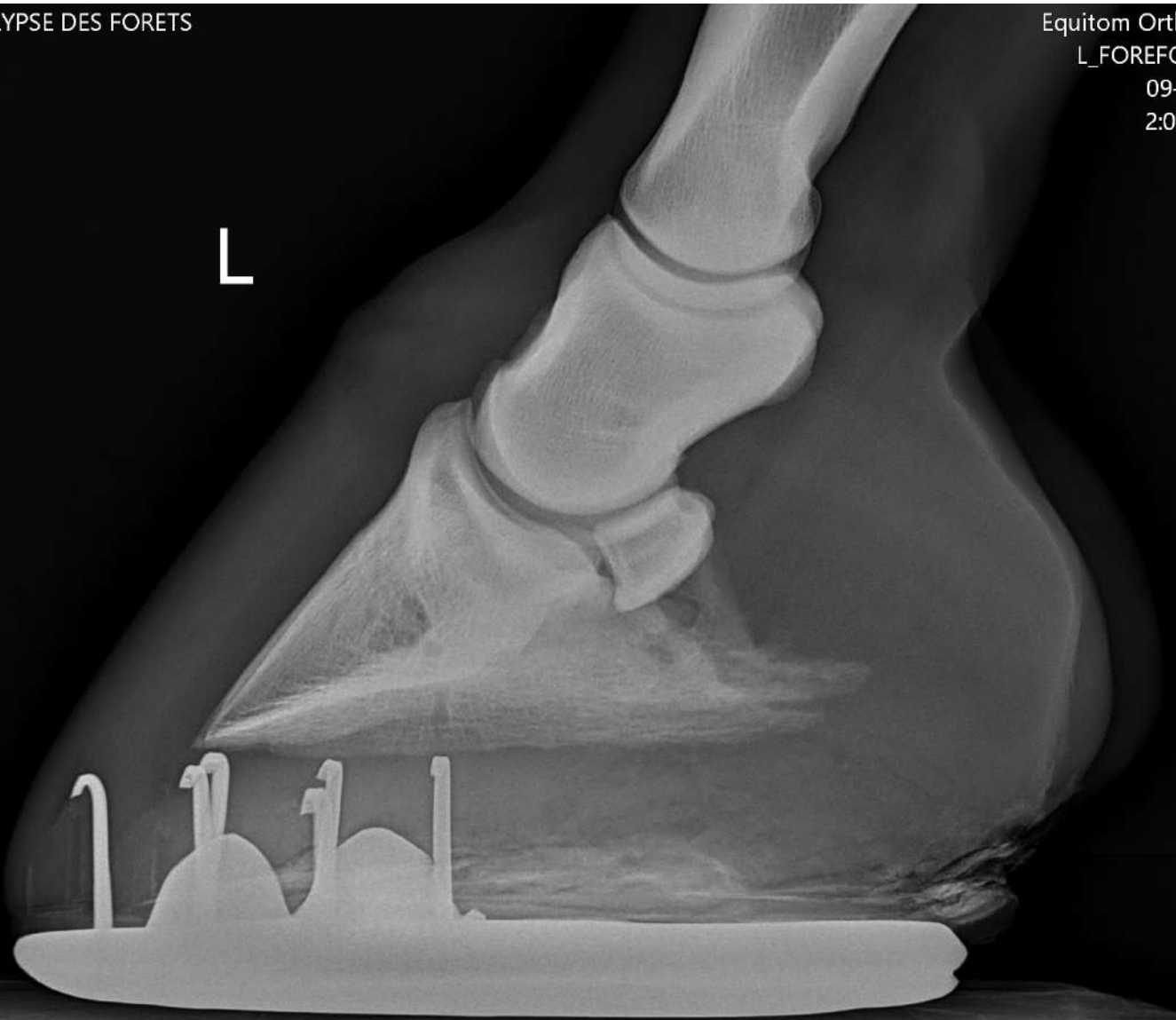

BAKKER - ECLYPSE DES FORETS  
31371

Equitom Orthopedie  
L\_FOREFOOT\_DP  
09-Aug-24  
2:07:25 PM

L

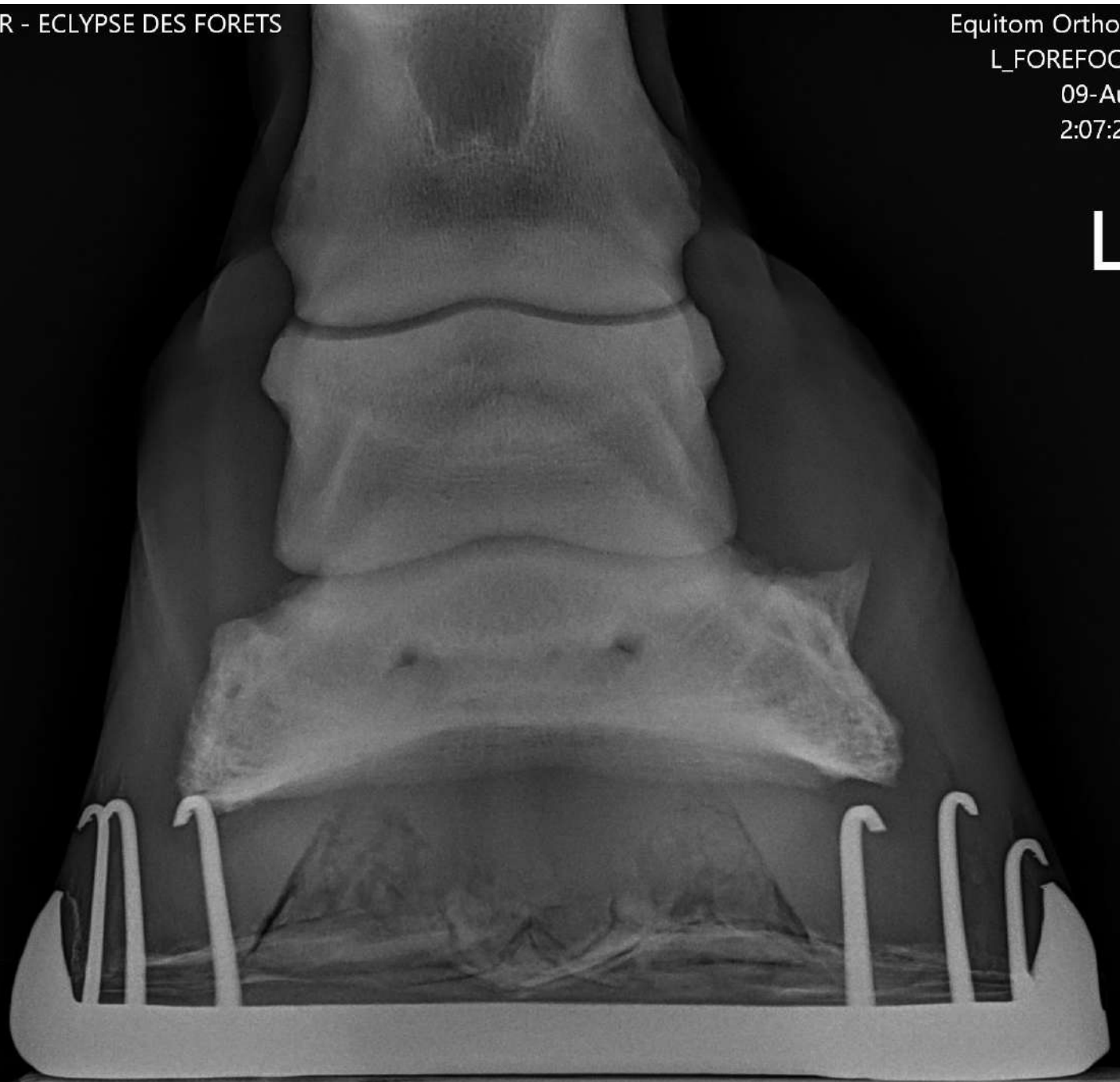

BAKKER - ECLYPSE DES FORETS  
31371

Equitom Orthopédie  
R\_FOREFOOT\_LM  
09-Aug-24  
2:07:35 PM

R

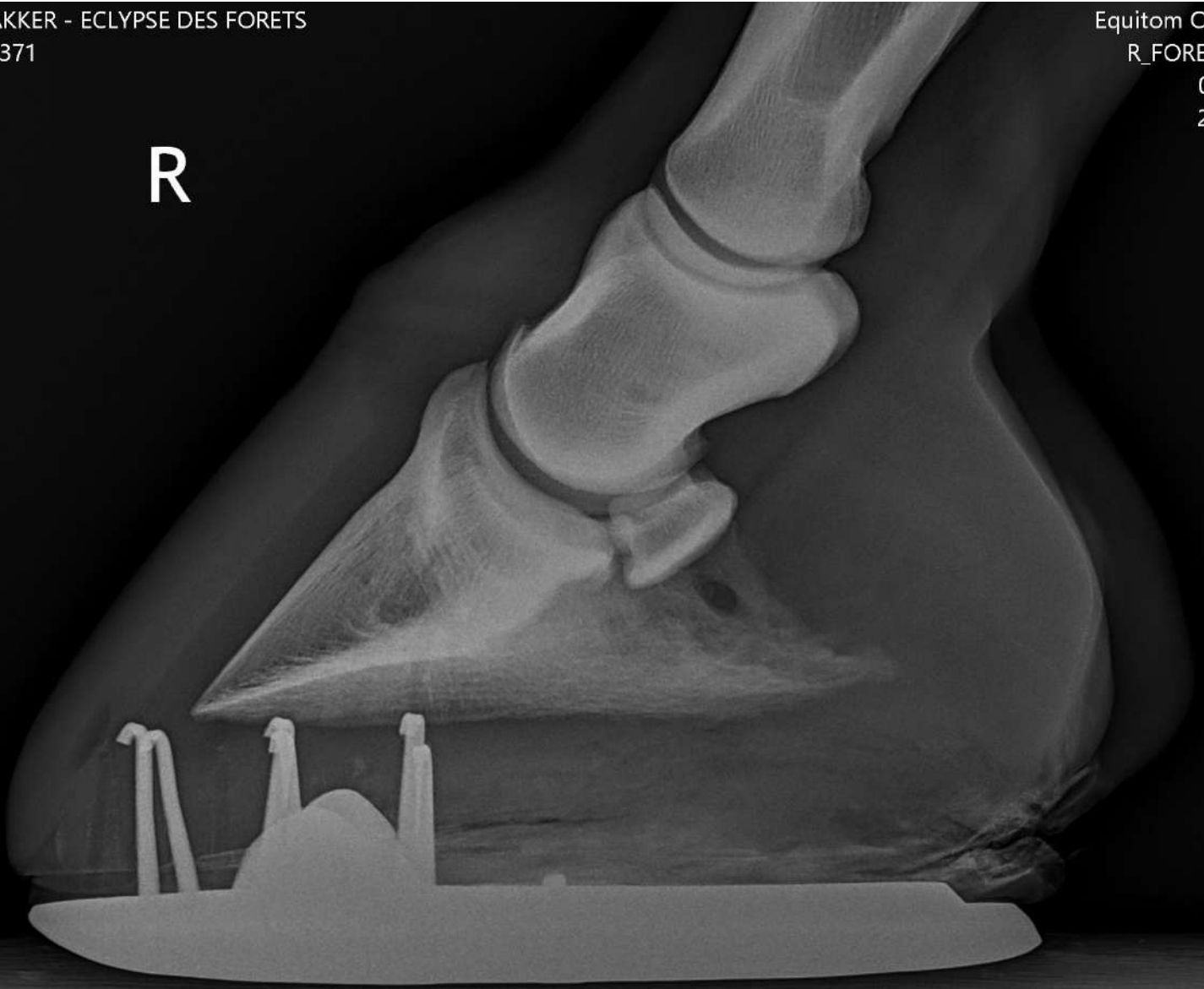

BAKKER - ECLYPSE DES FORETS  
31371

Equitom Orthopedie  
R\_FOREFOOT\_DP  
09-Aug-24  
2:07:51 PM

R

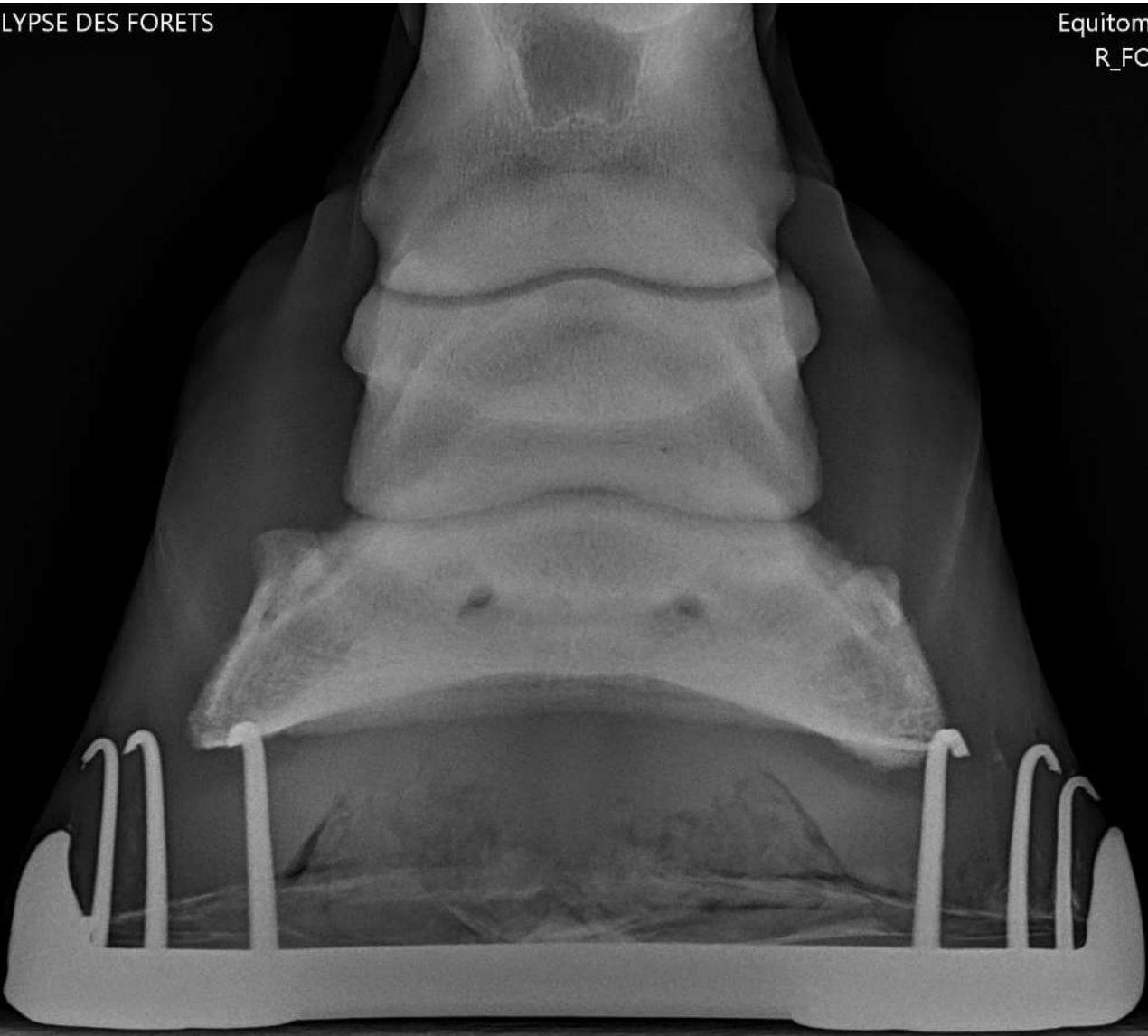

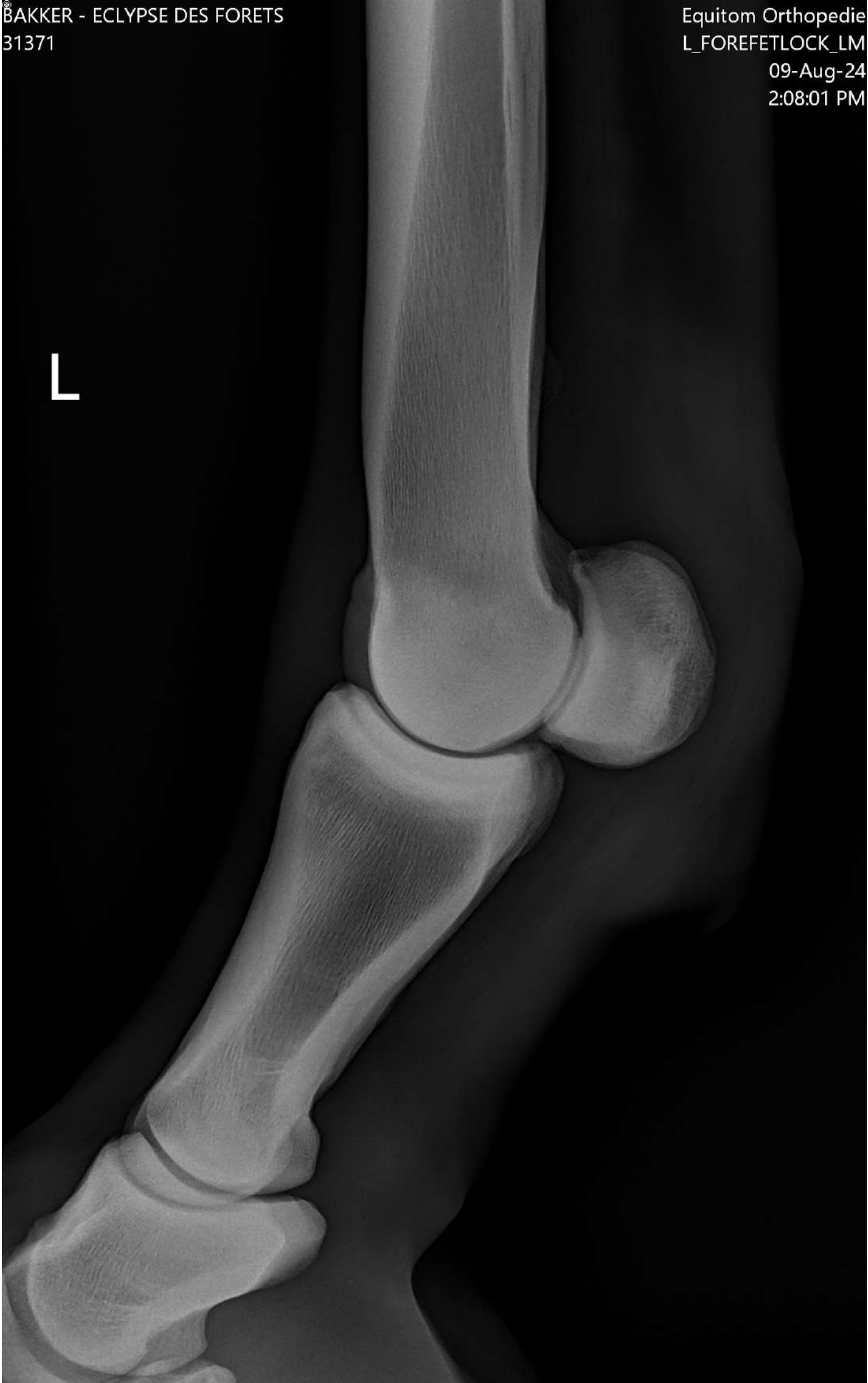

L

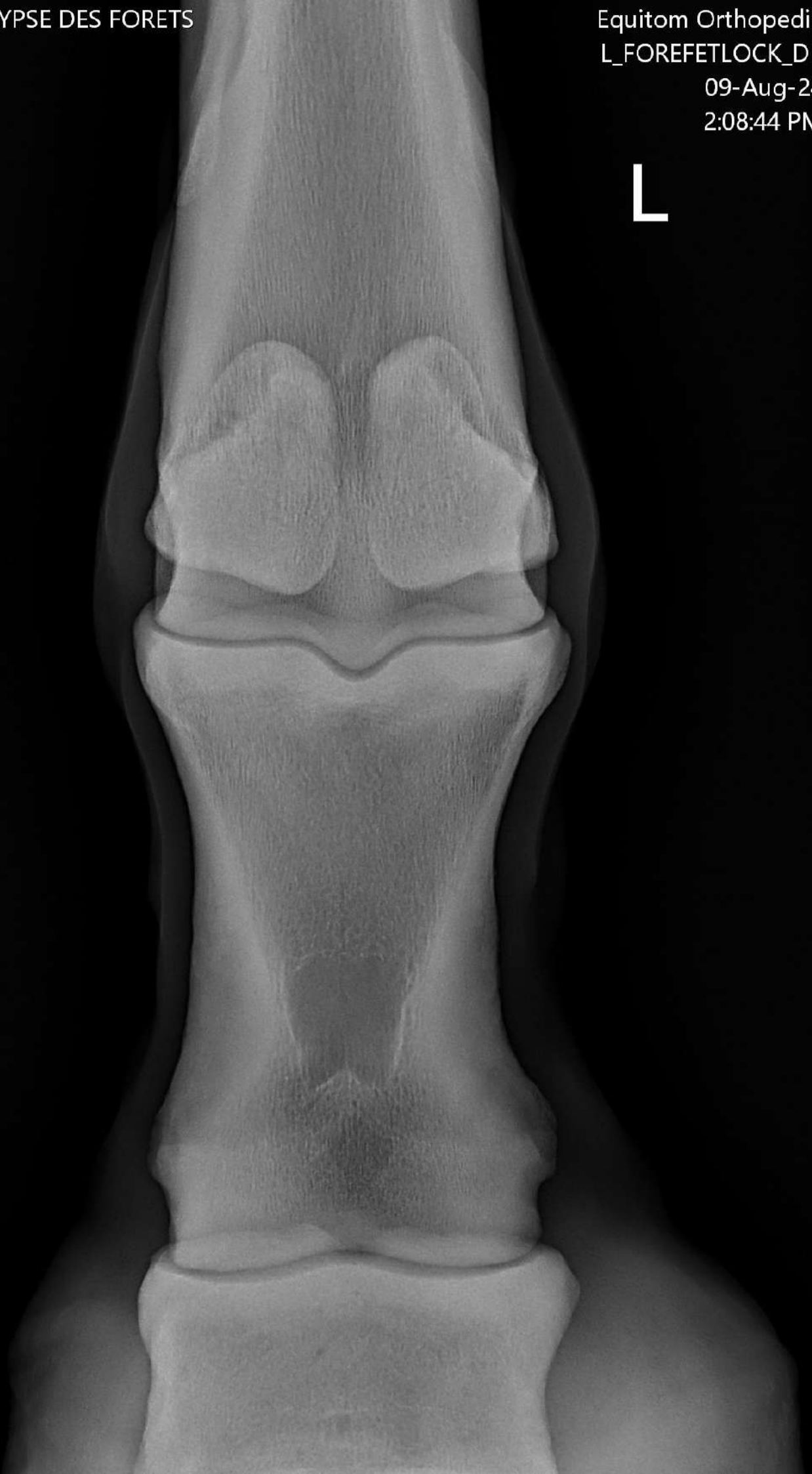

L

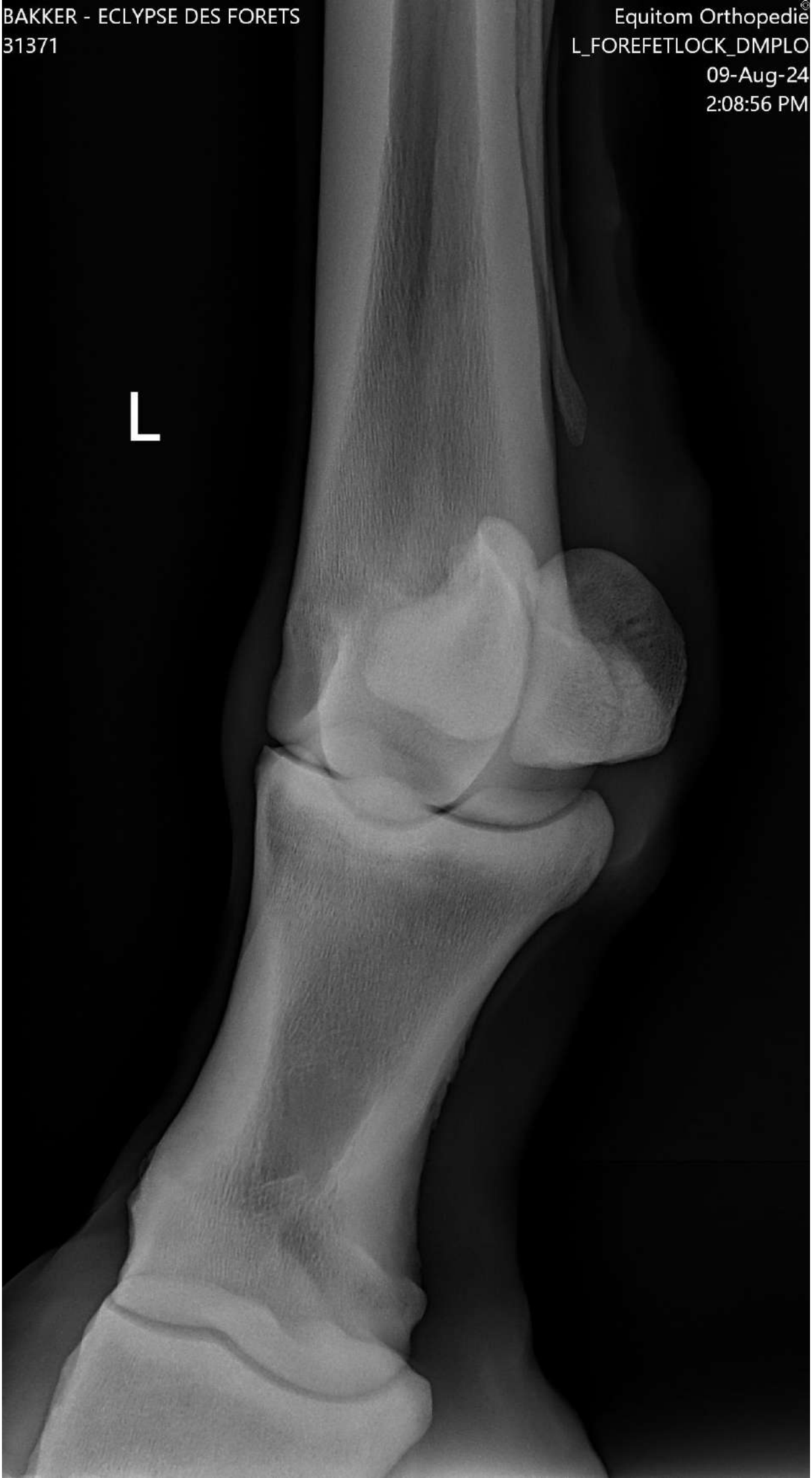

L

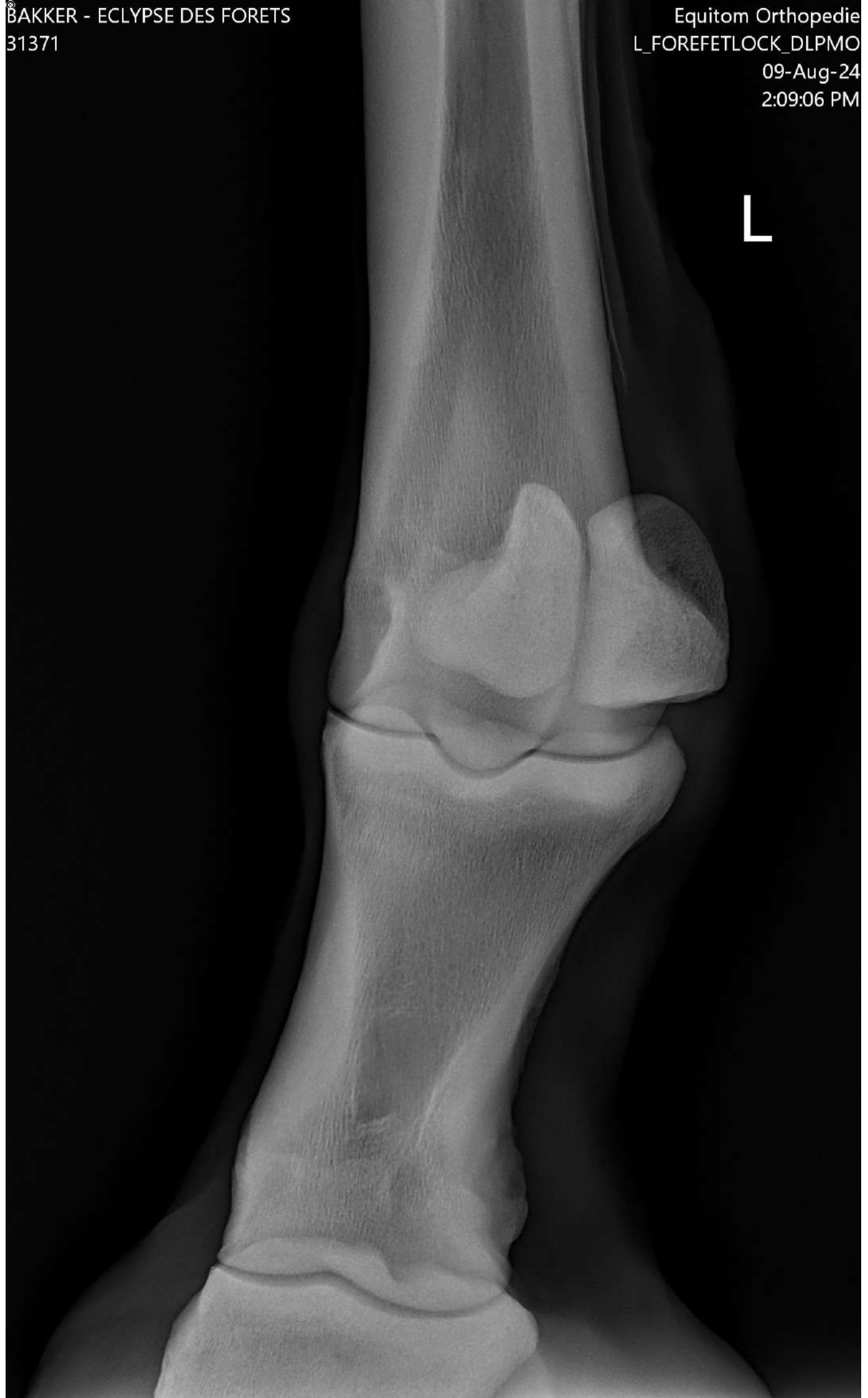



R

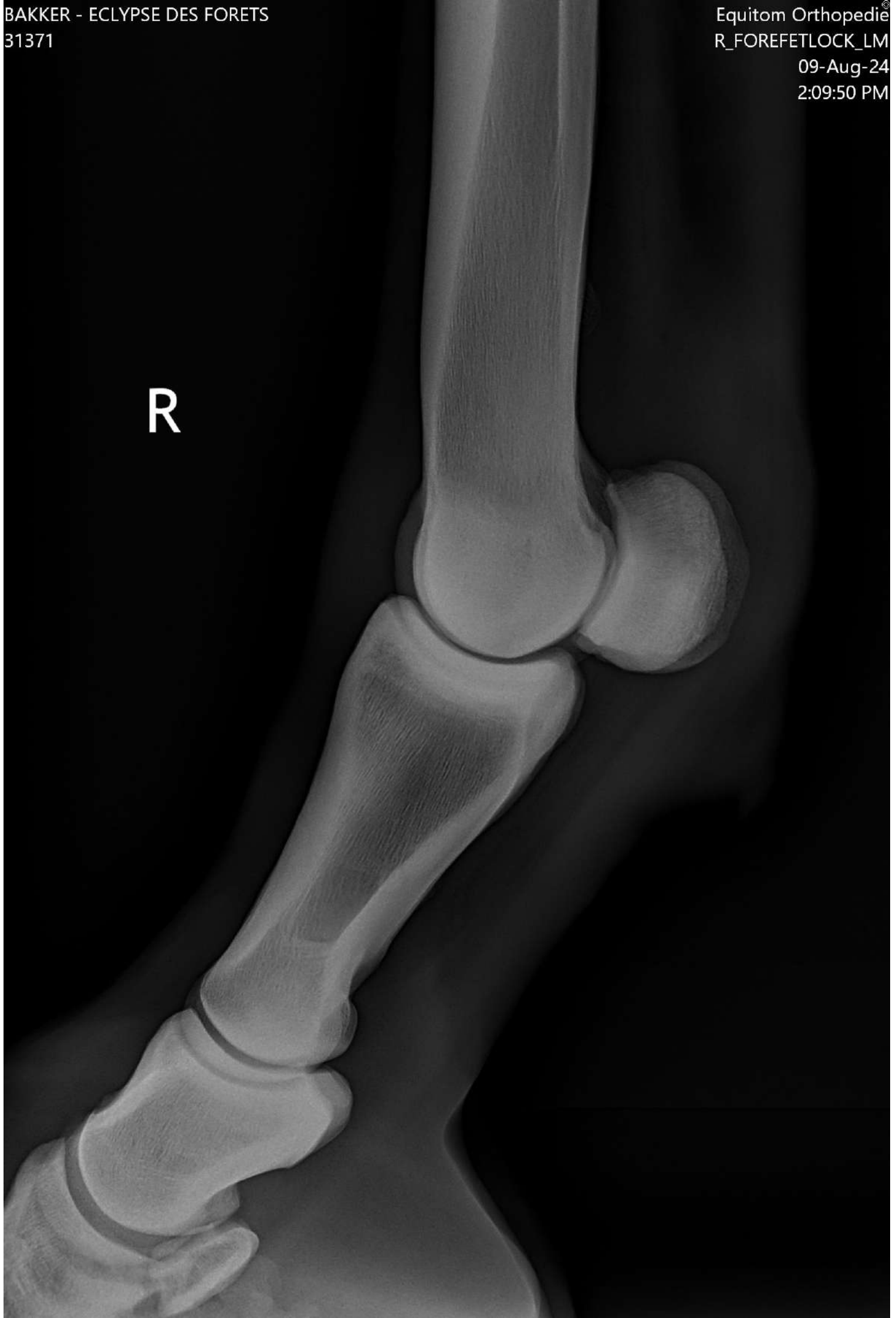

R

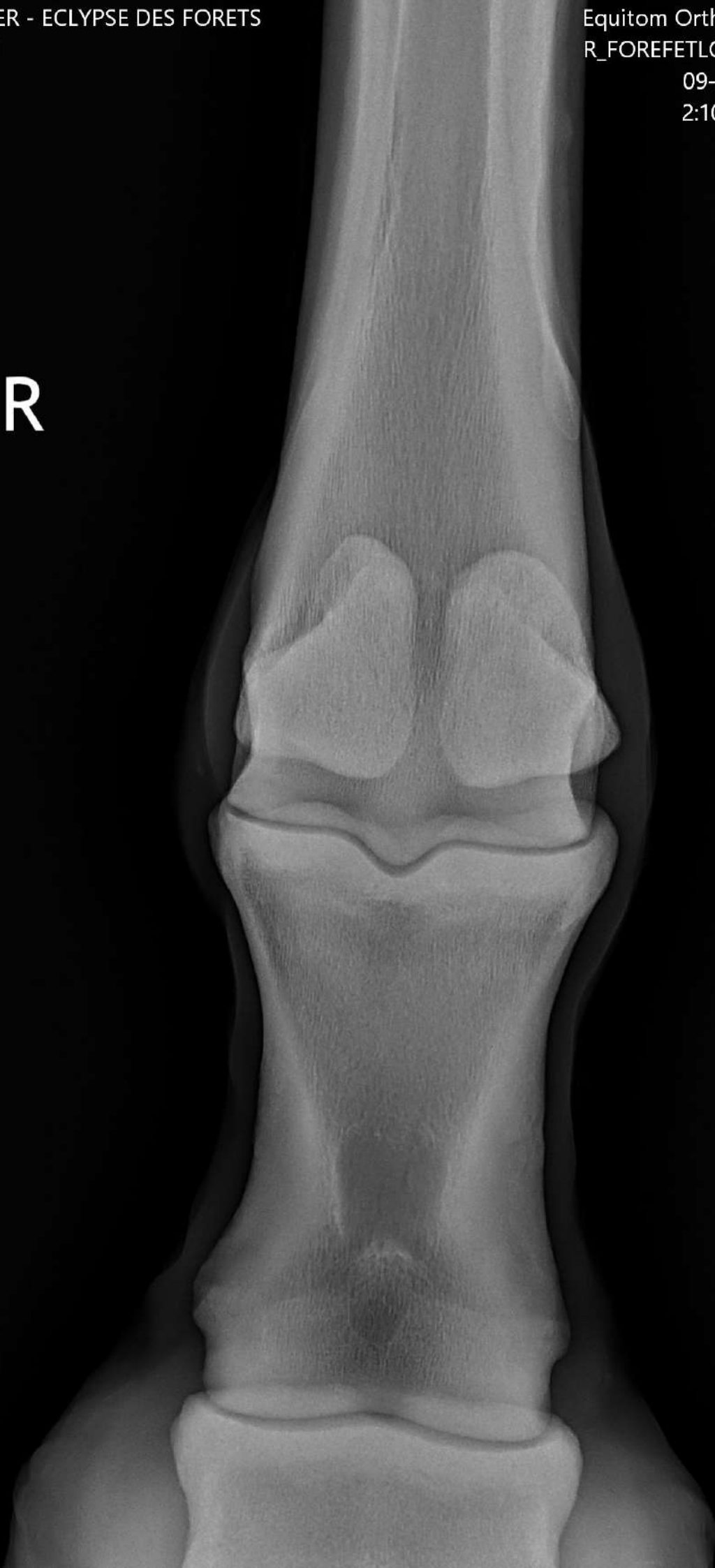

R

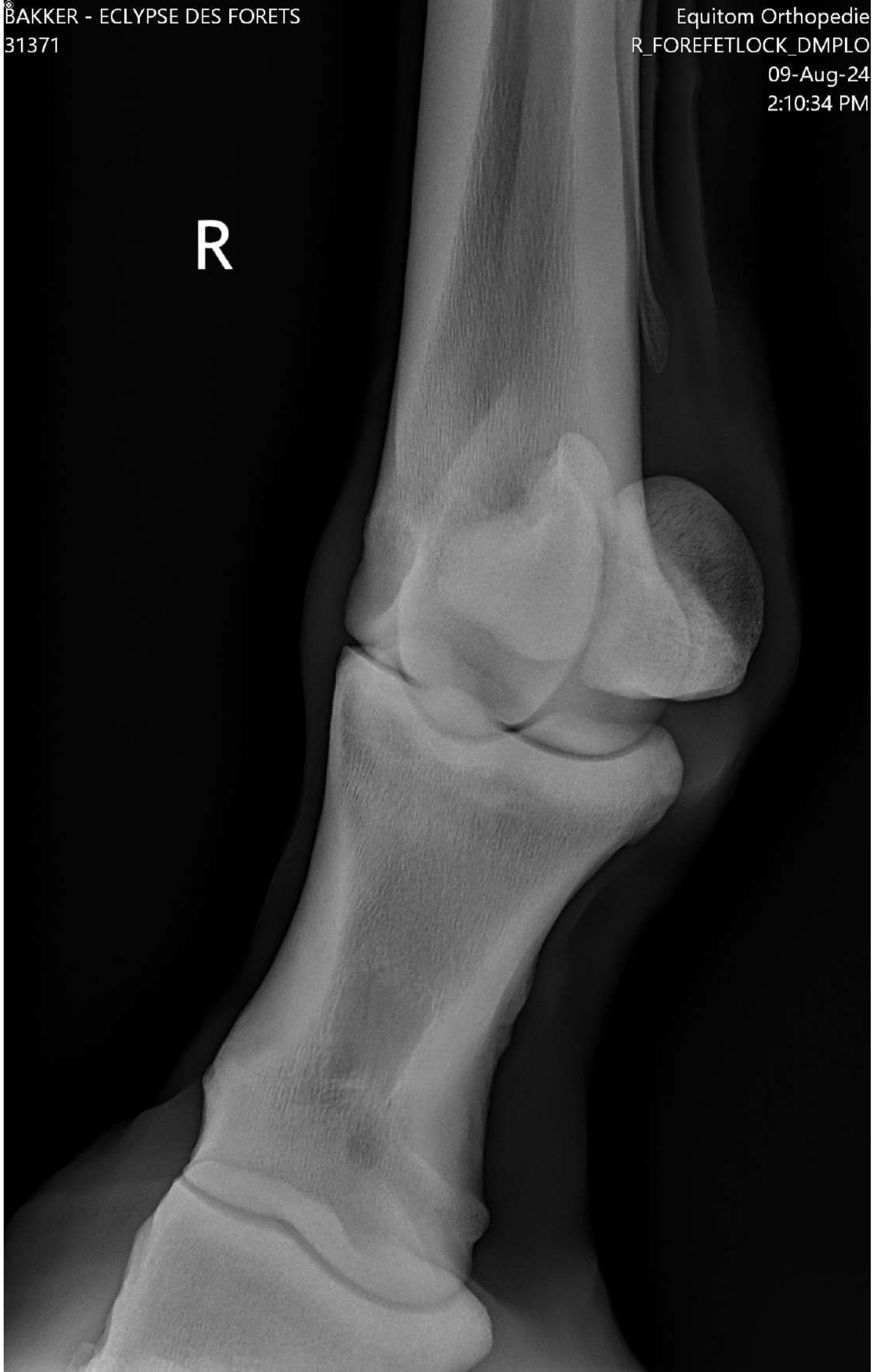

BAKKER - ECLYPSE DES FORETS  
31371

Equitom Orthopédie  
R\_FOREFETLOCK\_DLPMO  
09-Aug-24  
2:10:47 PM

R

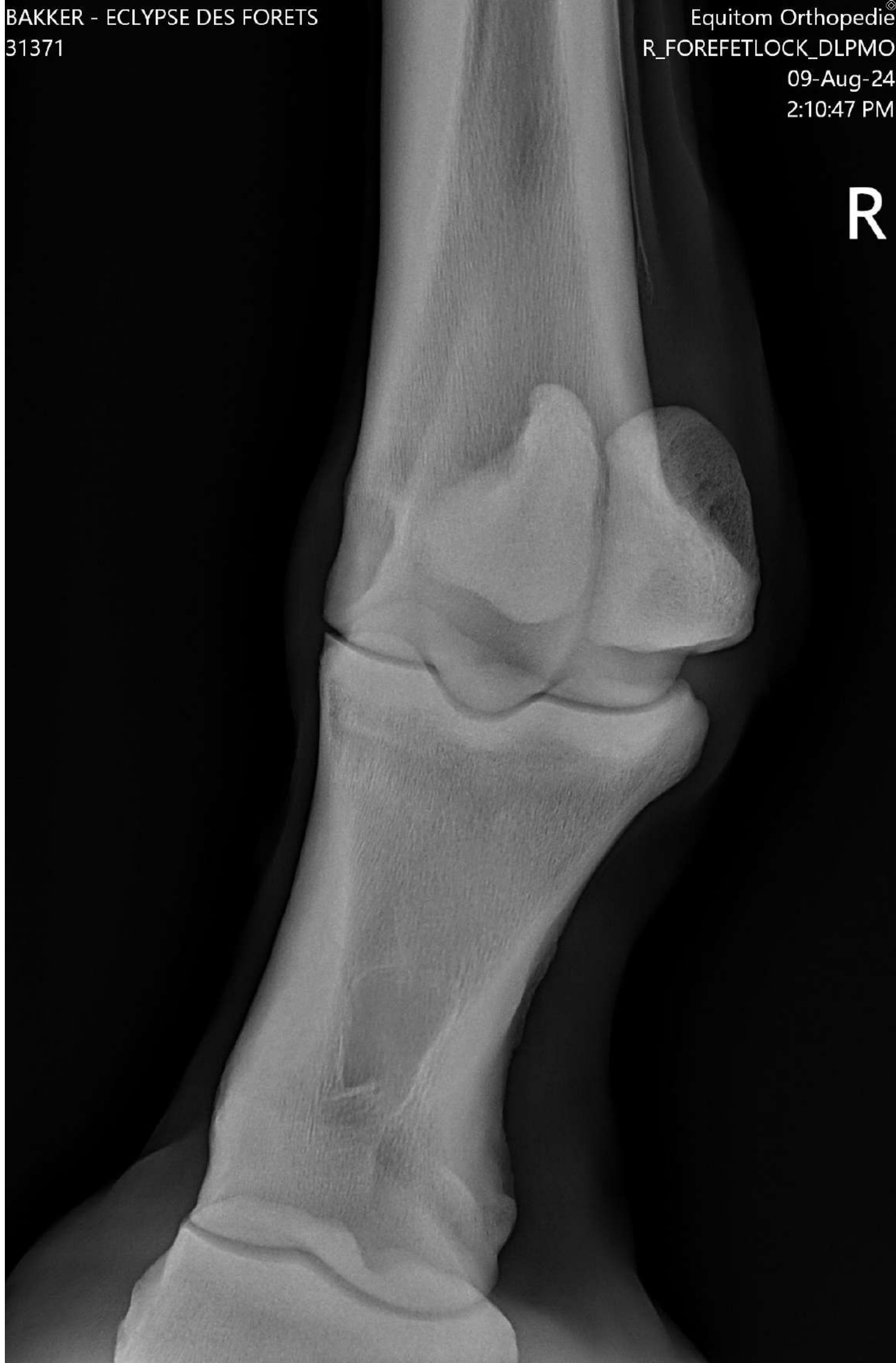

L

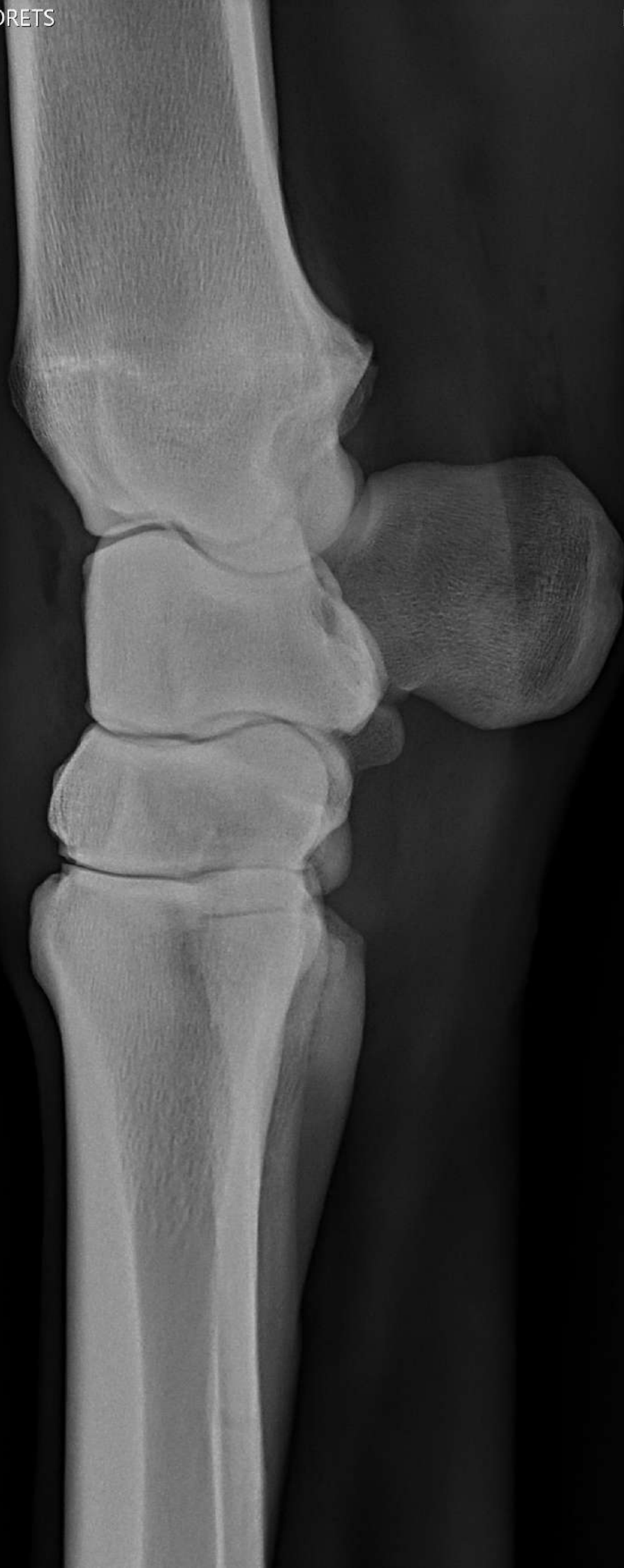

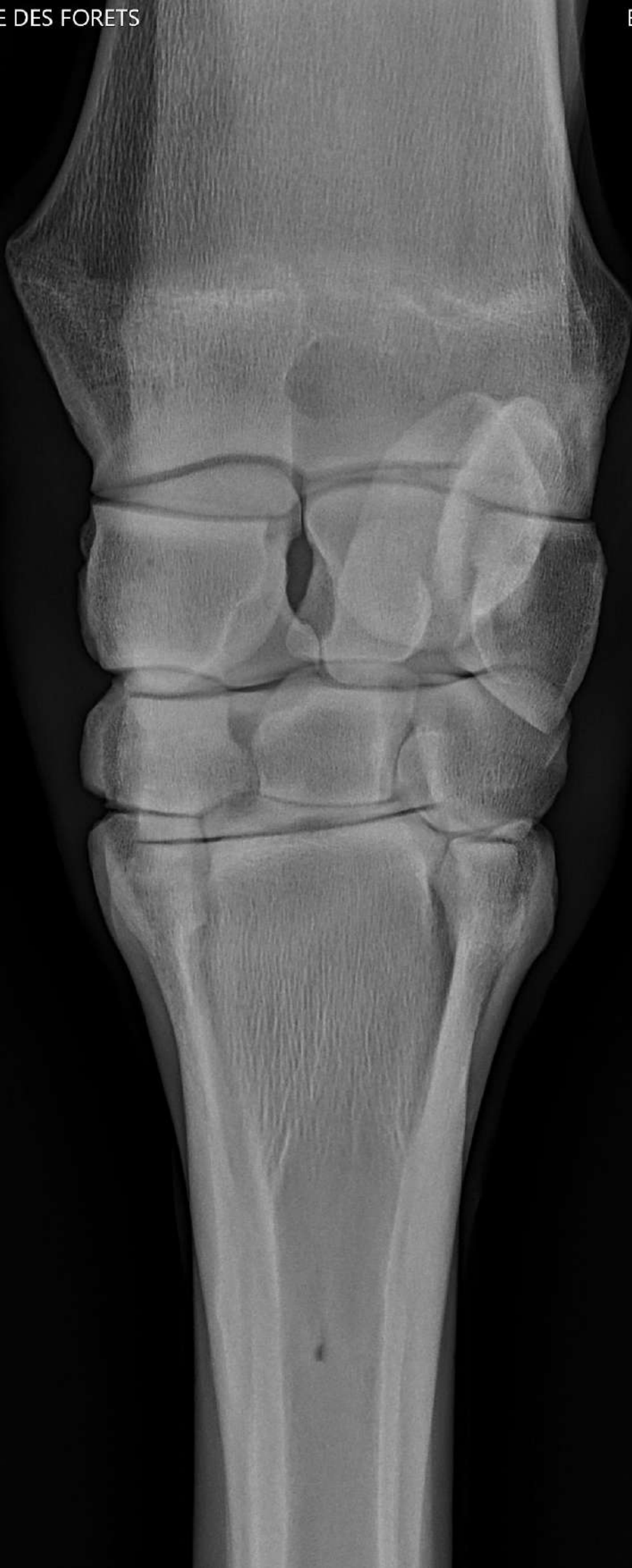

R

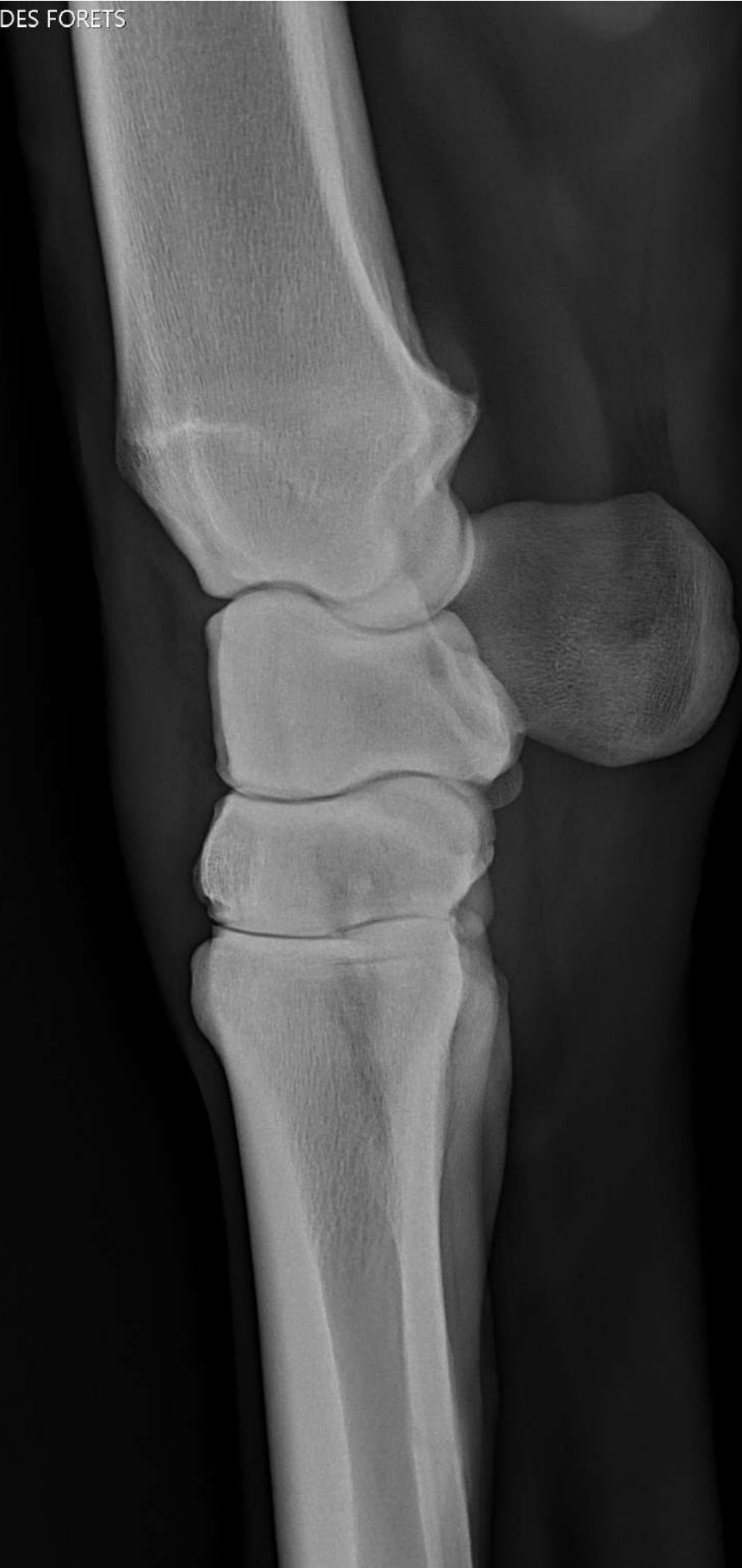

R

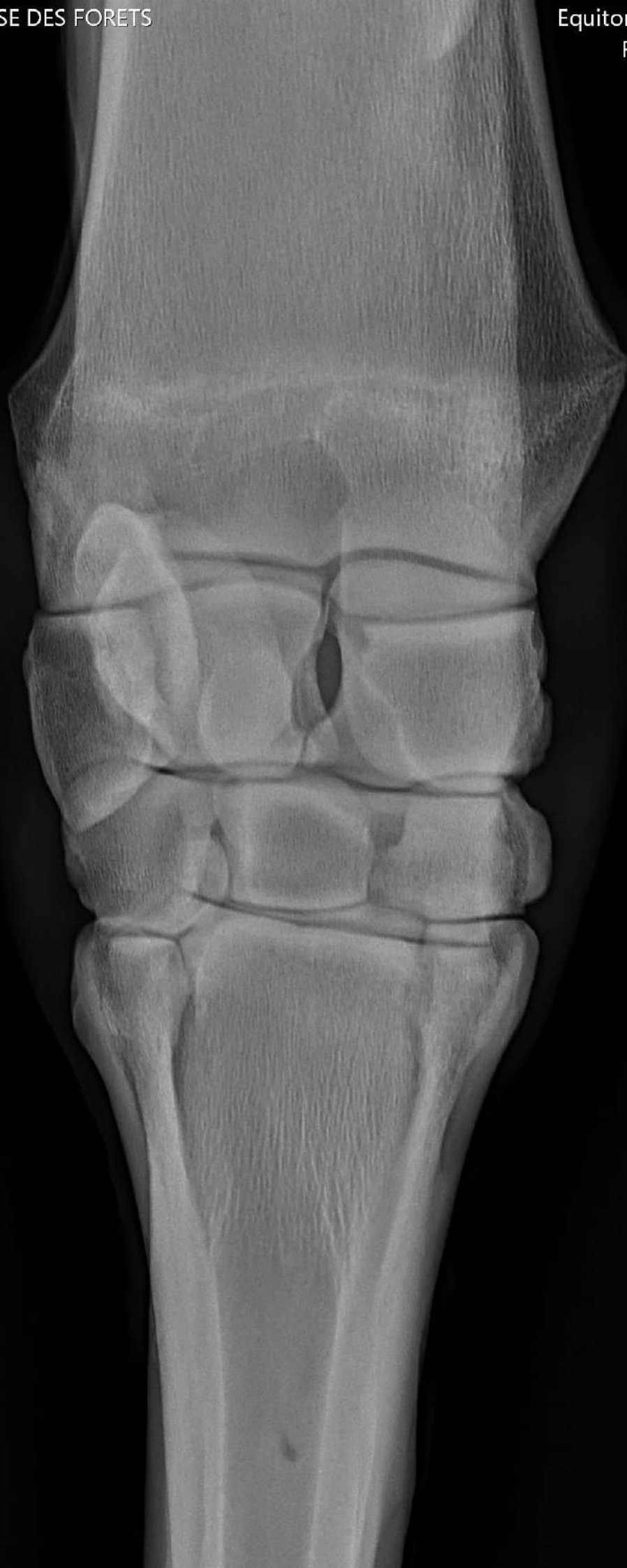



L

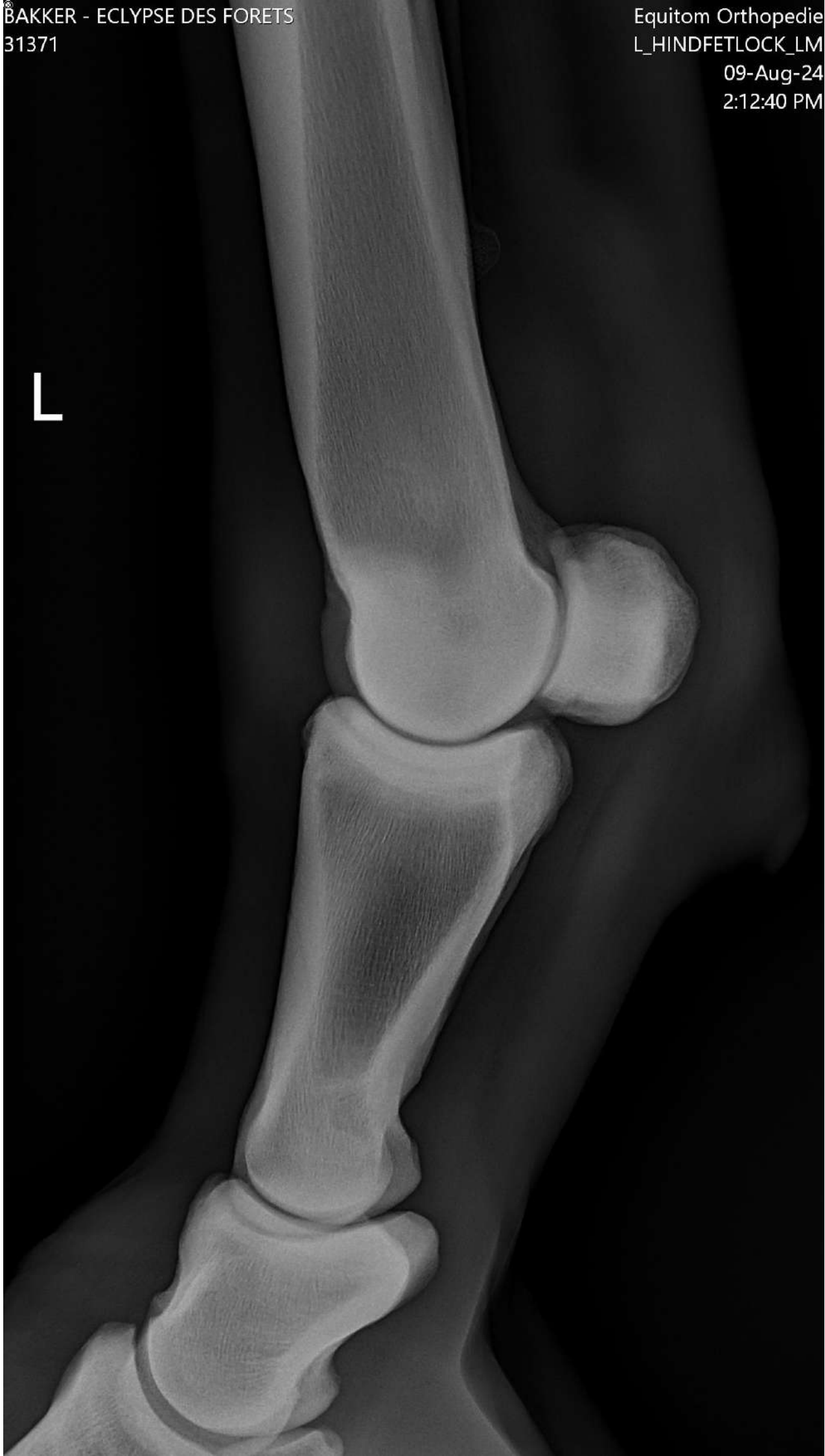

L

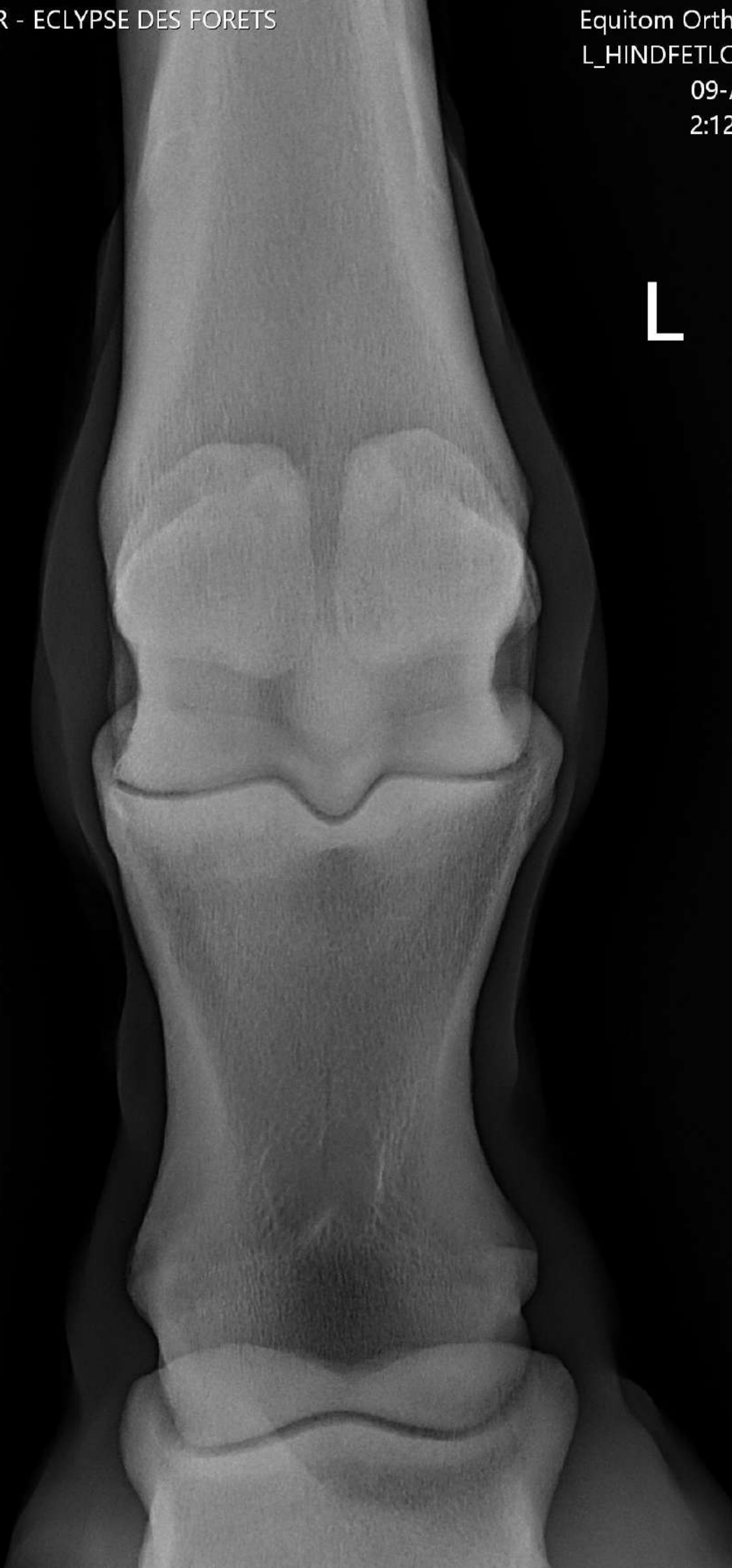

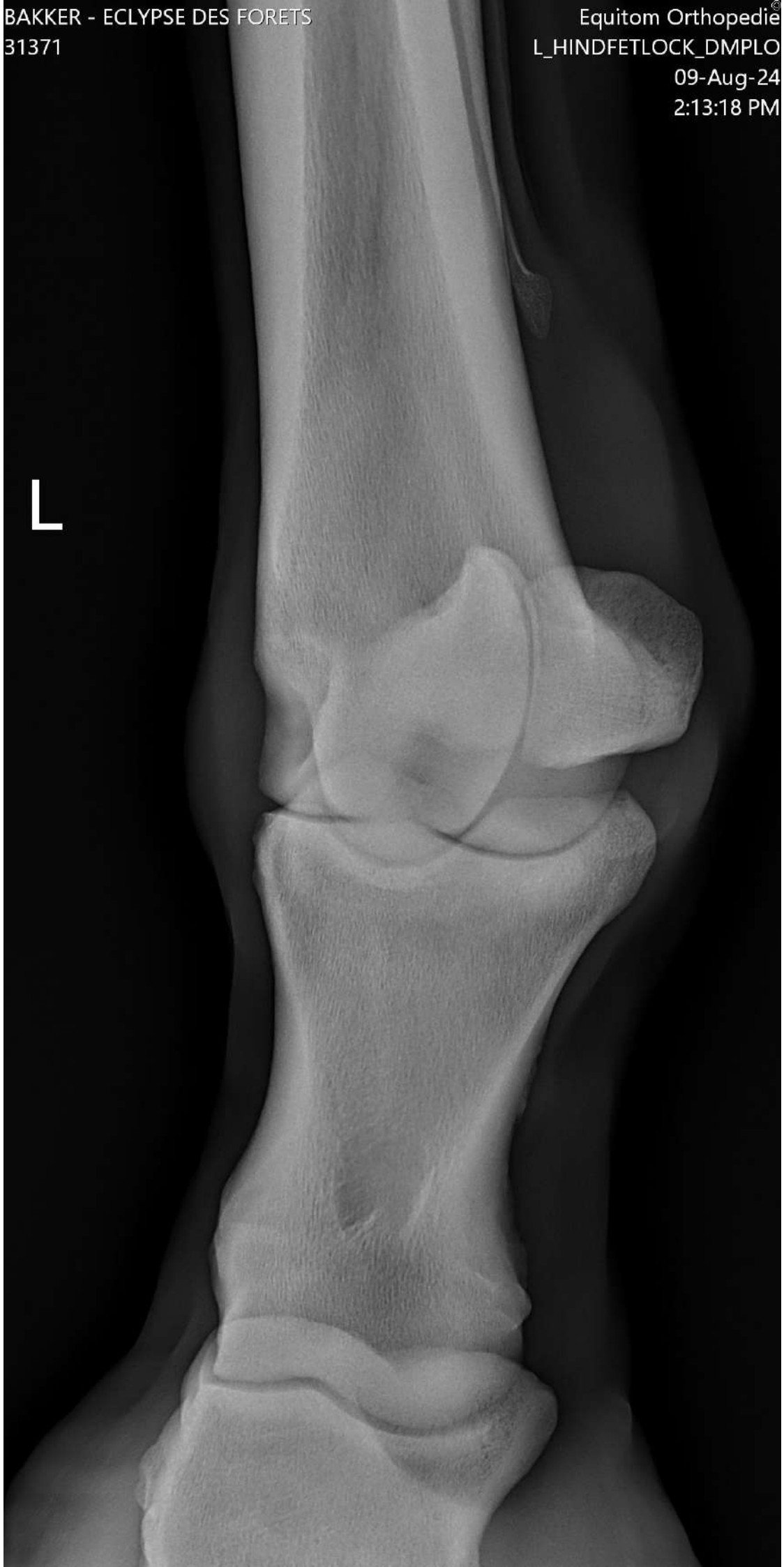

L

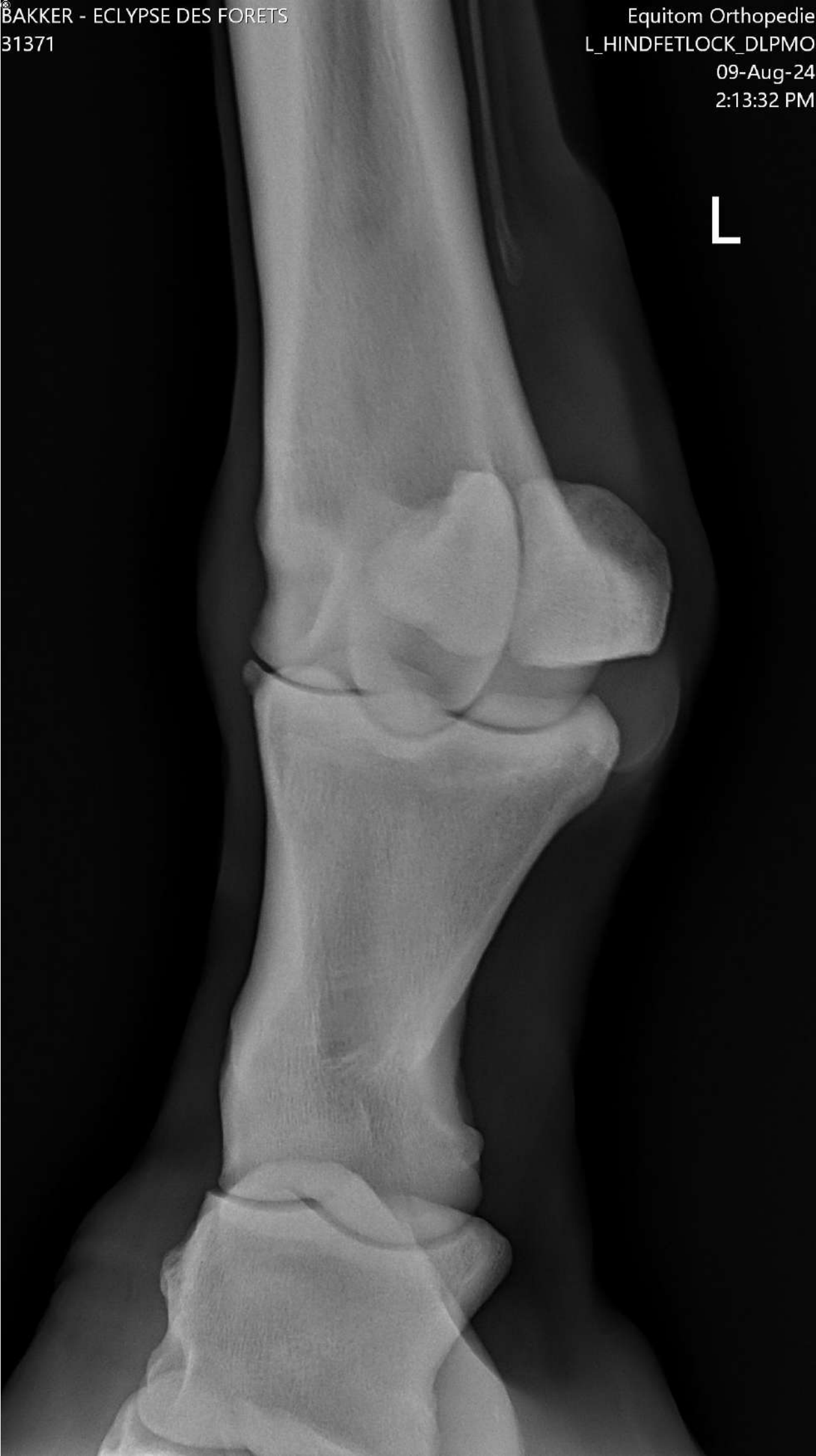

R

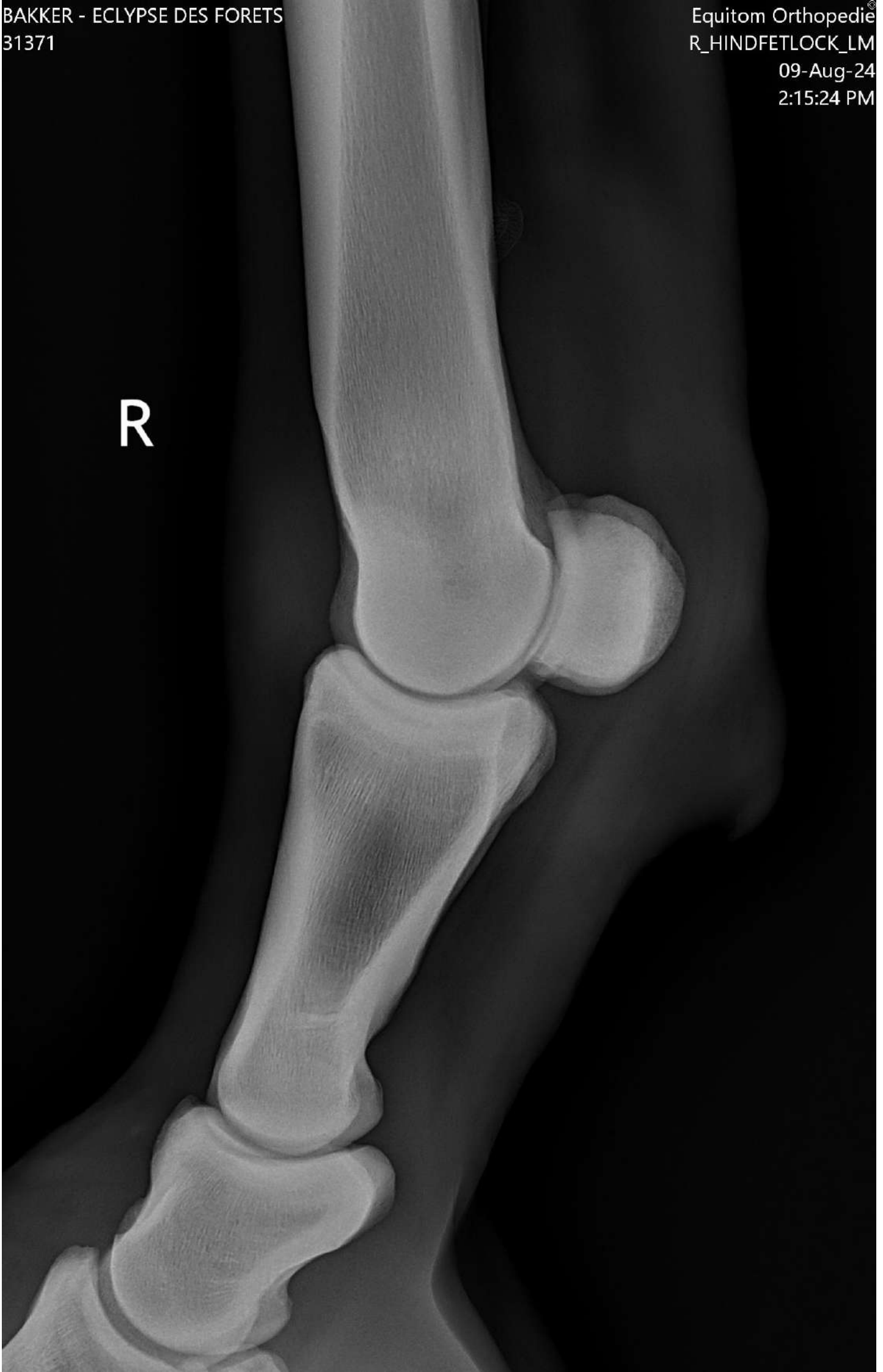

R

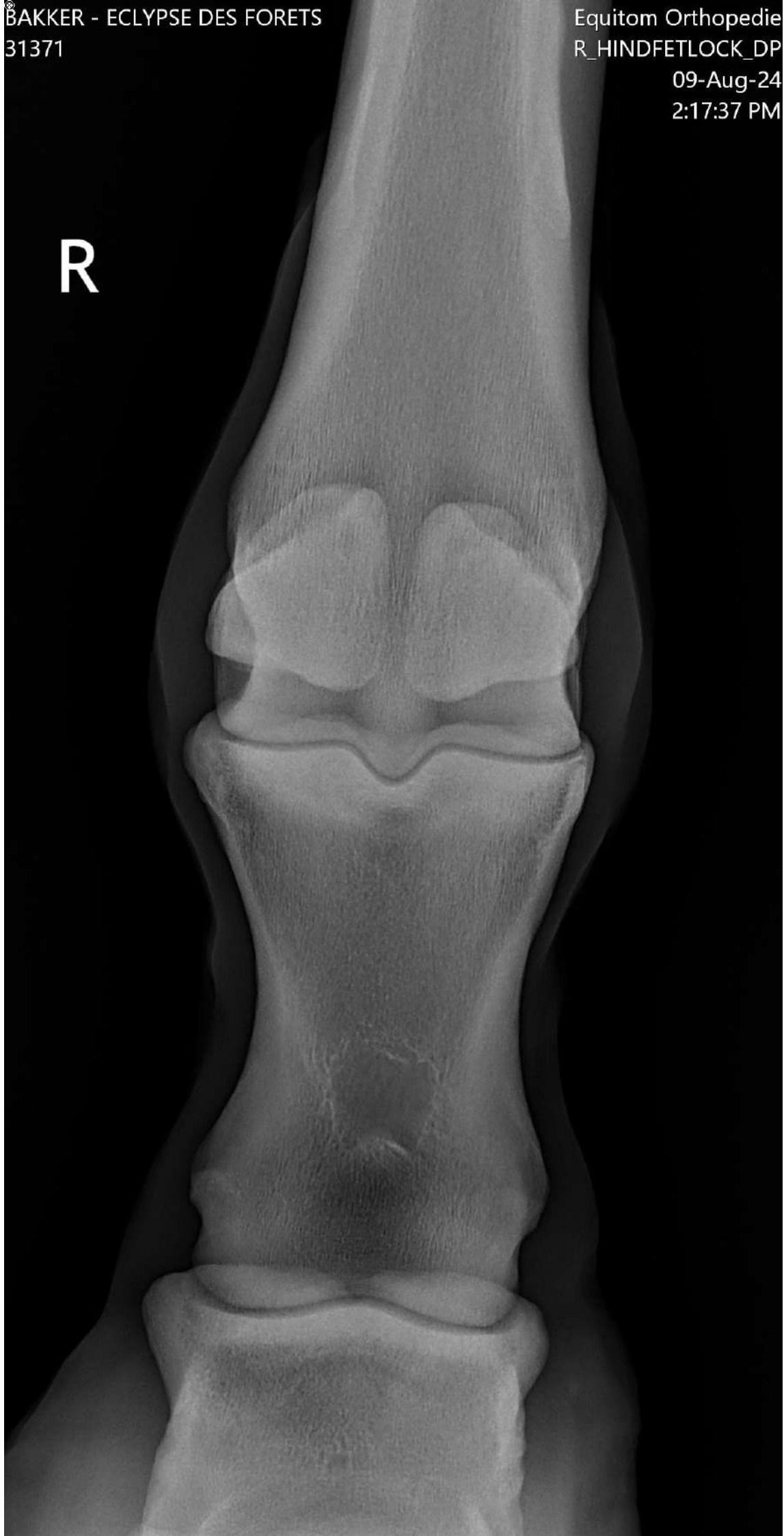

R

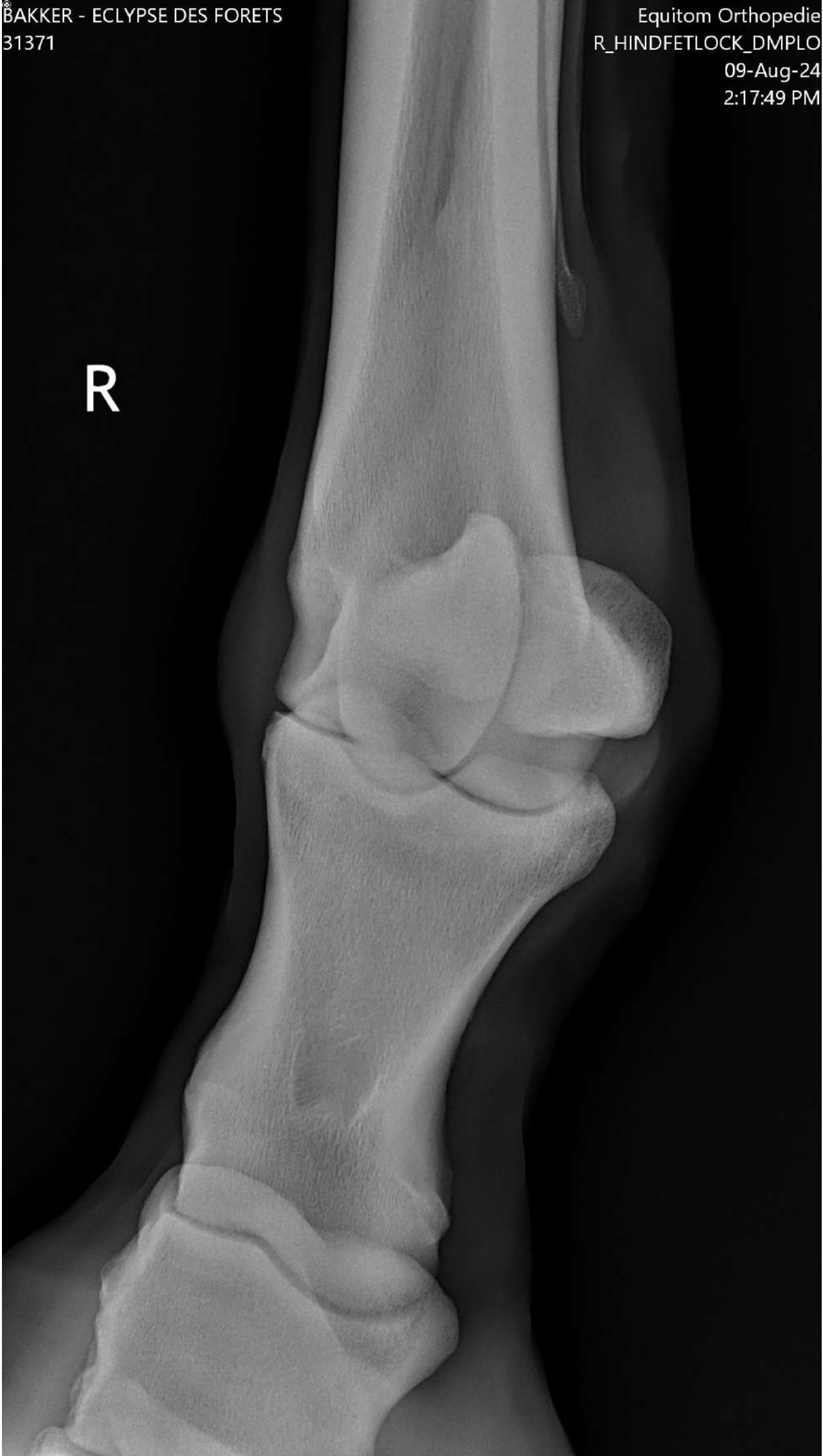

BAKKER - ECLYPSE DES FORETS  
31371

Equitom Orthopedie®  
R\_HINDFETLOCK\_DLPMO  
09-Aug-24  
2:18:01 PM

R

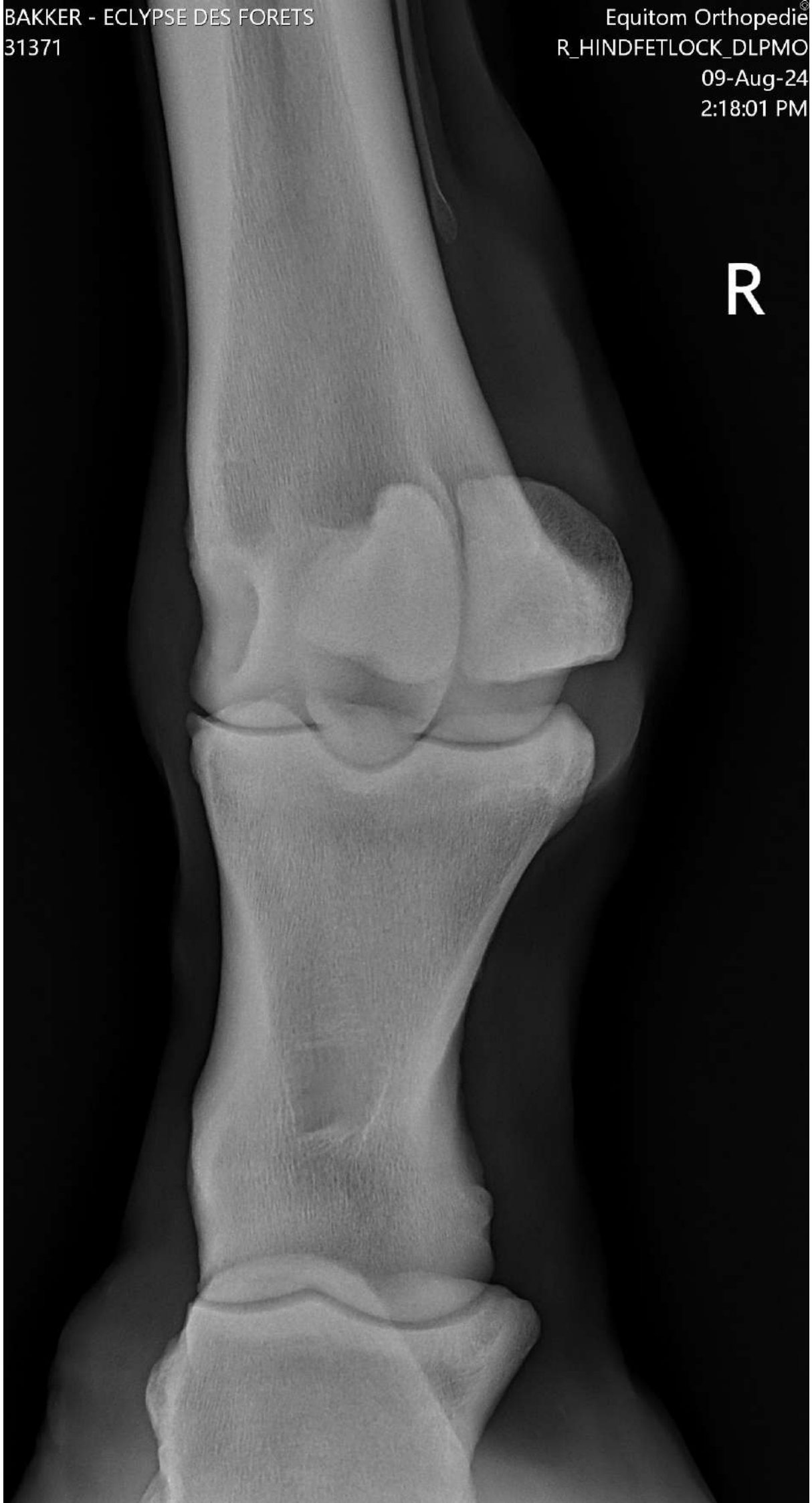



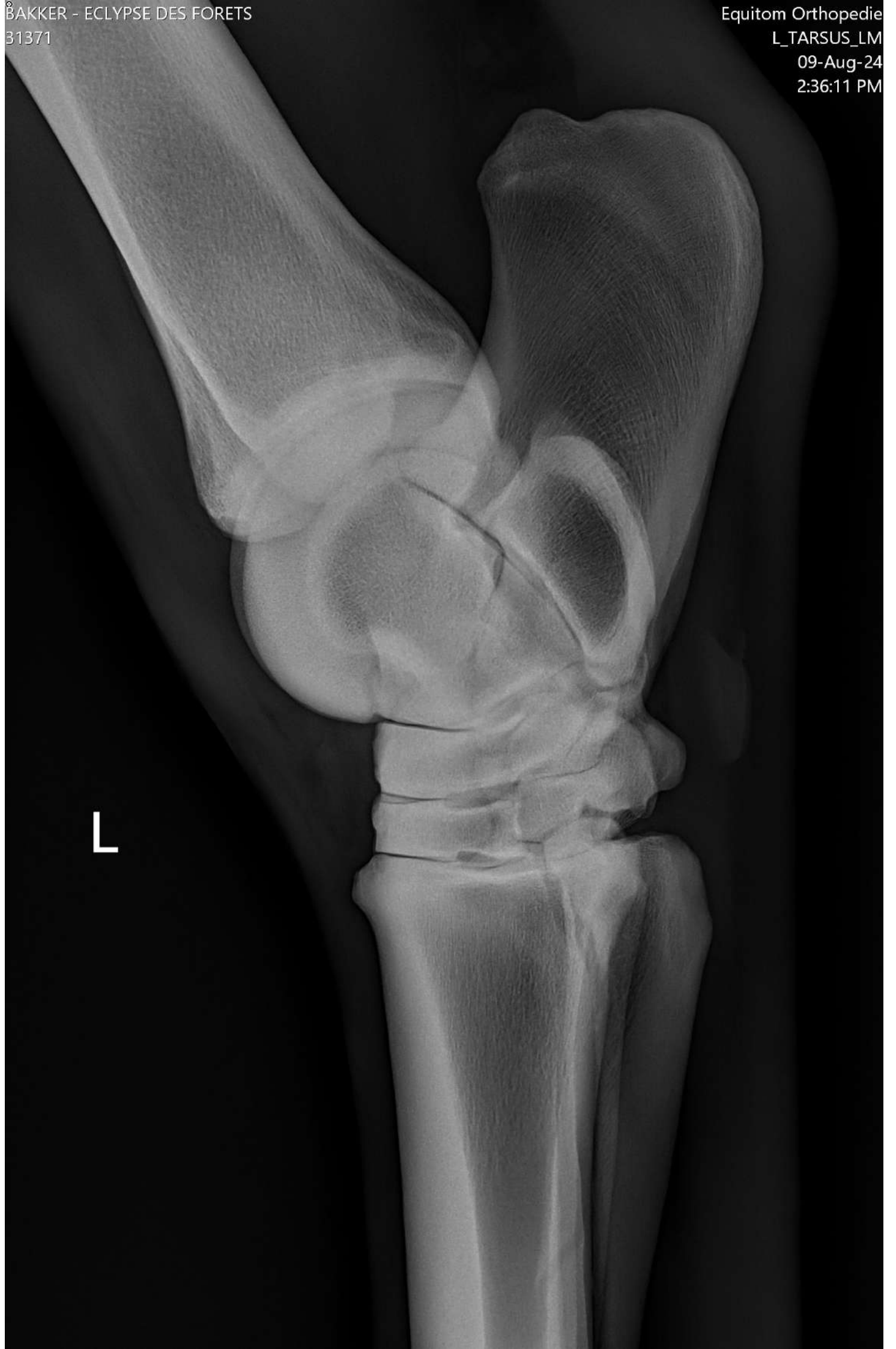

L

L

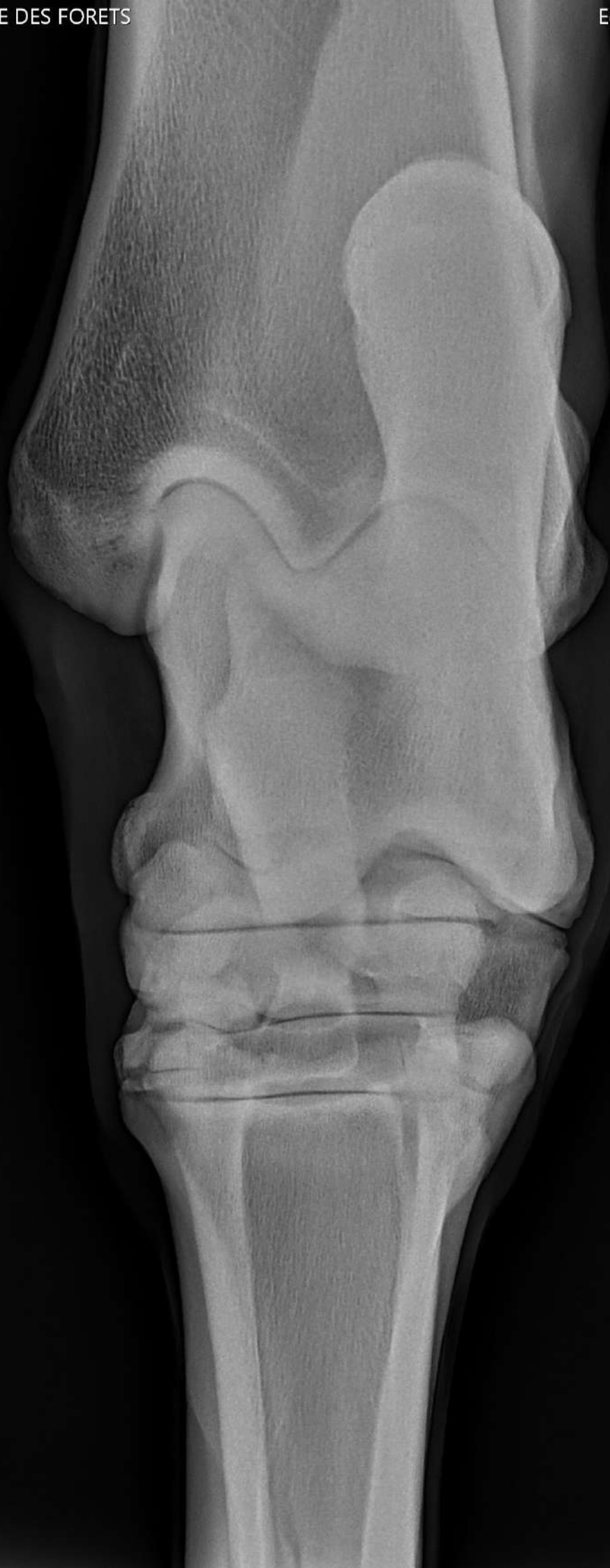

L

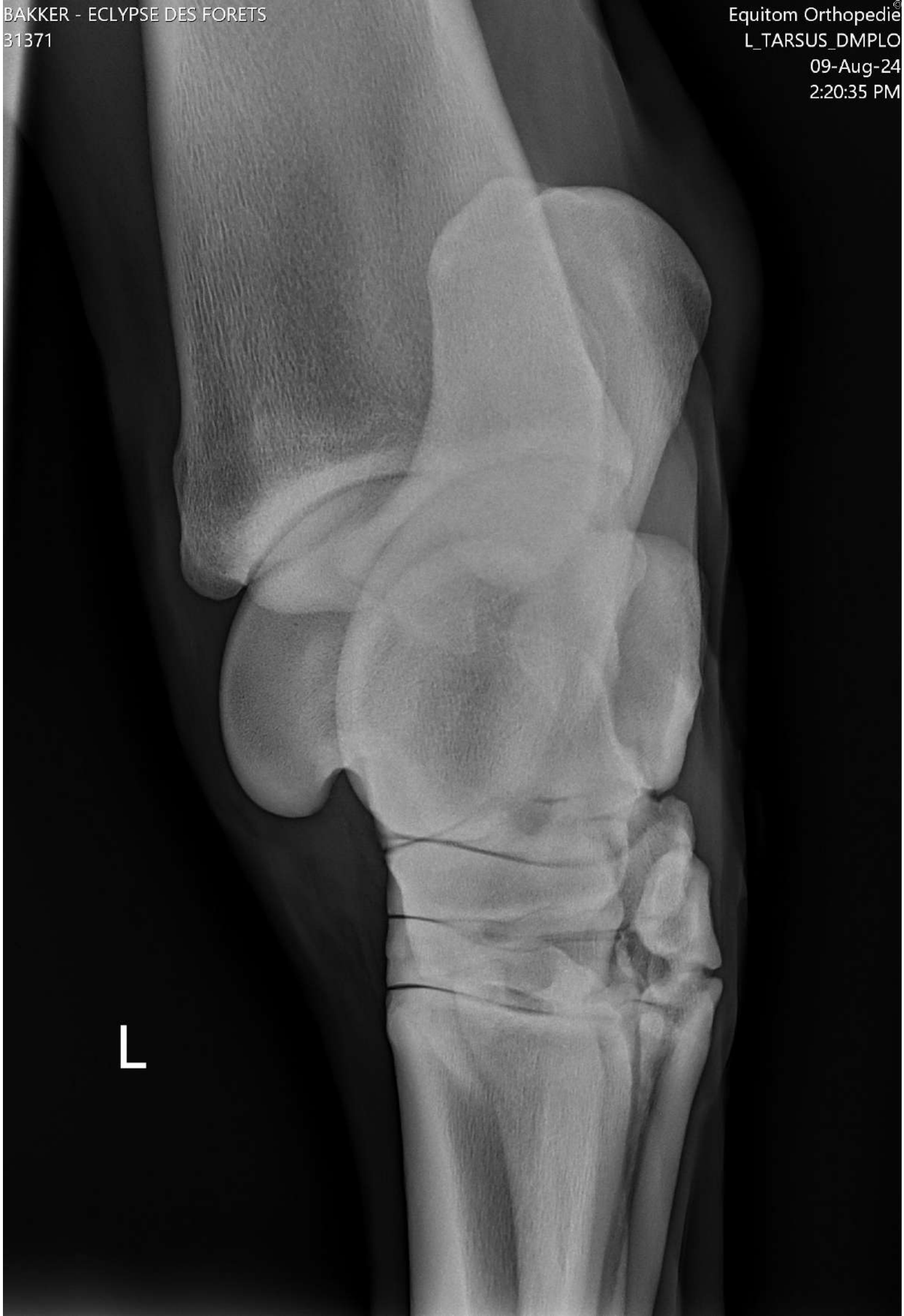

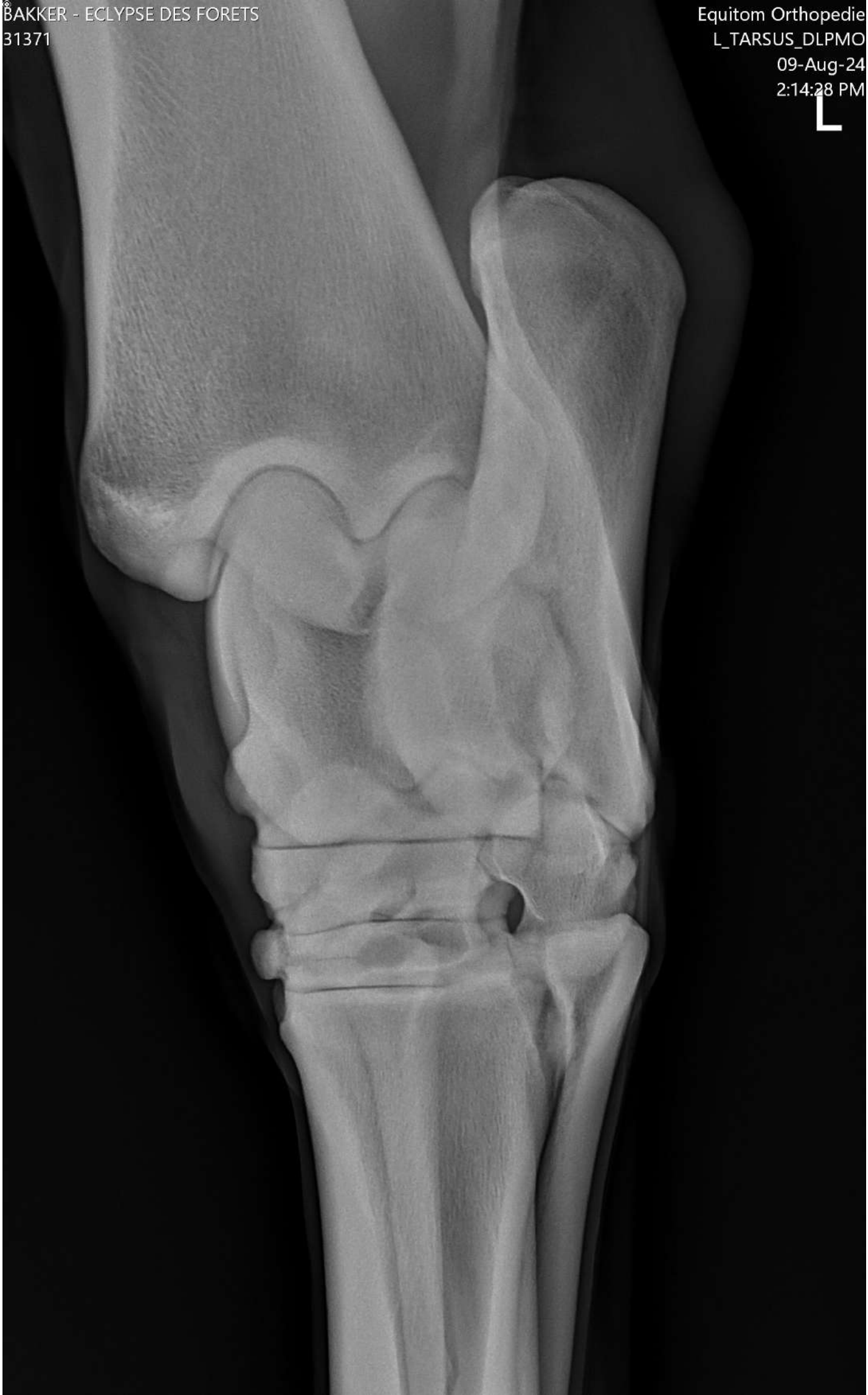

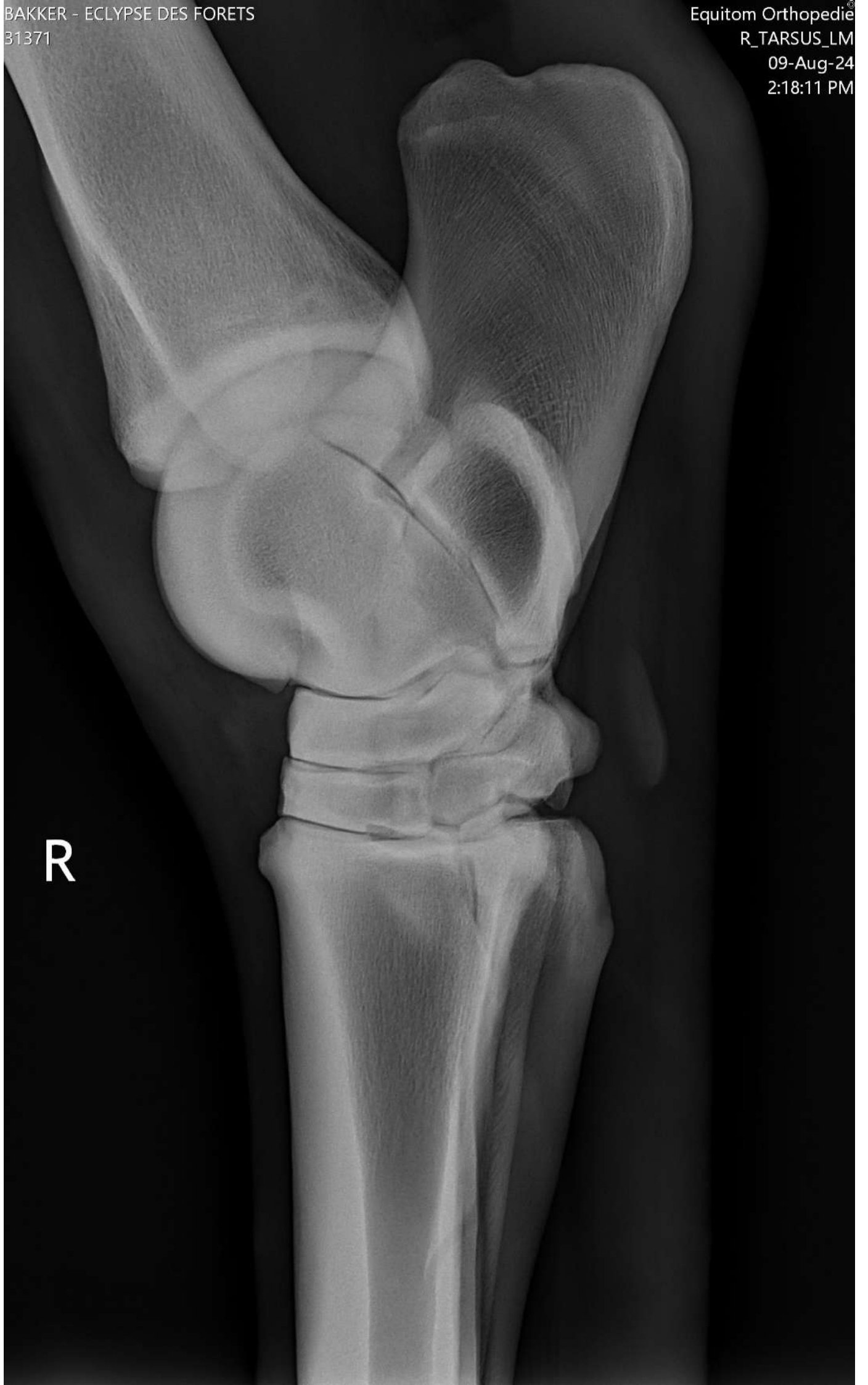

R

R

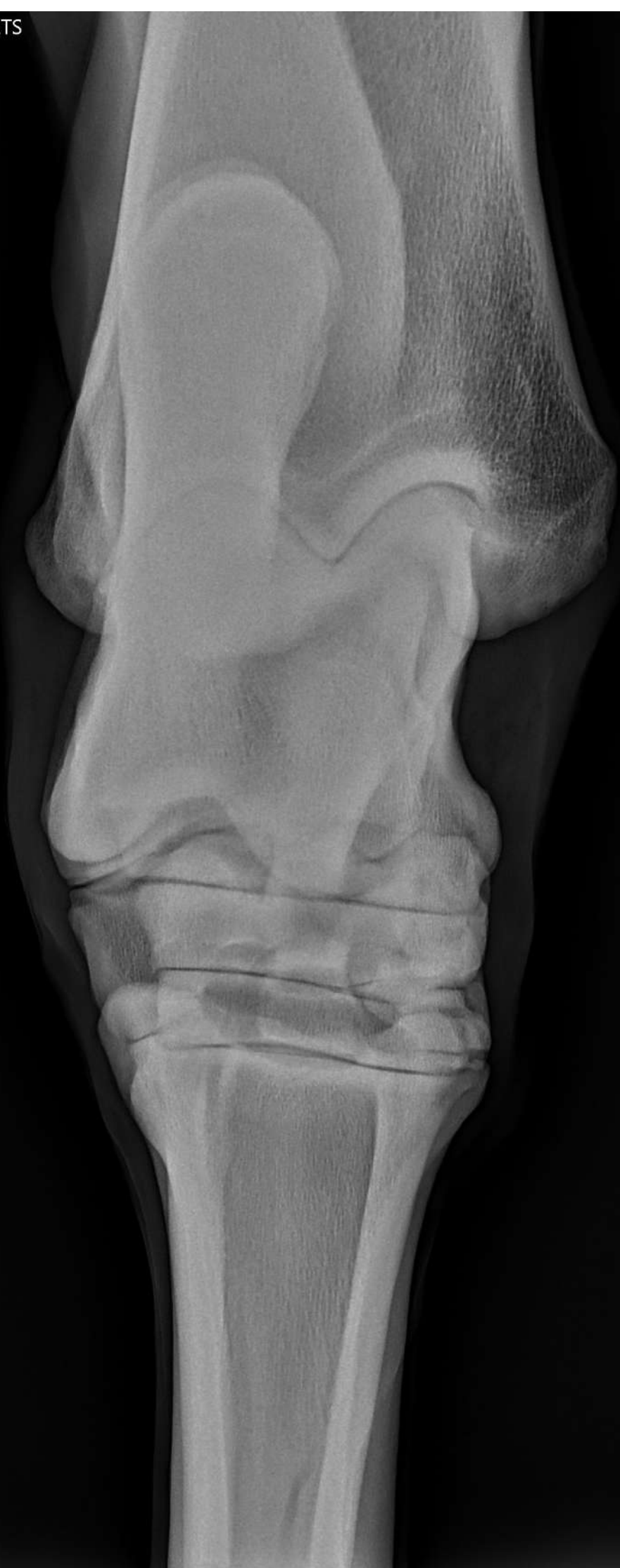

R

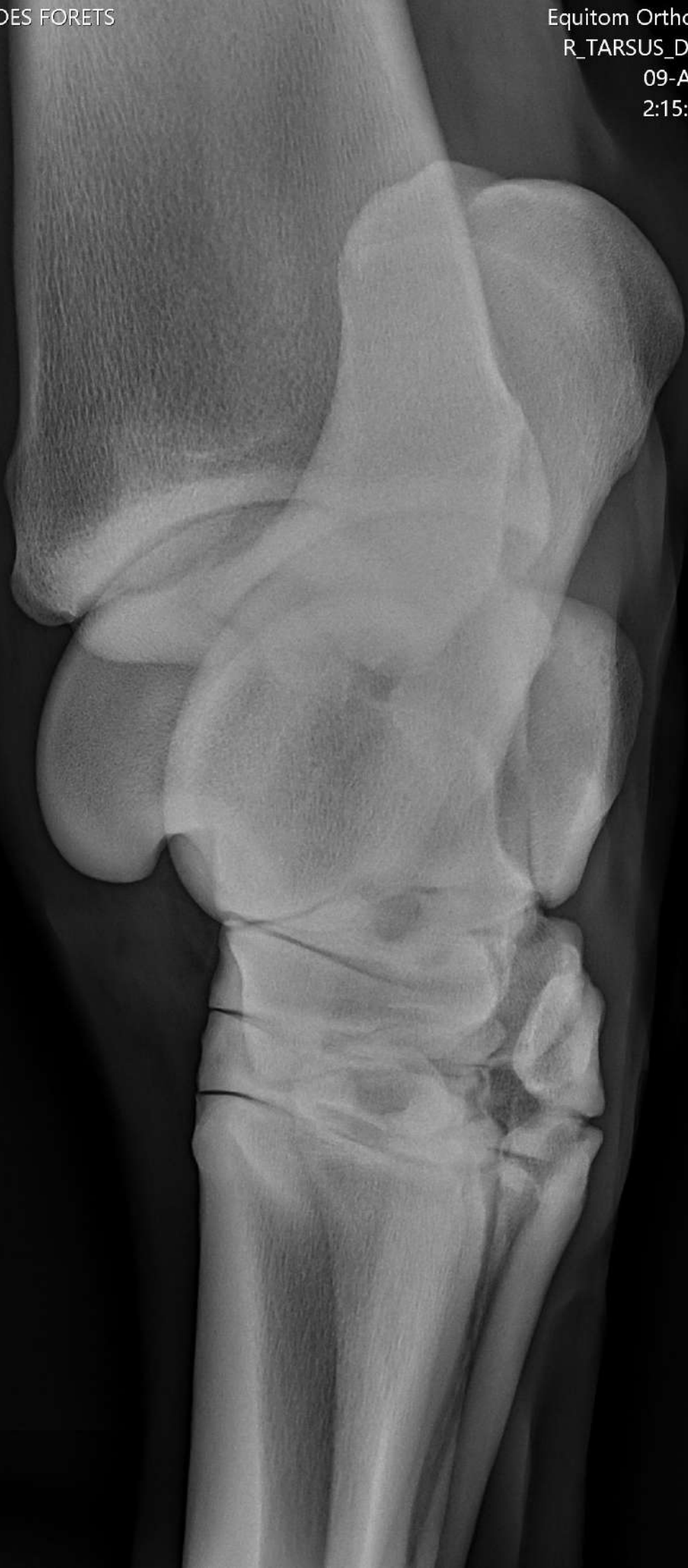

R

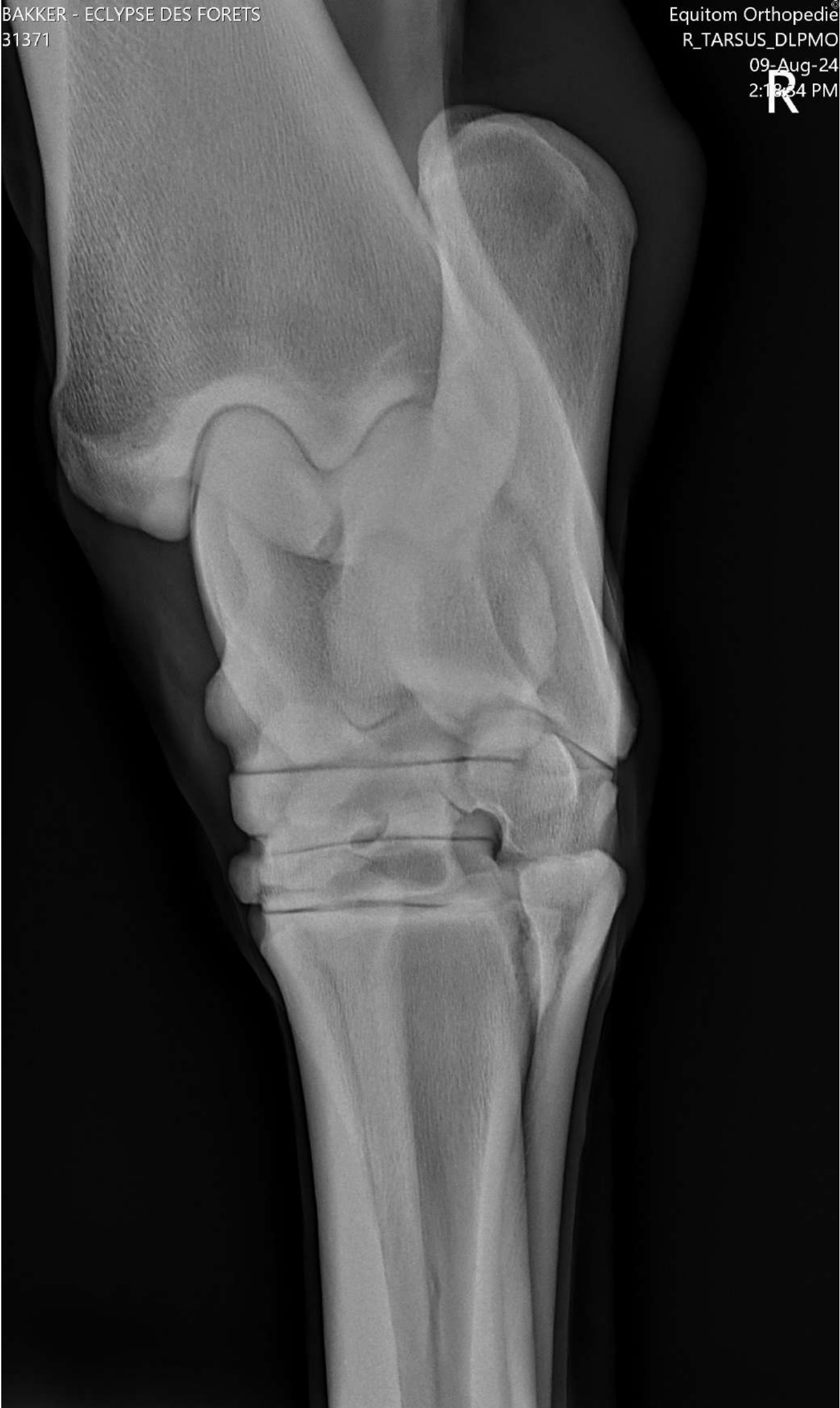



BAKKER - ECLYPSE DES FORETS  
31371

Equitom Orthopedie  
L\_STIFLE\_LM  
09-Aug-24  
2:21:10 PM

L

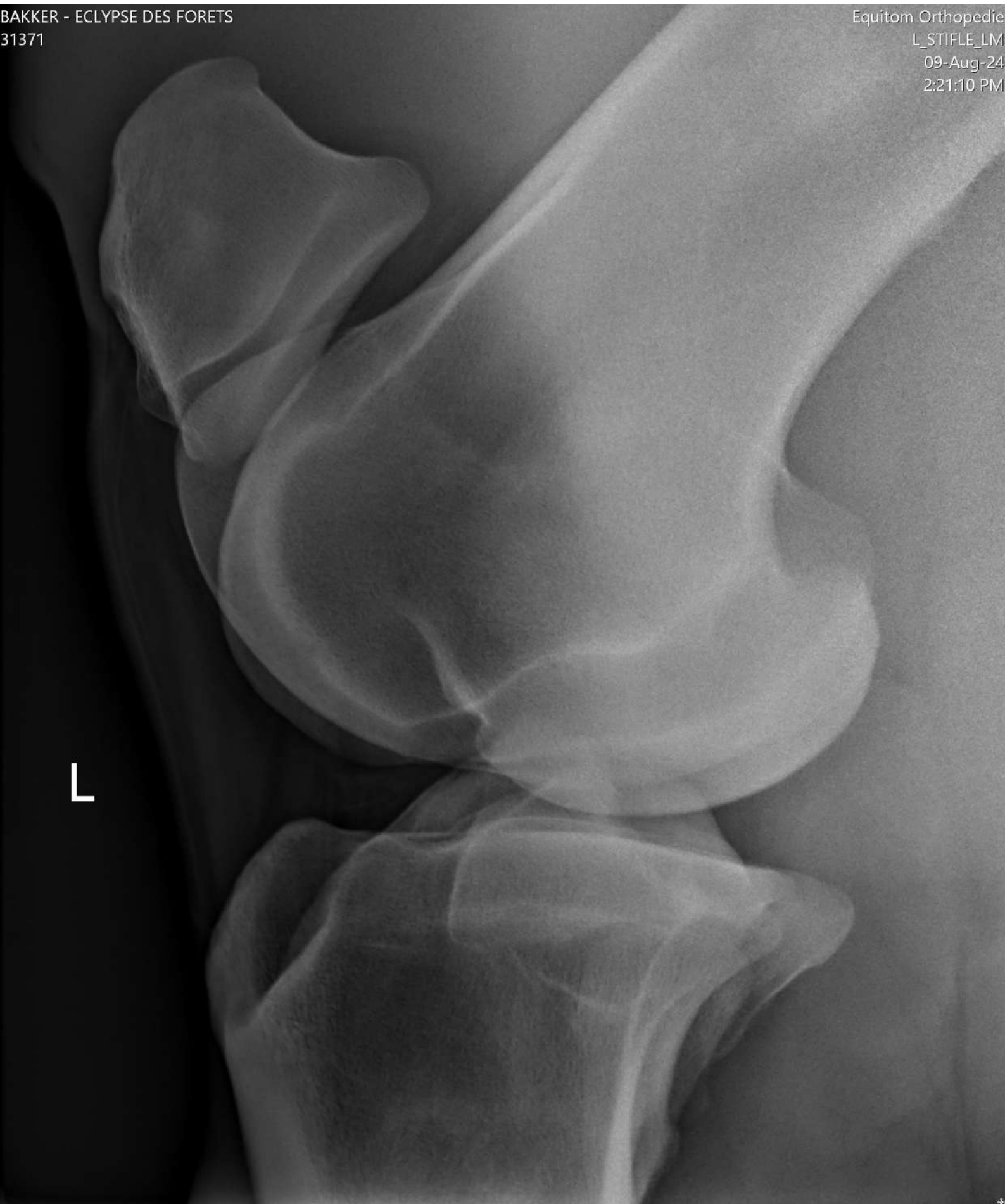

L

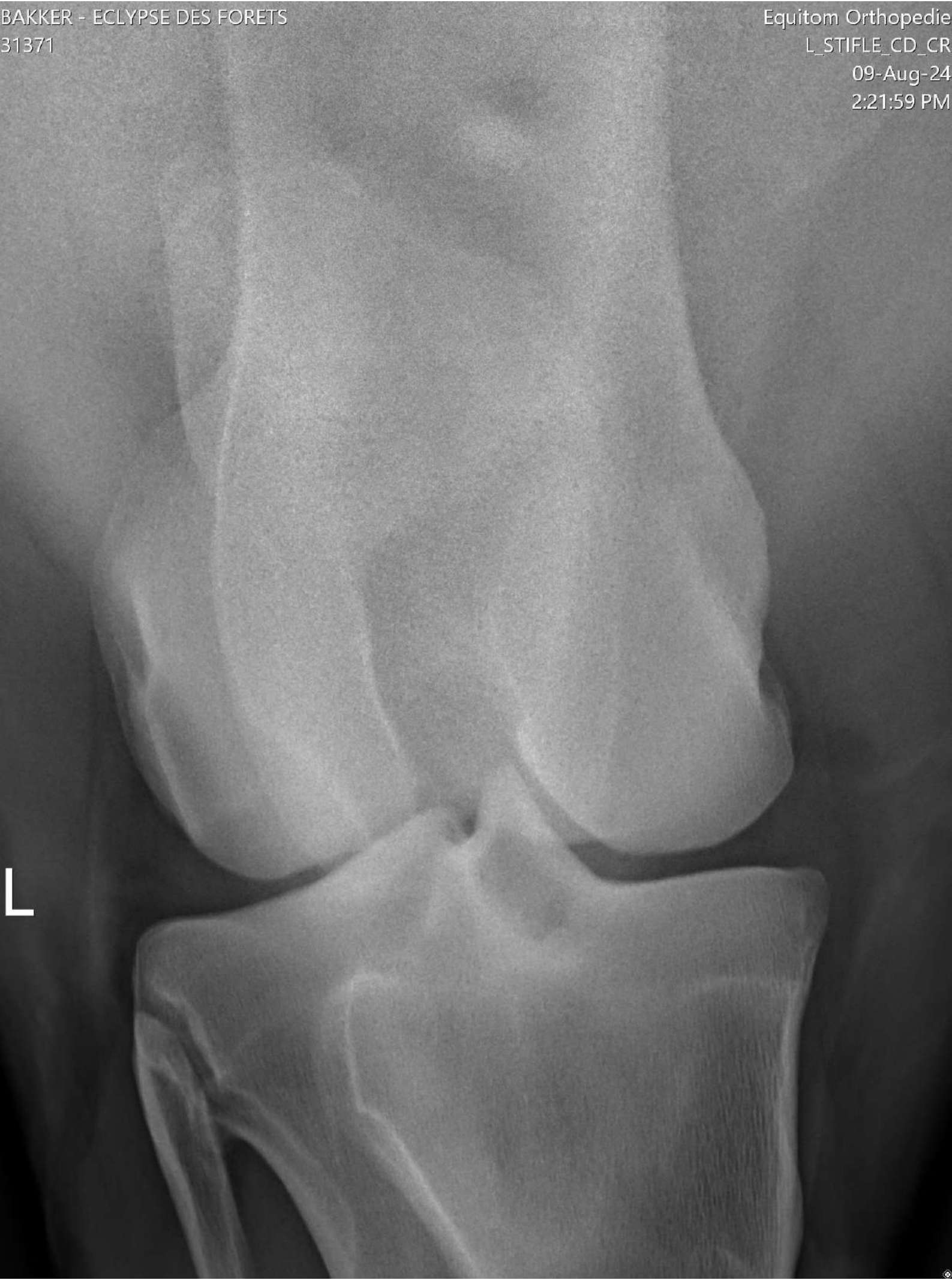

BAKKER - ECLYPSE DES FORETS  
31371

Equitom Orthopedie  
R\_STIFLE\_LM  
09-Aug-24  
2:23:02 PM

R

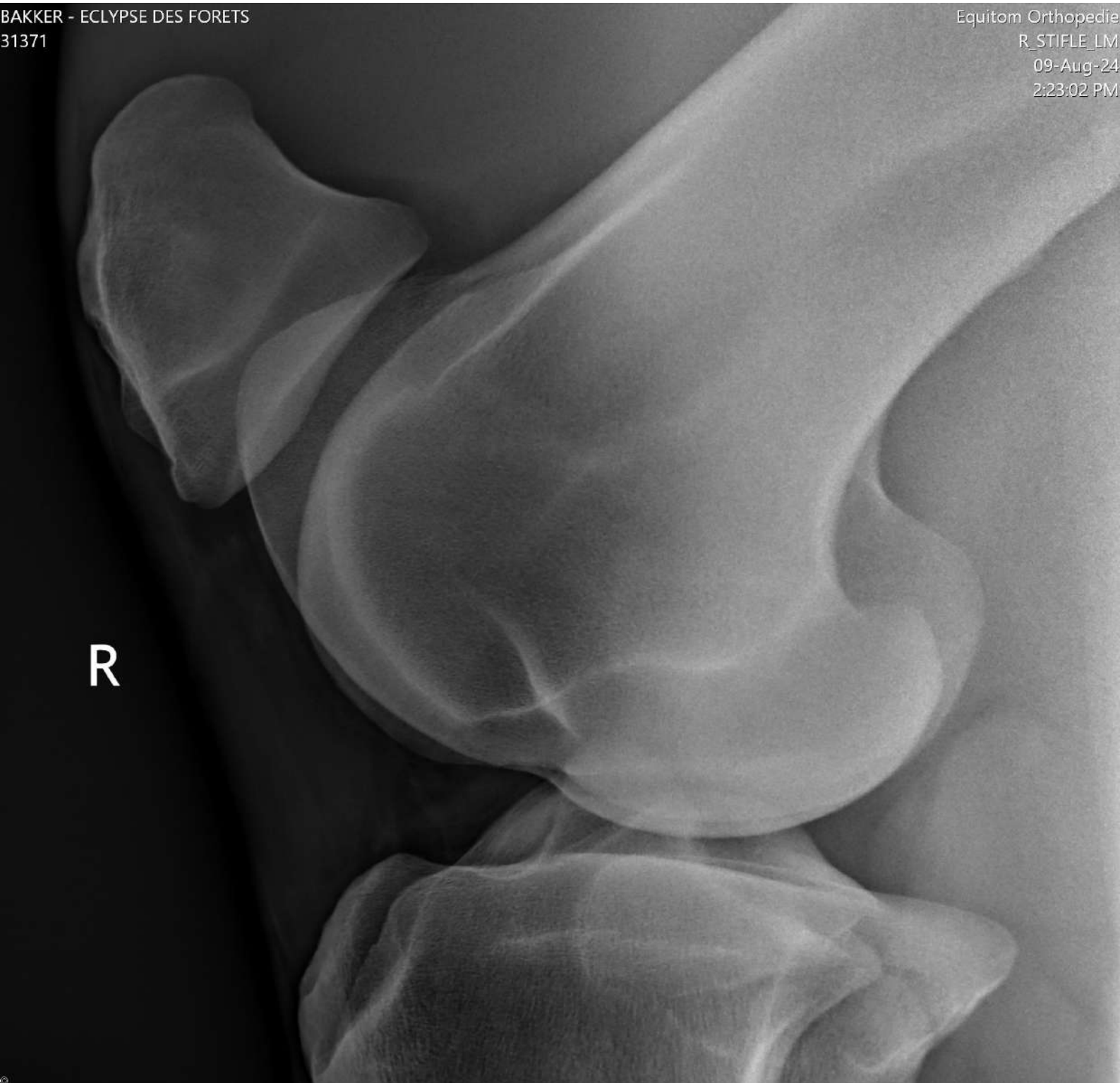

BAKKER - ECLYPSE DES FORETS  
31371

Equitom Orthopedie  
R\_STIFLE\_CD\_CR  
09-Aug-24  
2:24:22 PM

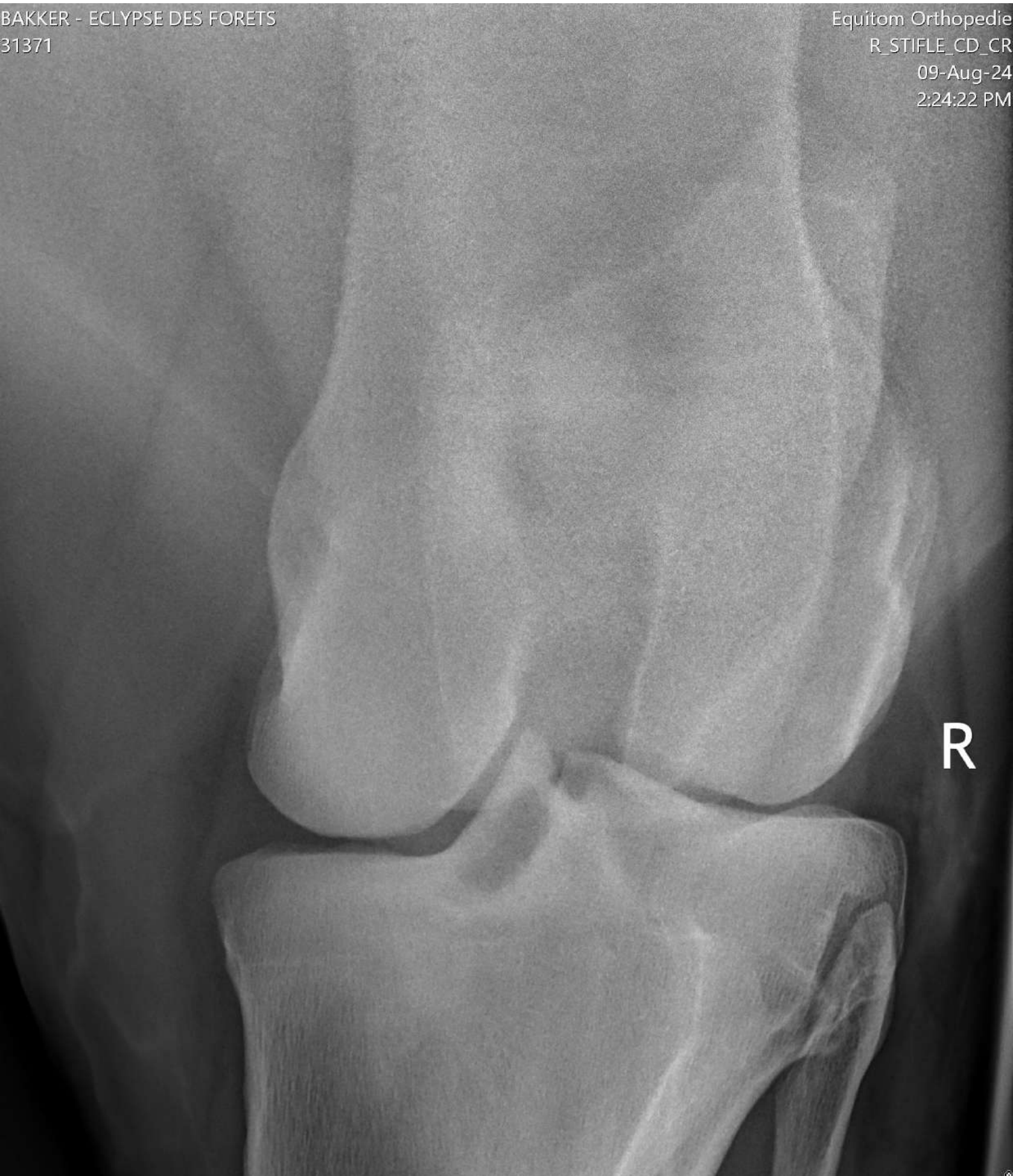

BAKKER - ECLYPSE DES FORETS  
31371

Equitom Orthopedie  
L\_HINDFOOT\_LM  
09-Aug-24  
2:24:39 PM

L

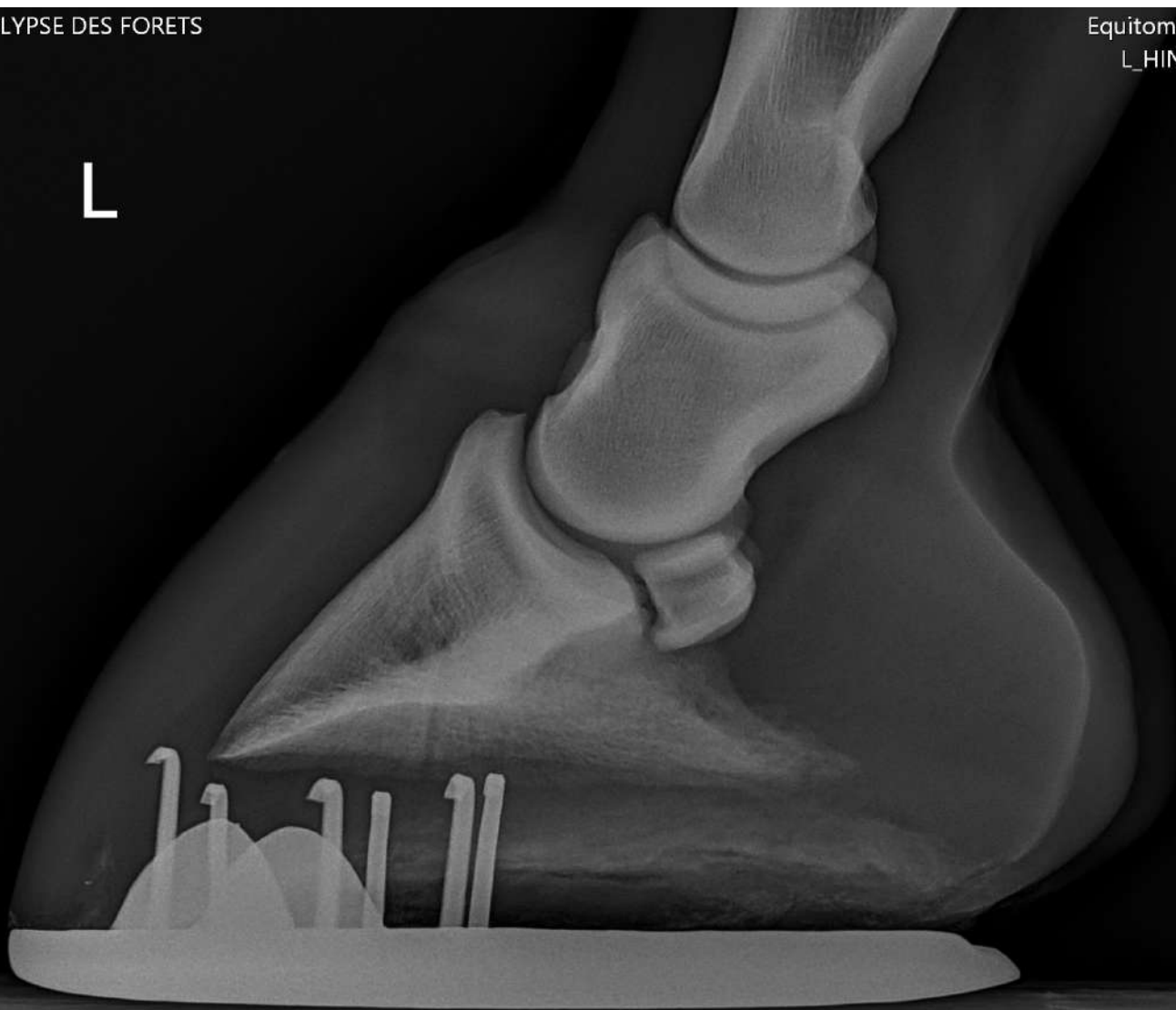

BAKKER - ECLYPSE DES FORETS  
31371

Equitom Orthopedie  
L\_HINDFOOT\_DP  
09-Aug-24  
2:25:31 PM

L

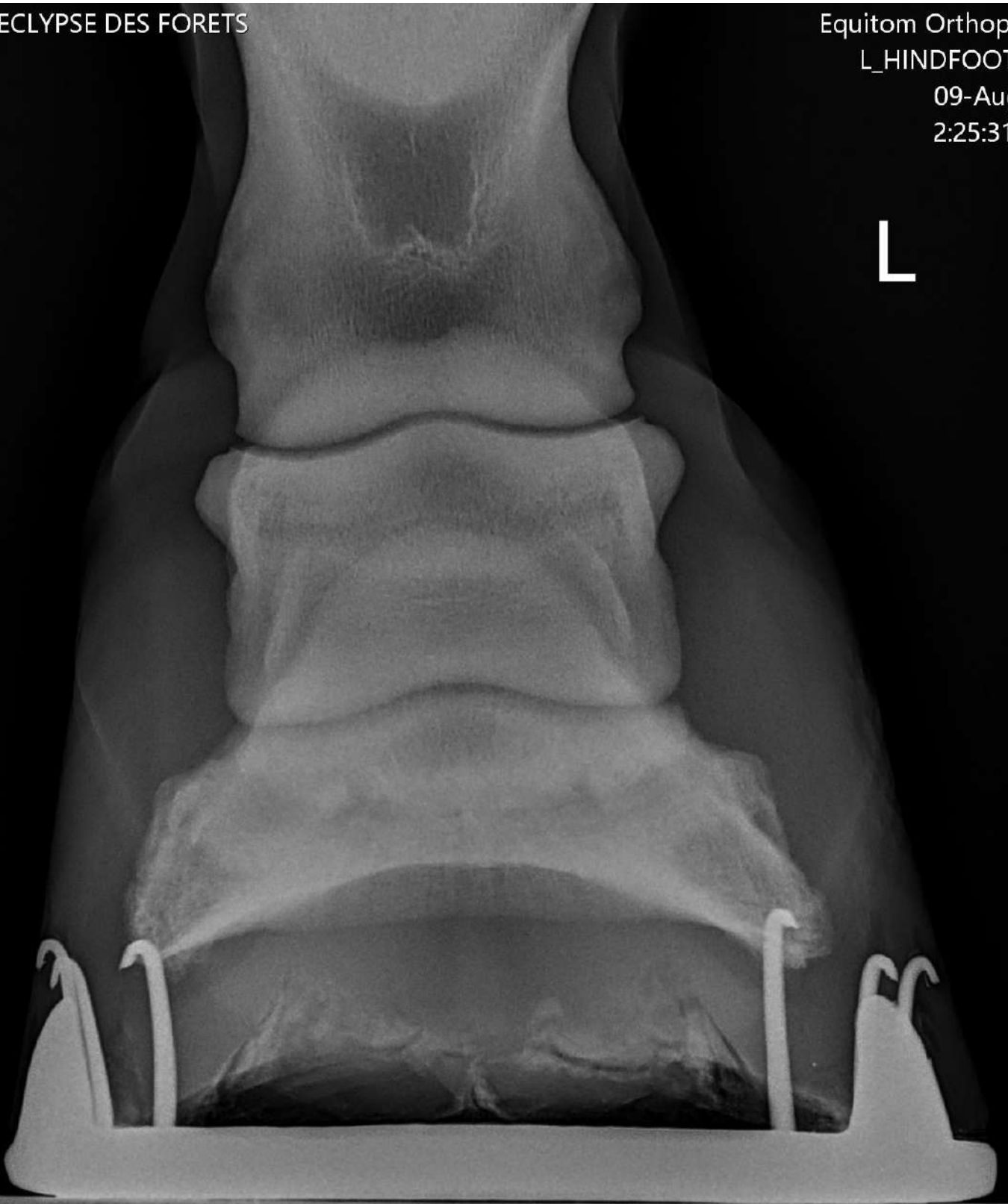

BAKKER - ECLYPSE DES FORETS  
31371

R

Equitom Orthopédie  
R\_HINDFOOT\_LM  
09-Aug-24  
2:26:02 PM

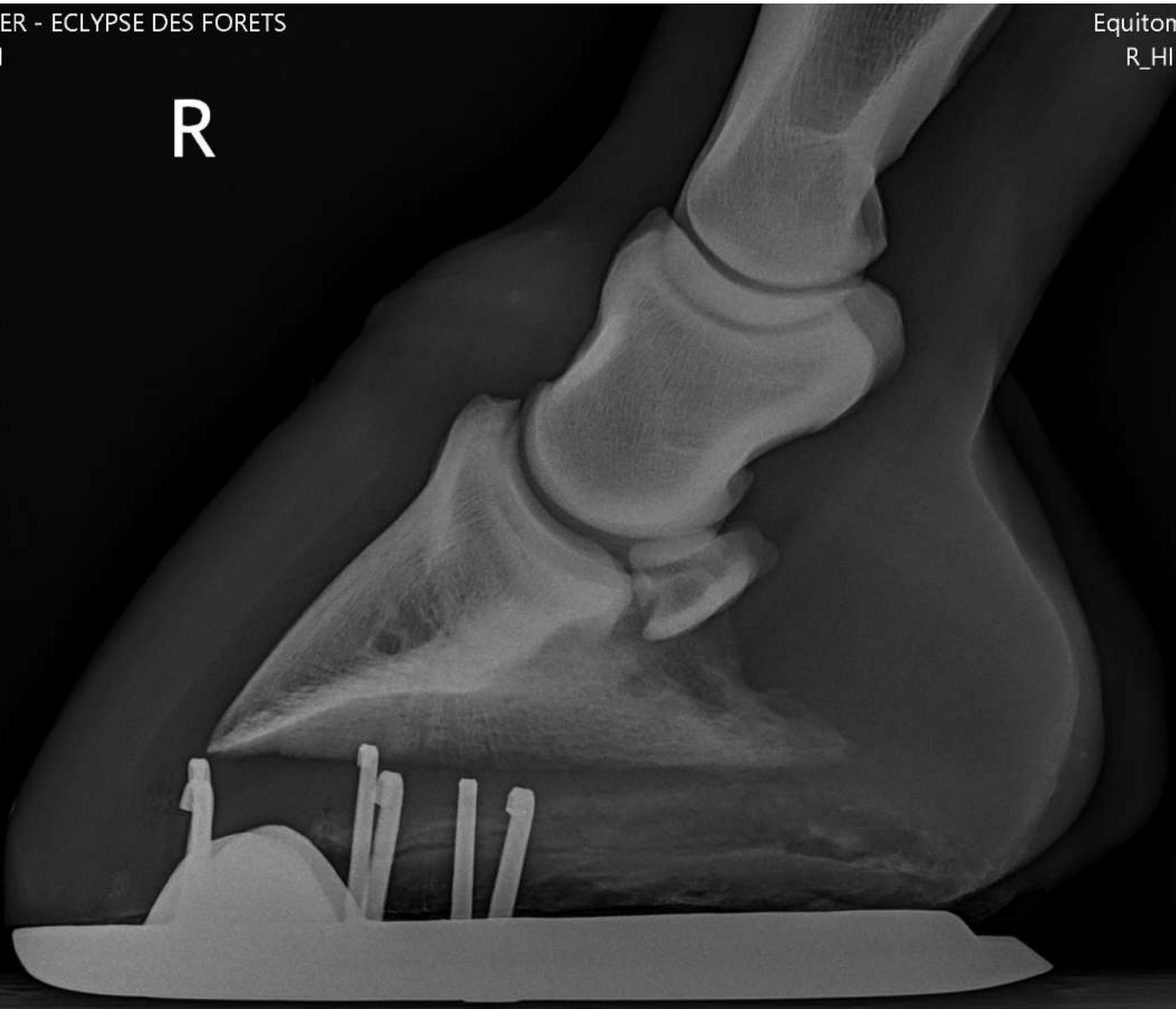

BAKKER - ECLYPSE DES FORETS  
31371

Equitom Orthopedie  
R\_HINDFOOT\_DP  
09-Aug-24  
2:26:18 PM

R

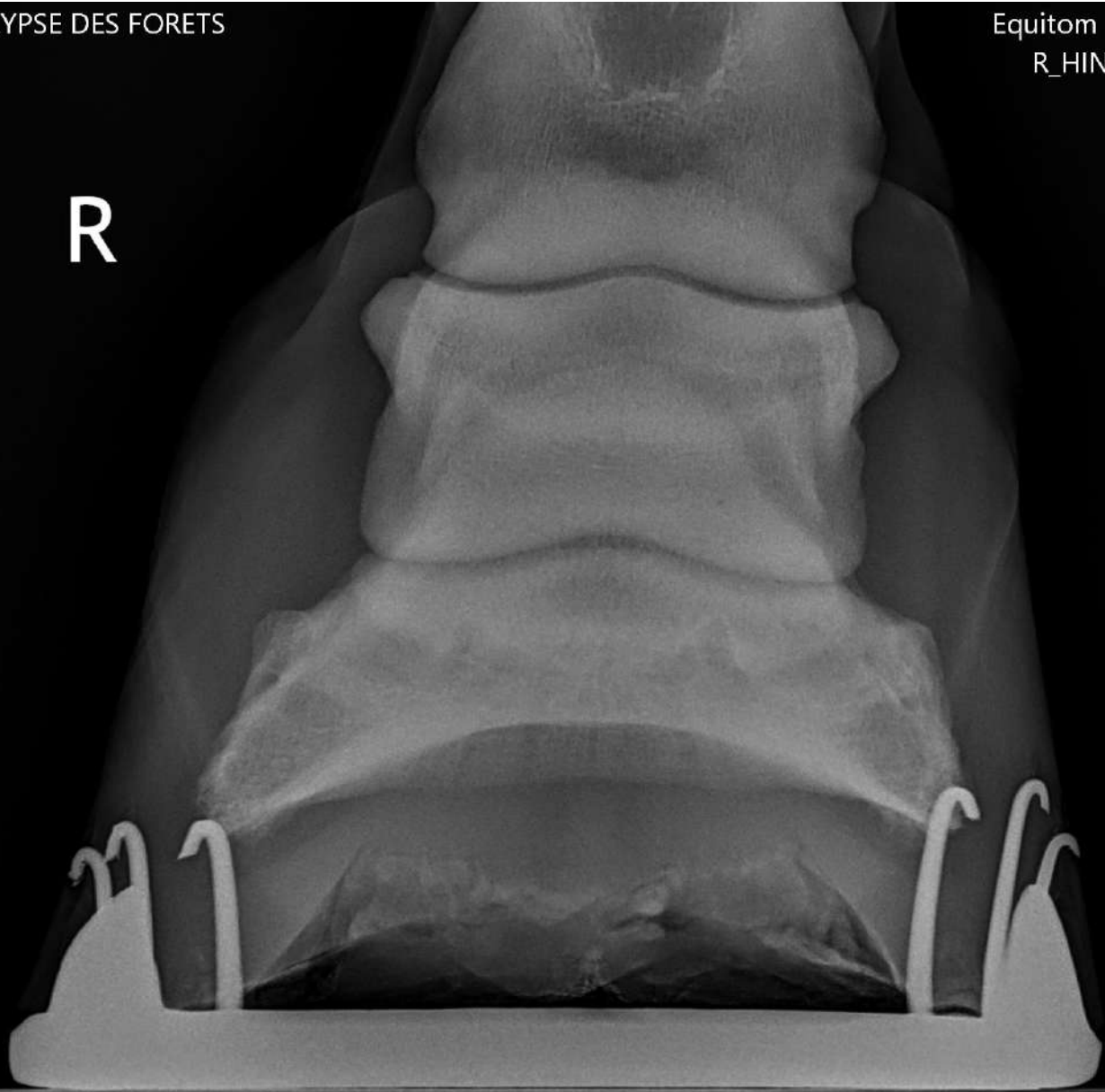



BAKKER - ECLYPSE DES FORETS  
31371

Equitom Orthopedie  
L\_FORENAVICULAR\_DP

09-Aug-24  
2:26:29 PM

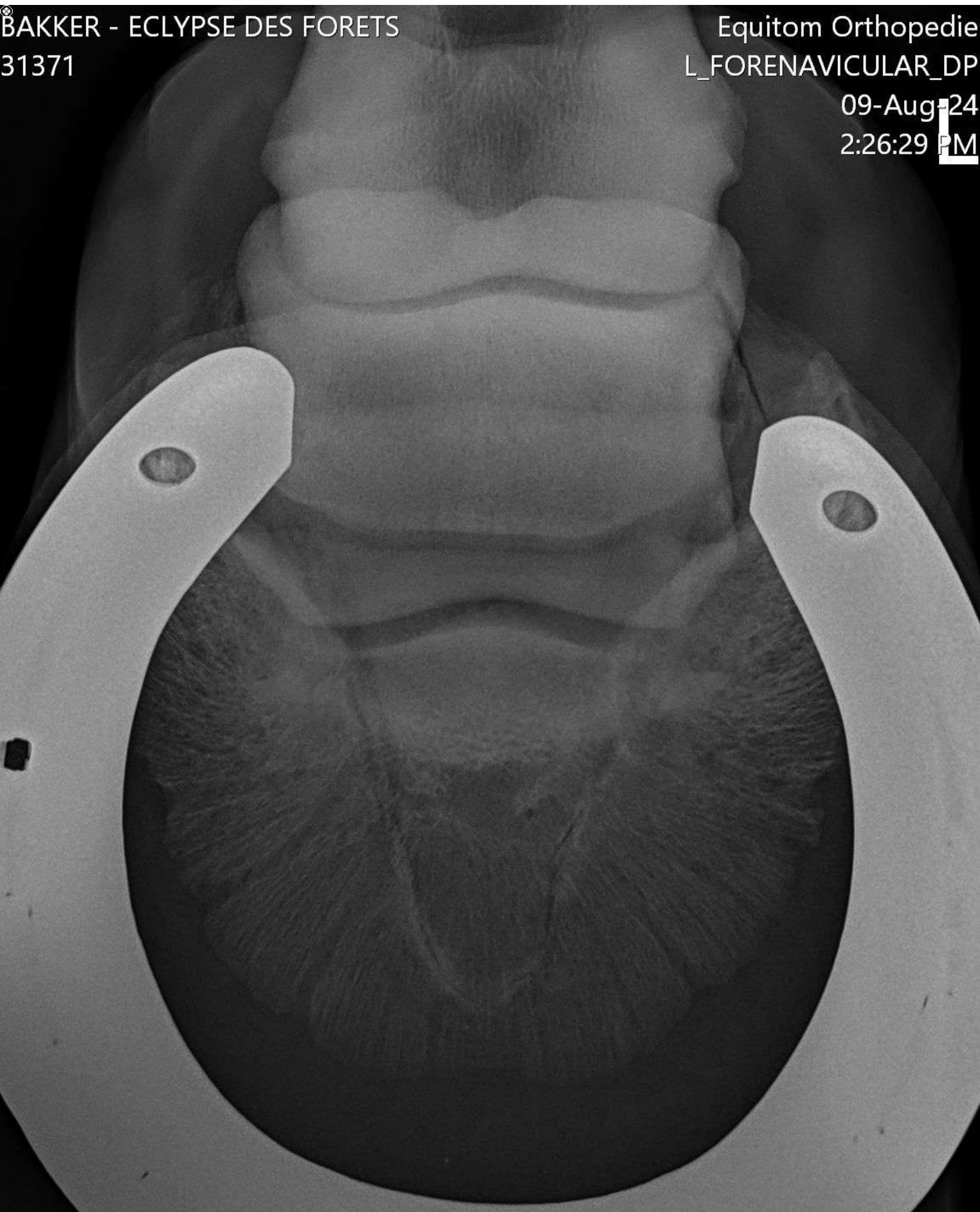

BAKKER - ECLYPSE DES FORETS  
31371

Equitom Orthopedie  
R\_FORENAVICULAR\_DP  
09-Aug-24  
2:27:41 PM

R

