

Clinique VETBRIERE
Img: 1
Anatomy: Pied
View: DP
Lat: AD

Vet Rec:
rozzonelli, little rock malouin
Cheval
Acq Dt: 15/11/2024
Acq Tm: 11:09

D

76 kVp 1,6 mAs 15 mA

DX

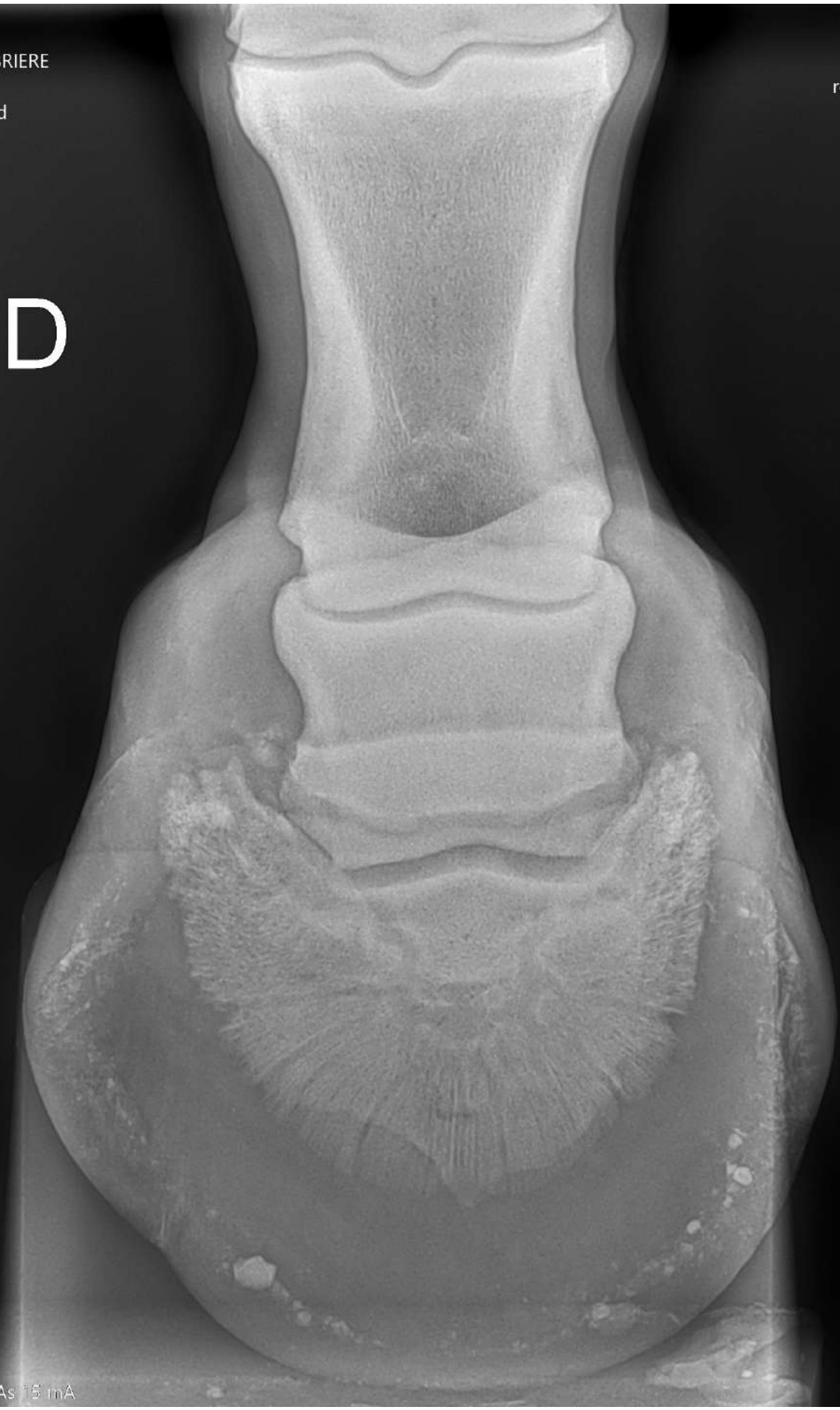

Clinique VETBRIERE
Img: 2
Anatomy: Pied
View: DP
Lat: AD

Vet Rec:
rozzonelli, little rock malouin
Cheval
Acq Dt: 15/11/2024
Acq Tm: 11:10

D

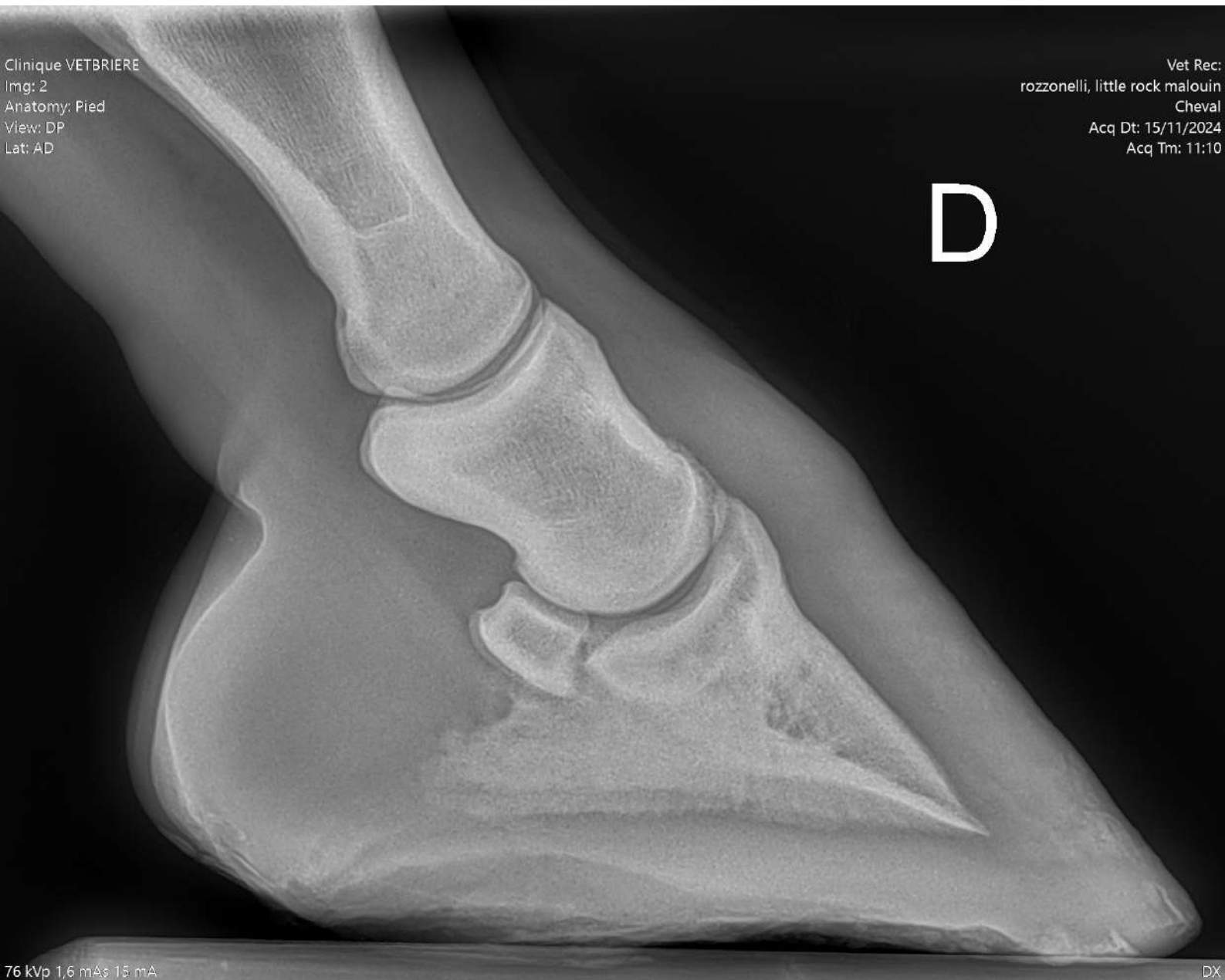

76 kVp 1,6 mAs 15 mA

DX

Clinique VETBRIERE
Img: 3
Anatomy: Pied
View: DP
Lat: AG

Vet Rec:
rozzonelli, little rock malouin
Cheval
Acq Dt: 15/11/2024
Acq Tm: 11:12

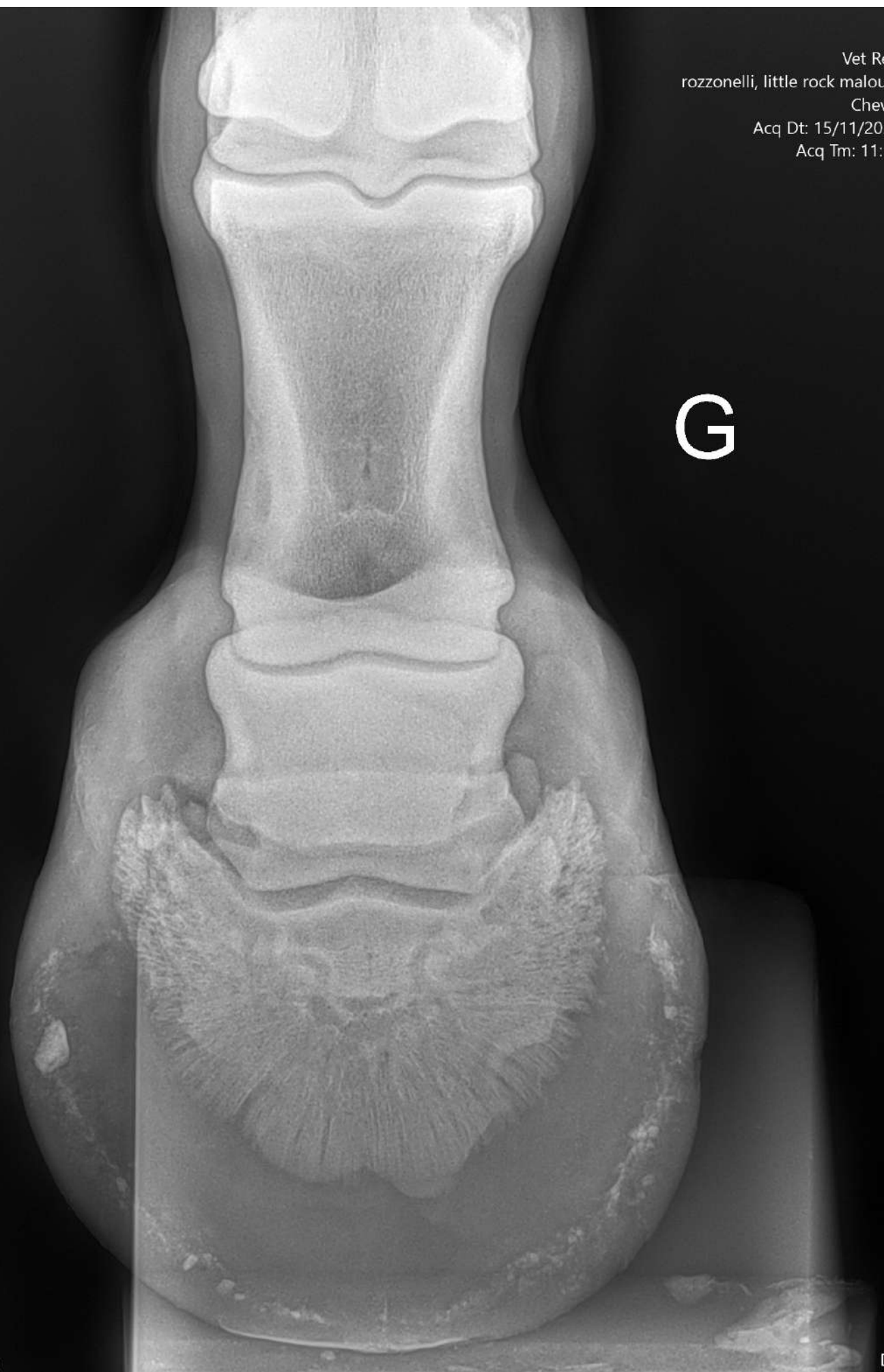

G

76 kVp 1,6 mAs 15 mA

DX

Clinique VETBRIERE
Img: 4
Anatomy: Pied
View: Latéral
Lat: AG

Vet Rec:
rozzonelli, little rock malouin
Cheval
Acq Dt: 15/11/2024
Acq Tm: 11:14

G

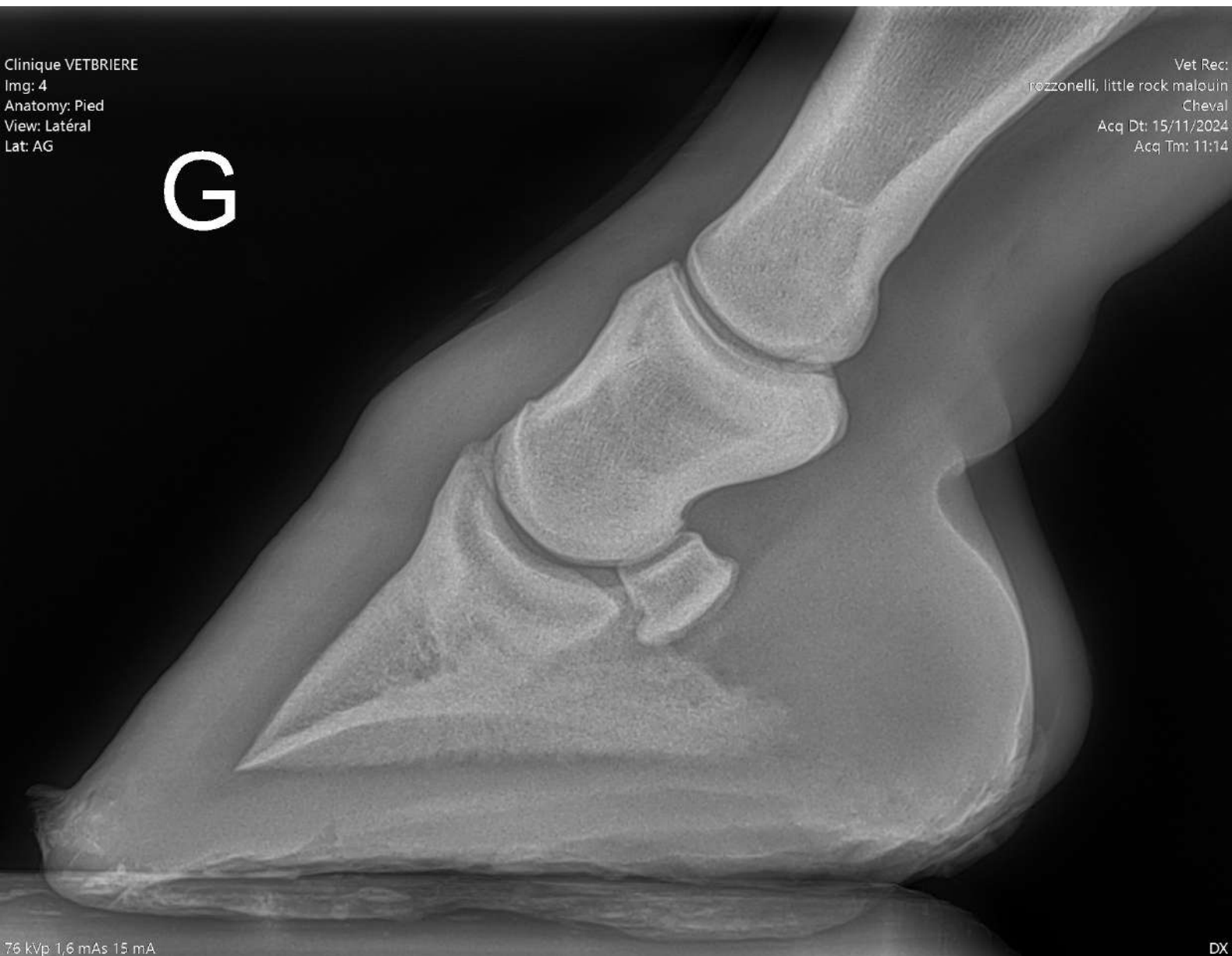

76 kVp 1,6 mAs 15 mA

DX

Clinique VETBRIERE
Img: 6
Anatomy: Boulet
View: Latéral
Lat: AG

Vet Rec:
rozzonelli, little rock malouin
Cheval
Acq Dt: 15/11/2024
Acq Tm: 11:16

AG

G

76 kVp 1,6 mAs 15 mA

DX

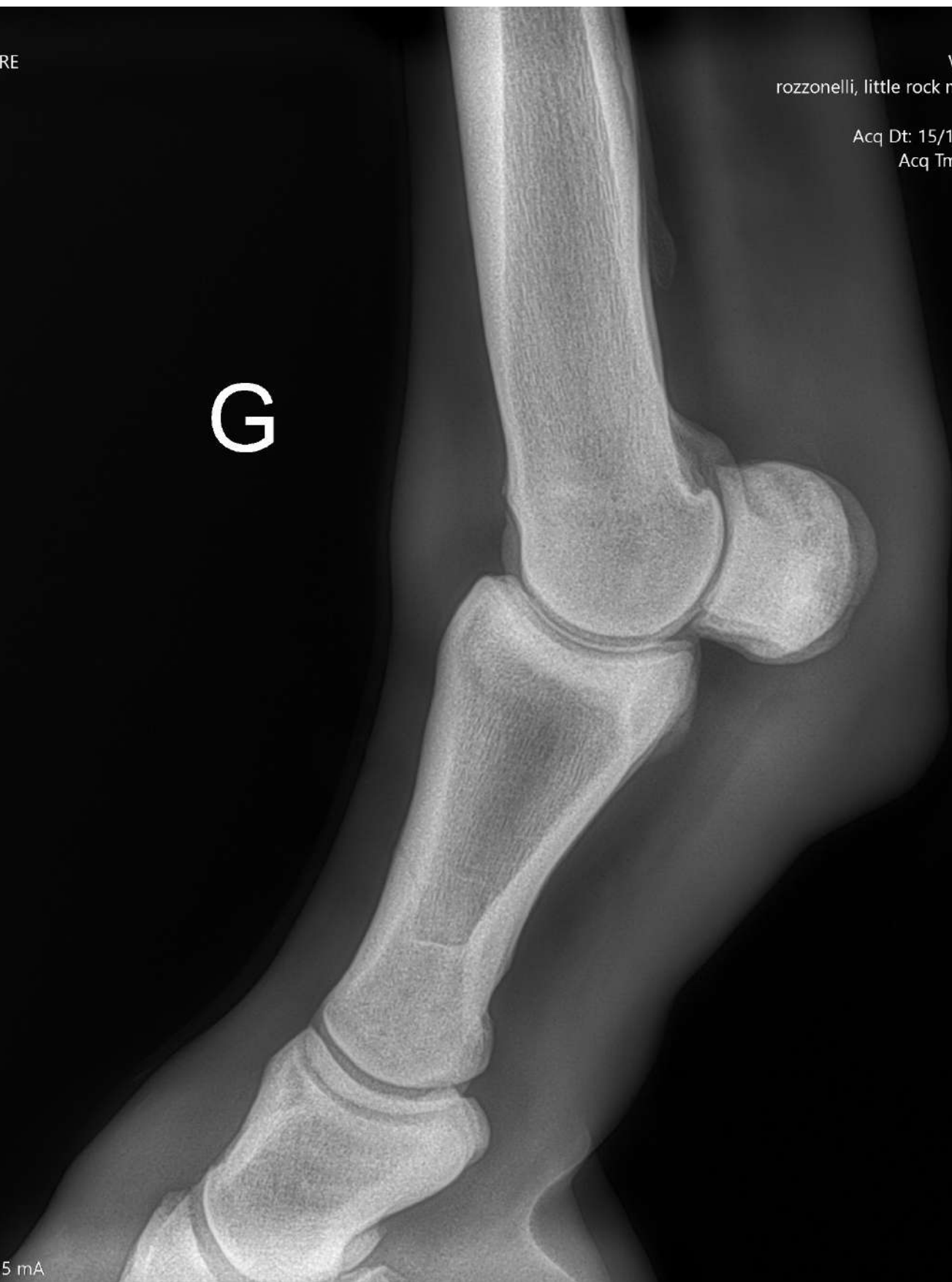

Clinique VETBRIERE
Img: 7
Anatomy: Boulet
View: DP
Lat: AG

Vet Rec:
rozzonelli, little rock malouin
Cheval
Acq Dt: 15/11/2024
Acq Tm: 11:16

AG

G

76 kVp 1,6 mAs 15 mA

DX

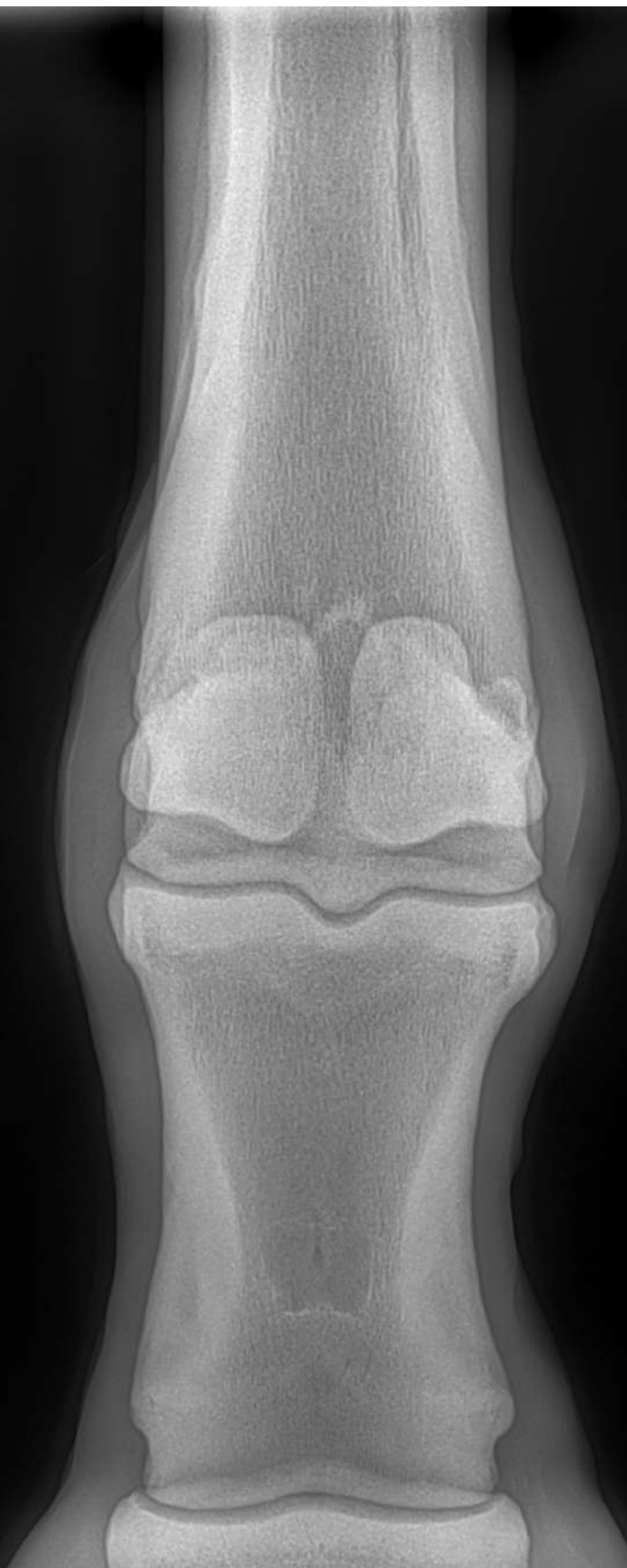

Clinique VETBRIERE
Img: 8
Anatomy: Boulet
View: Latéral
Lat: PG

Vet Rec:
rozzonelli, little rock malouin
Cheval
Acq Dt: 15/11/2024
Acq Tm: 11:17

PG

G

76 kVp 1.0 mAs 15 mA

DX

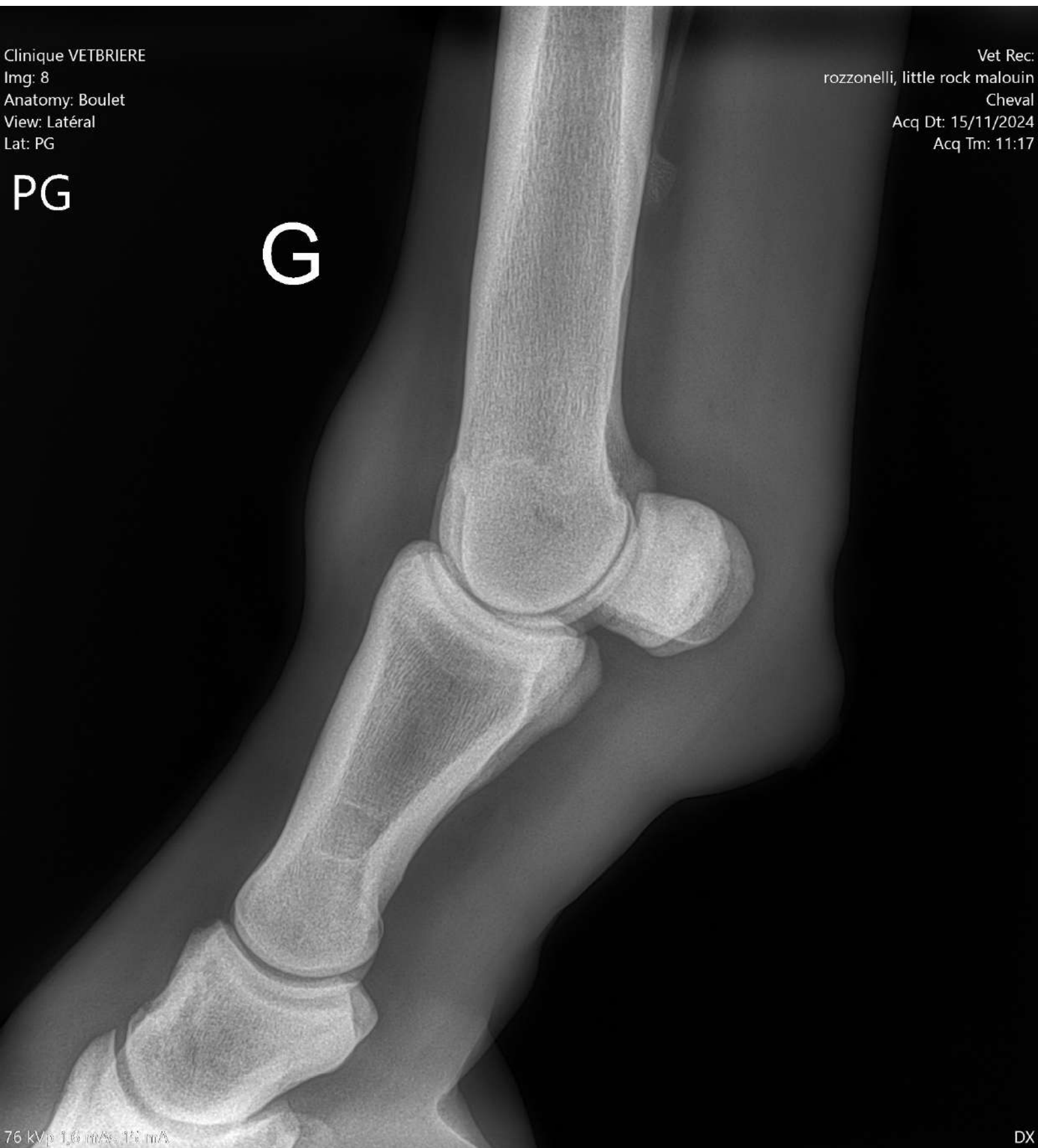

Clinique VETBRIERE
Img: 10
Anatomy: Boulet
View: DP
Lat: PG

Vet Rec:
rozzonelli, little rock malouin
Cheval
Acq Dt: 15/11/2024
Acq Tm: 11:18

PG

G

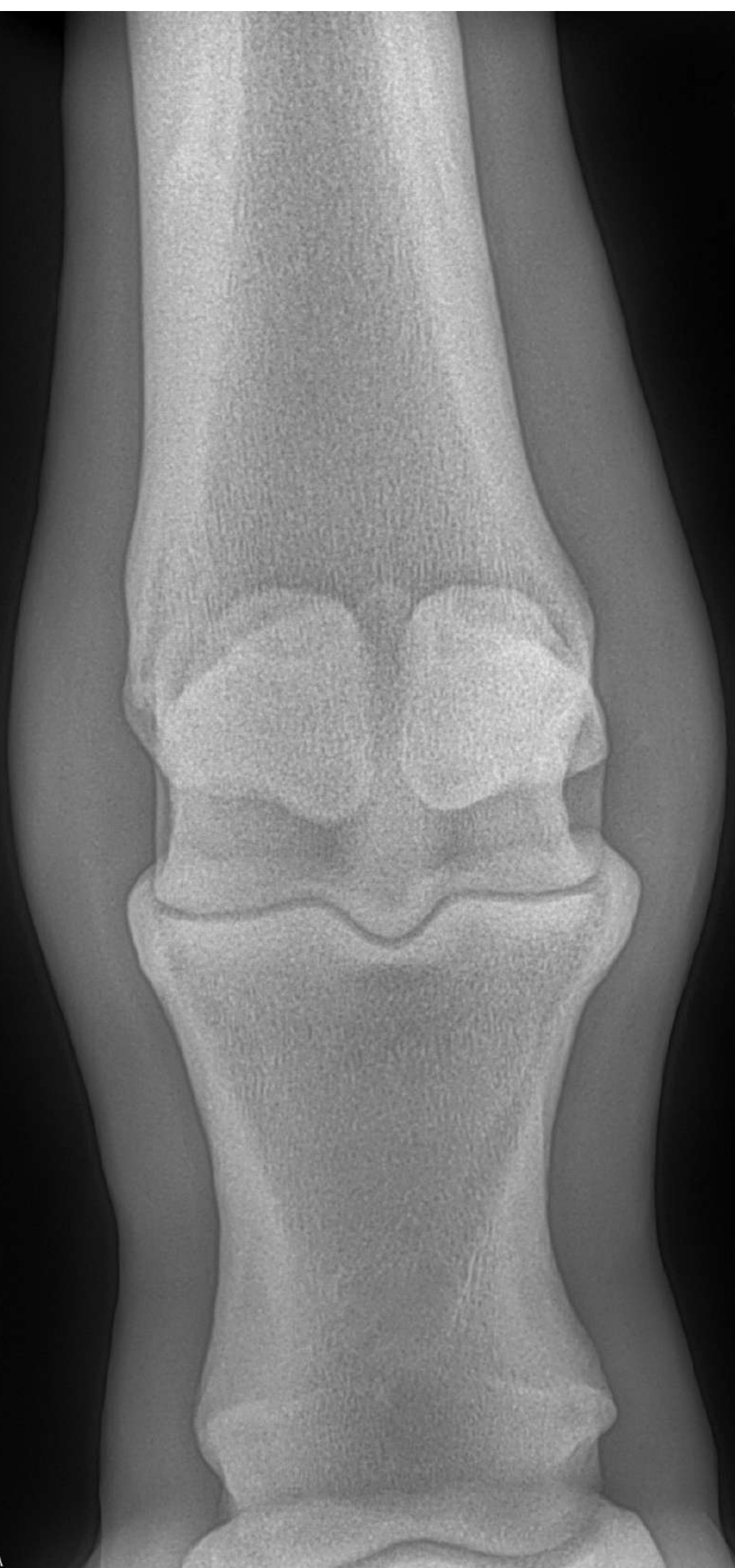

Clinique VETBRIER
Img: 11
Anatomy: Tarse
View: Latéral
Lat: PG

Vet Rec:
rozzonelli, little rock malouin
Cheval
Acq Dt: 15/11/2024
Acq Tm: 11:20

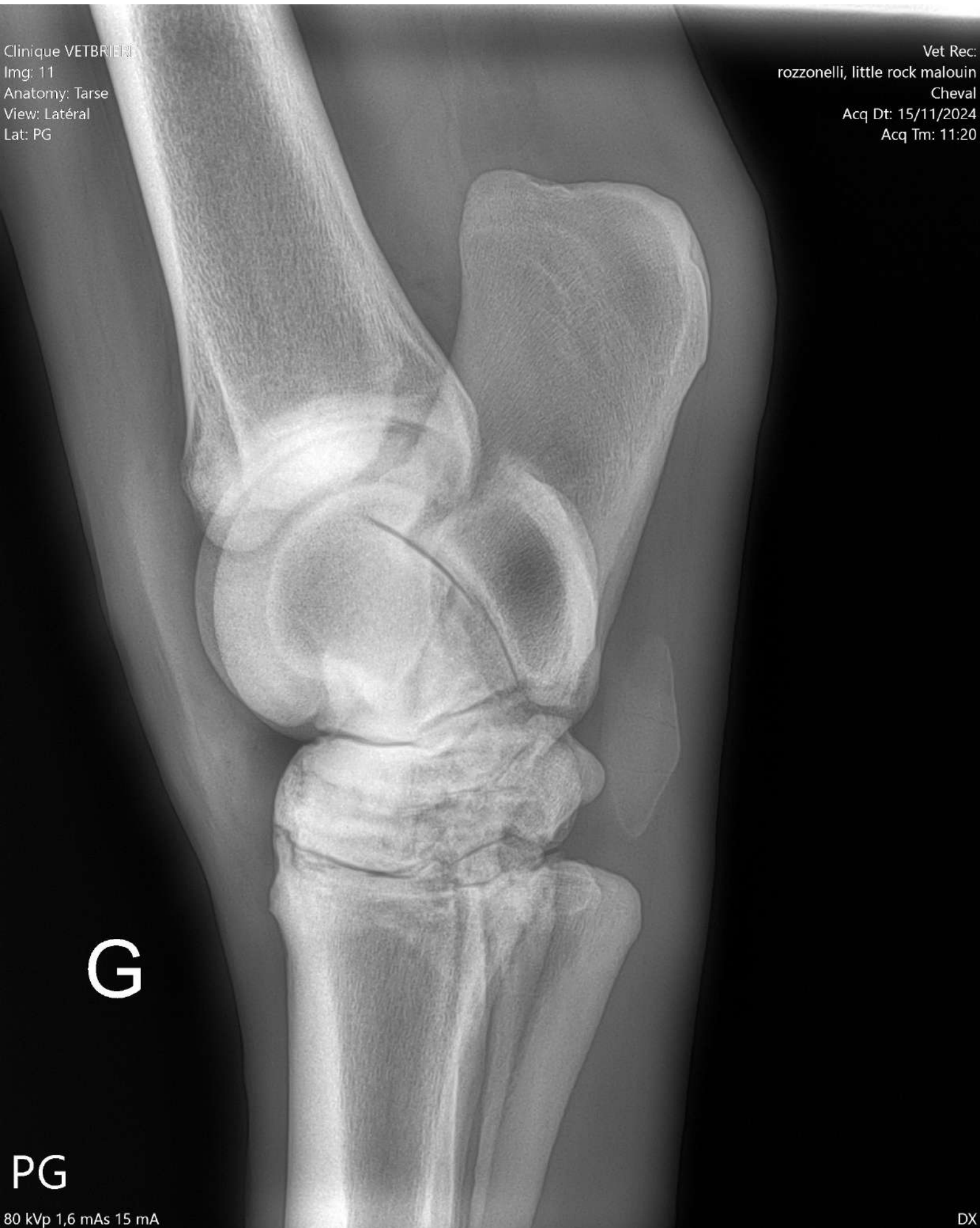

G

PG

80 kVp 1,6 mAs 15 mA

DX

Clinique VETBRIERE
Img: 12
Anatomy: Tarse
View: DP
Lat: PG

Vet Rec:
rozzonelli, little rock malouin
Cheval
Acq Dt: 15/11/2024
Acq Tm: 11:21

PG

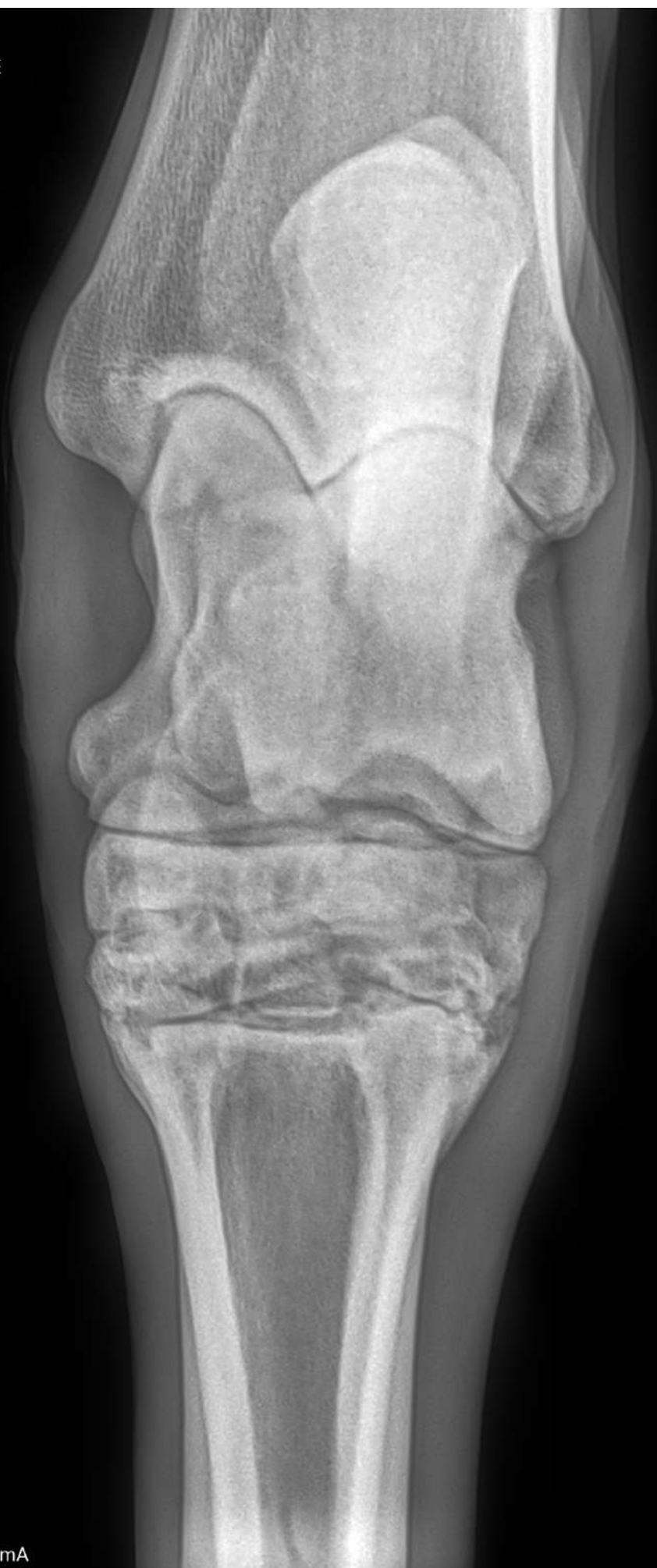

G

Clinique VETBRIERE
Img: 13
Anatomy: Grasset
View: Latéral
Lat: PG

Web Rec:
rozzonelli, little rock markain
<Ghesw
Acq Dt: 15/11/2024
Acq Tim: 11:22

G

PG

80 kVp 2 mAs 15 mA

100

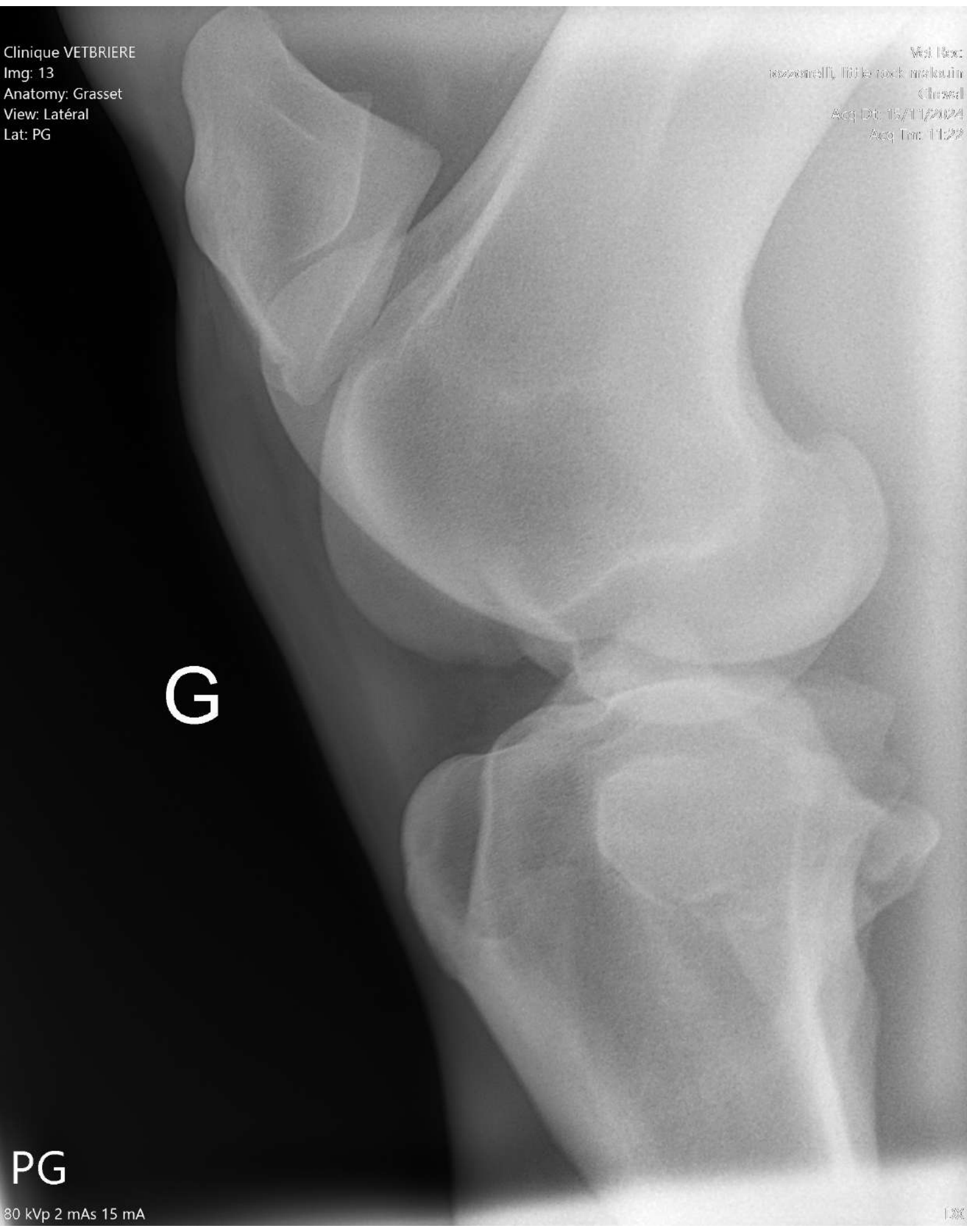

Clinique VETBRIERE
Img: 14
Anatomy: Grasset
View: Caudo-crânial
Lat: PG

Vet Rec:
rozzoni i, little rock malouin
Cheval
Acq Dt: 15/11/2024
Acq Tm: 11:23

G

PG

90 kVp 5 mAs 15 mA

DX

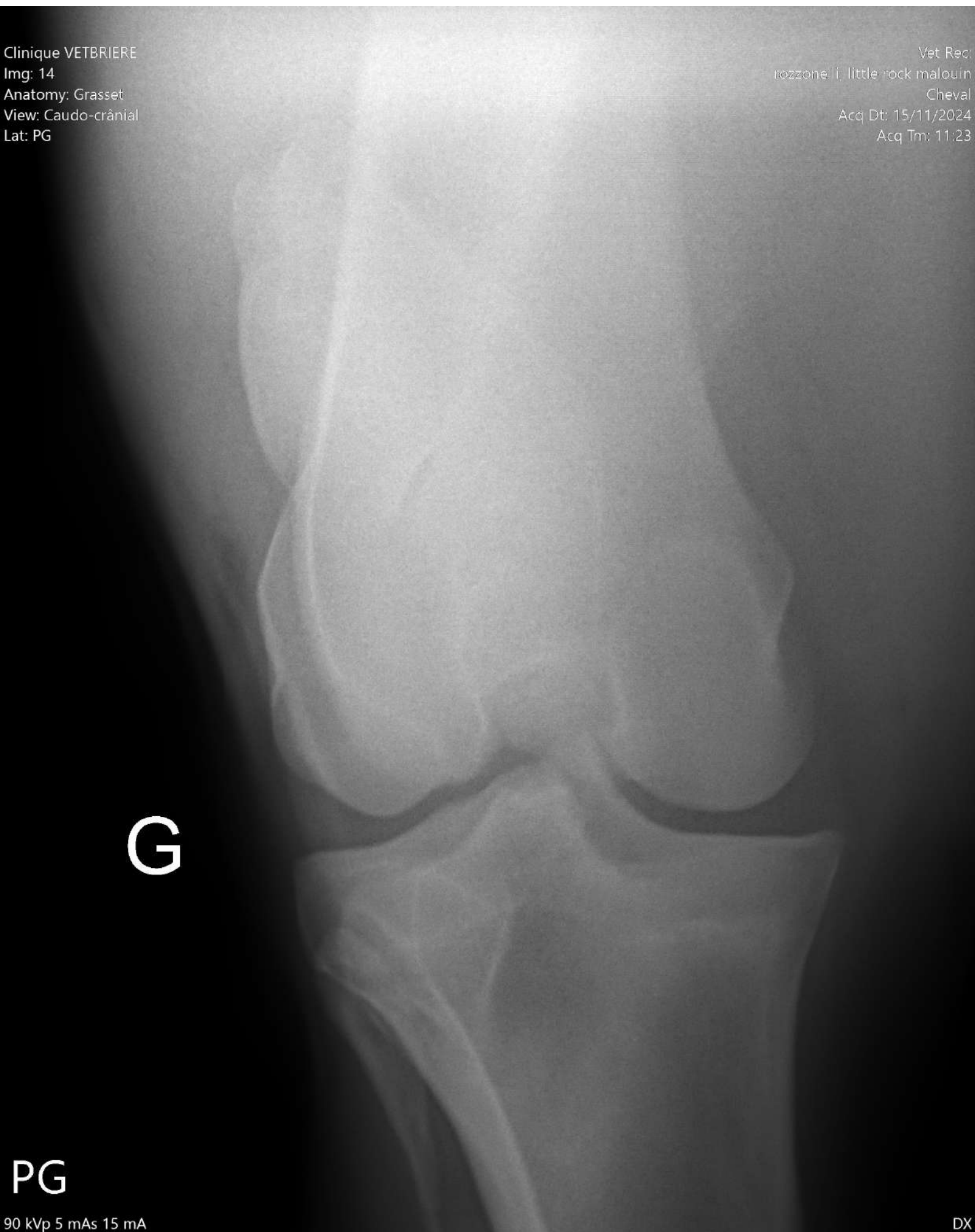

Clinique VETBRIERE
Img: 15
Anatomy: Grasset
View: Caudo-crânial
Lat: PD

Vet Rec:
rozzonelli, little rock malouin
Cheval
Acq Dt: 15/11/2024
Acq Tm: 11:24

D

PD

90 kVp 5 mAs 15 mA

DX

Cliniques VÉTÉRÉRE
Imag: 16
Anatomy: Cheval
View: Latéral
List: 110

Vet Rec:
rozzonelli, little rock malouin
Cheval
Acq Dt: 15/11/2024
Acq Tm: 11:24

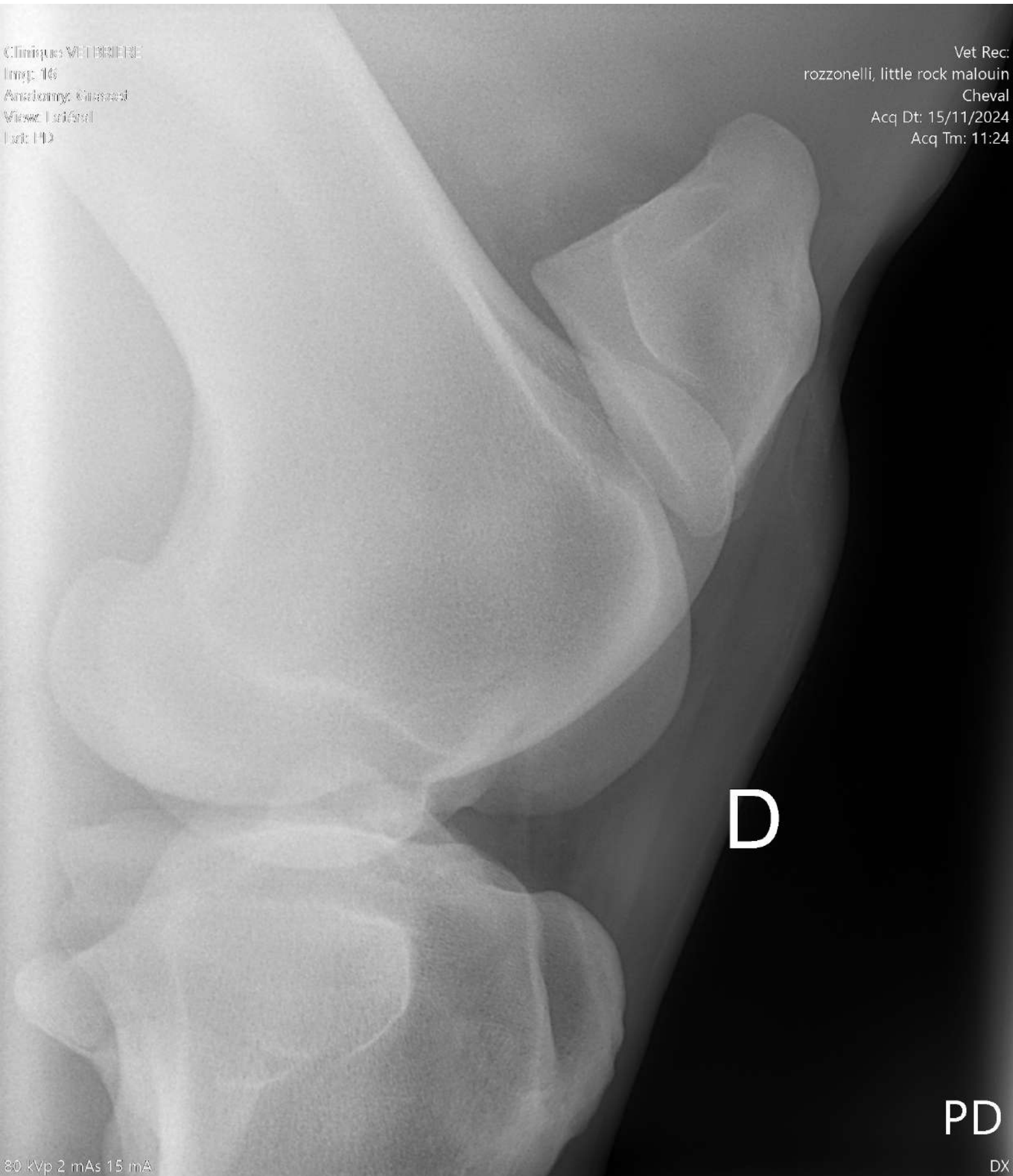

D

PD

80 kVp 2 mAs 15 mA

DX

Clinique VETBRIERE
Img: 17
Anatomy: Tarse
View: Latéral
Lat: PD

Vet Rec:
rozzonelli, little rock malouin
Cheval
Acq Dt: 15/11/2024
Acq Tm: 11:25

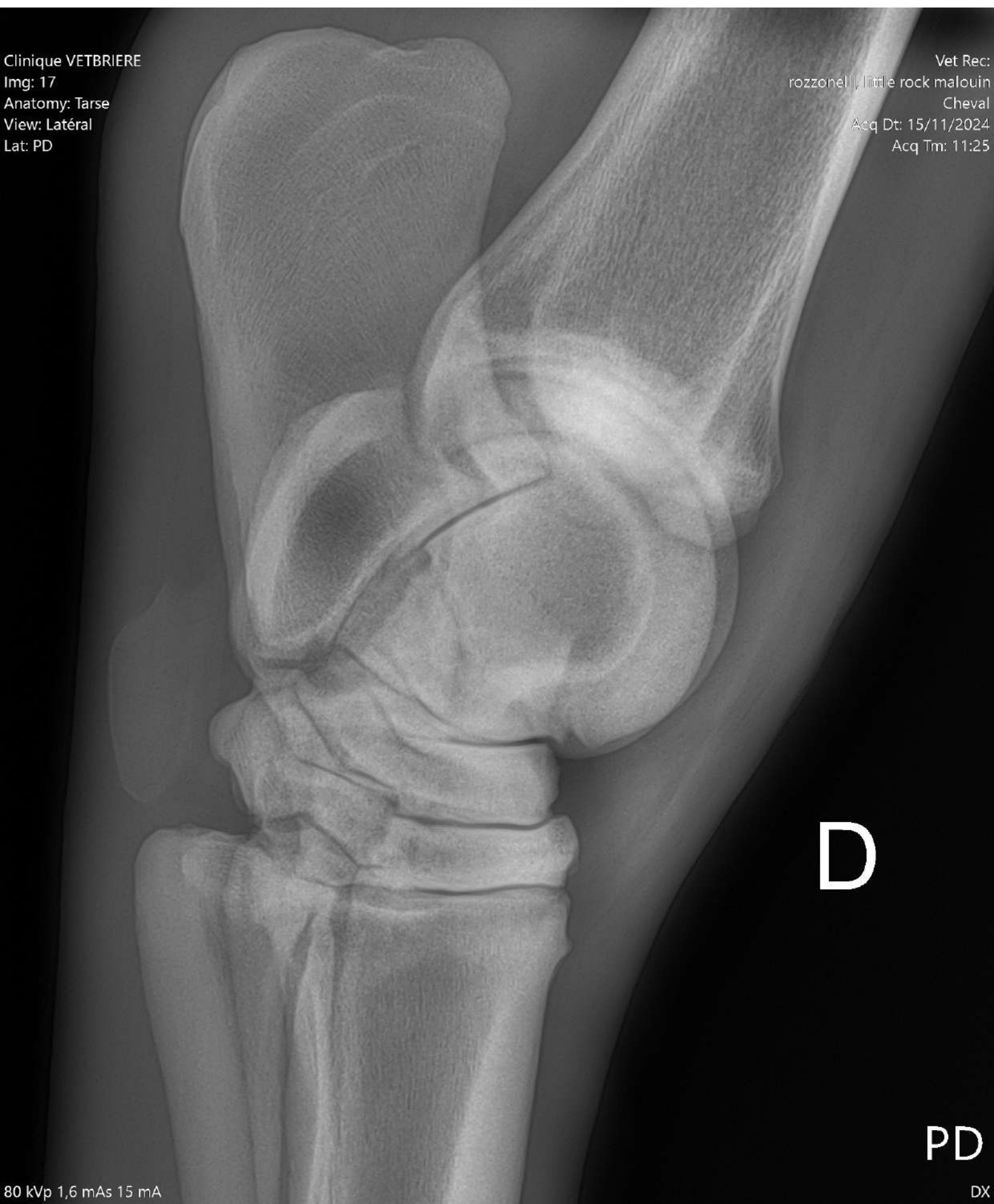

D

PD

80 kVp 1,6 mAs 15 mA

DX

Clinique VETBRIERE
Img: 18
Anatomy: Tarse
View: DP
Lat: PD

Vet Rec:
rozzonelli, little rock malouin
Cheval
Acq Dt: 15/11/2024
Acq Tm: 11:26

PD

D

80 kVp 3,2 mAs 15 mA

DX

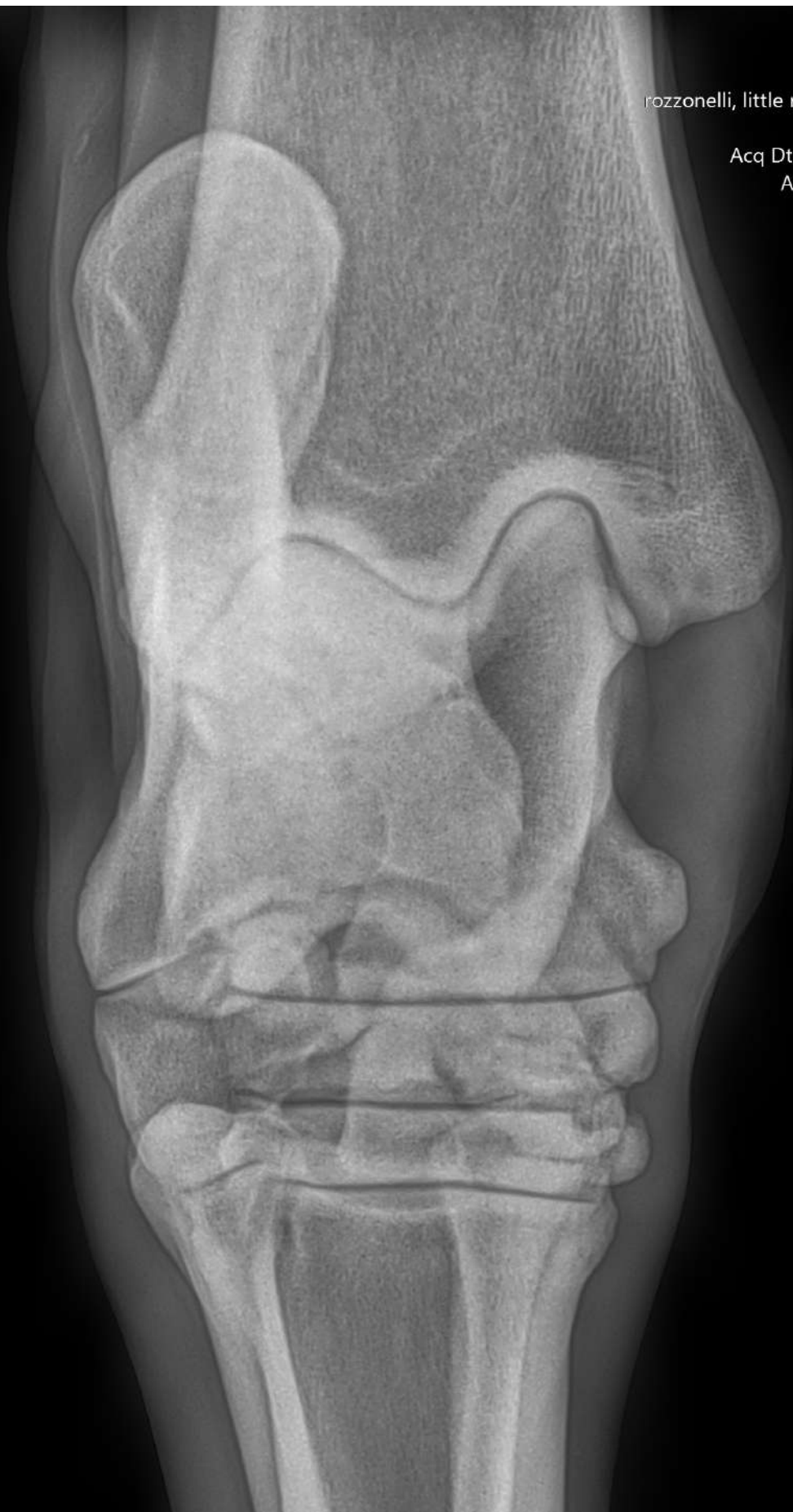

Clinique VETBRIERE
Img: 19
Anatomy: Boulet
View: Médial
Lat: PD

Vet Rec:
rozzonelli, little rock malouin
Cheval
Acq Dt: 15/11/2024
Acq Tm: 11:27

D

76 kVp 1,6 mAs 15 mA

DX

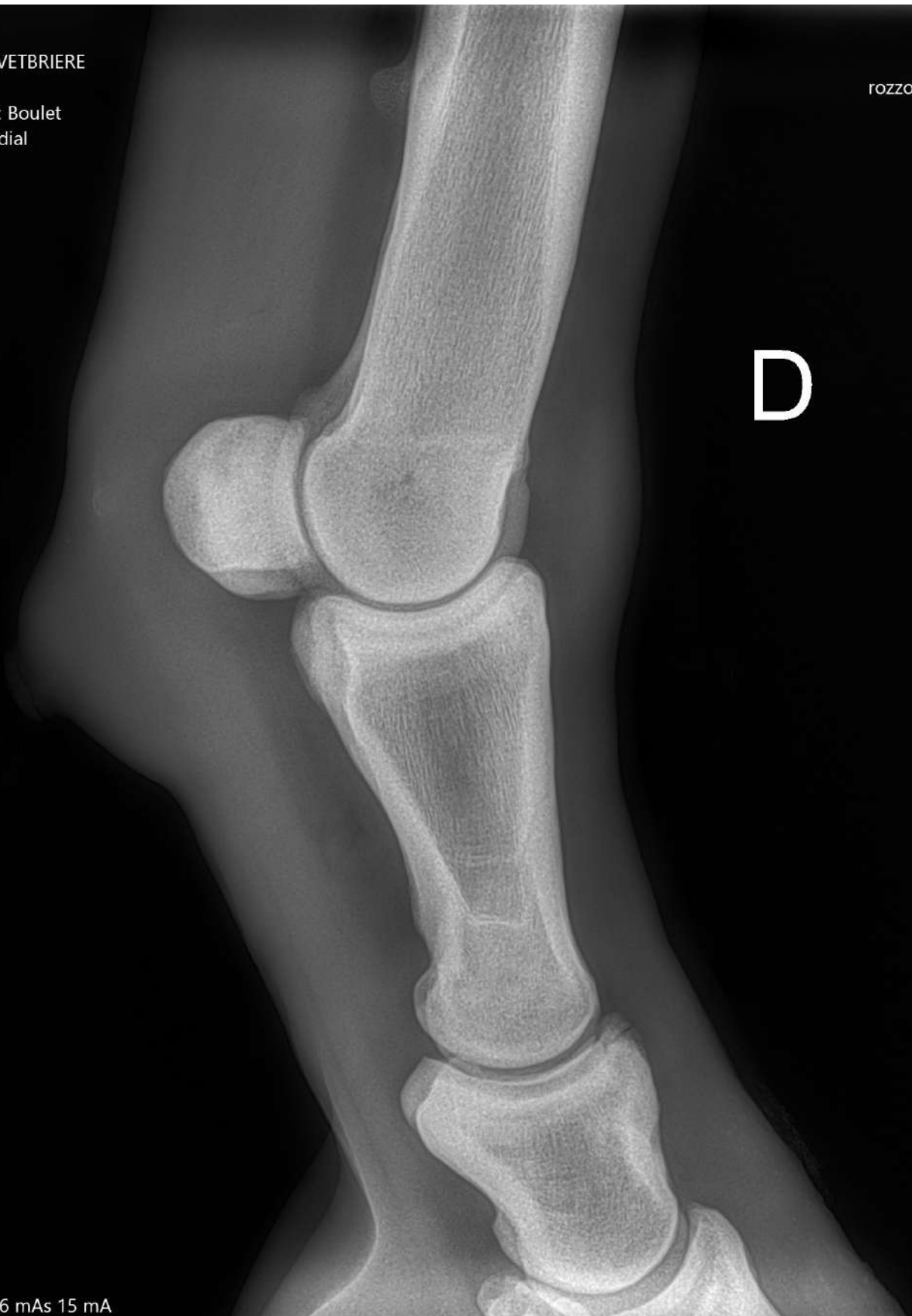

Clinique VETBRIERE
Img: 20
Anatomy: Boulet
View: DP
Lat: PD

Vet Rec:
rozzonelli, little rock malouin
Cheval
Acq Dt: 15/11/2024
Acq Tm: 11:27

PD

D

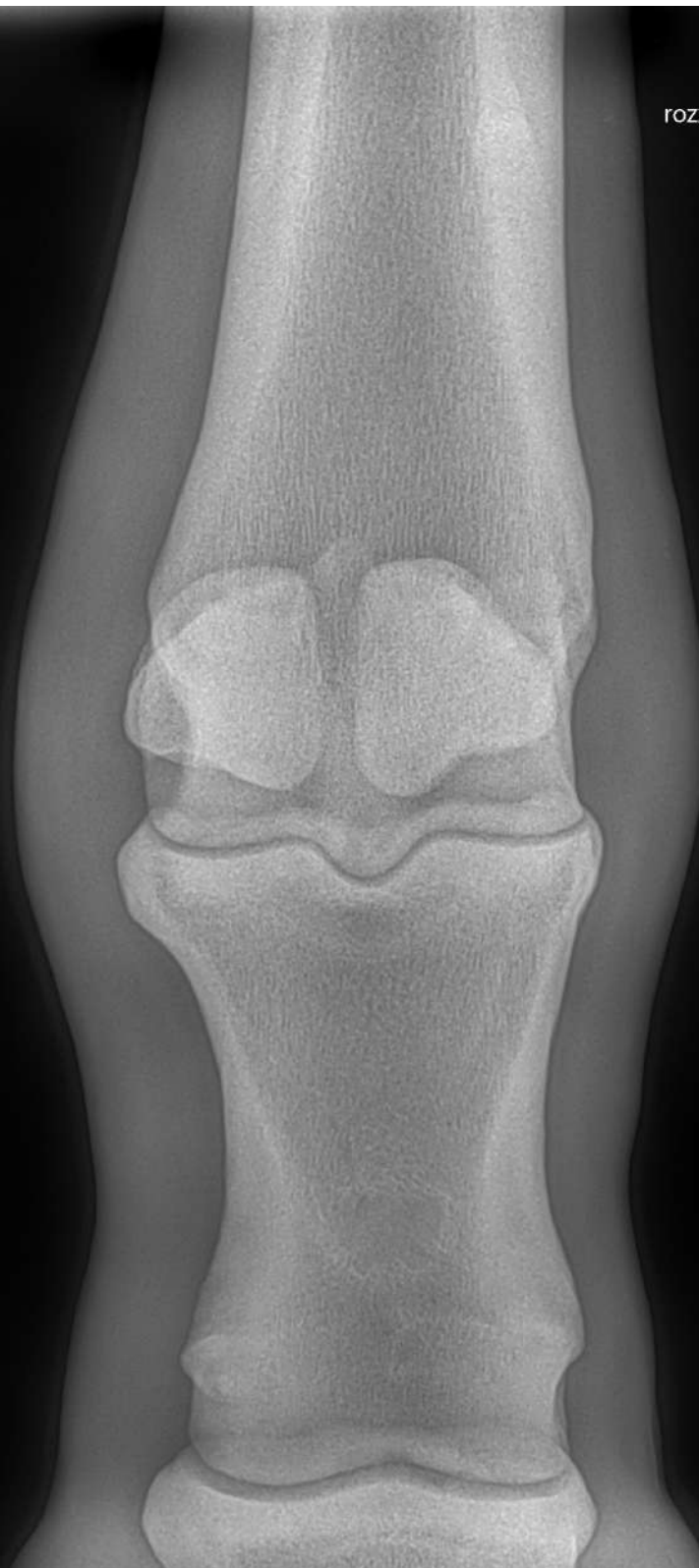

76 kVp 1,6 mAs 15 mA

DX

Clinique VETBRIERE
Img: 21
Anatomy: Boulet
View: Latéral
Lat: AD

Vet Rec:
rozzonelli, little rock malouin
Cheval
Acq Dt: 15/11/2024
Acq Tm: 11:28

AD

D

76 kVp 1,6 mAs 15 mA

DX

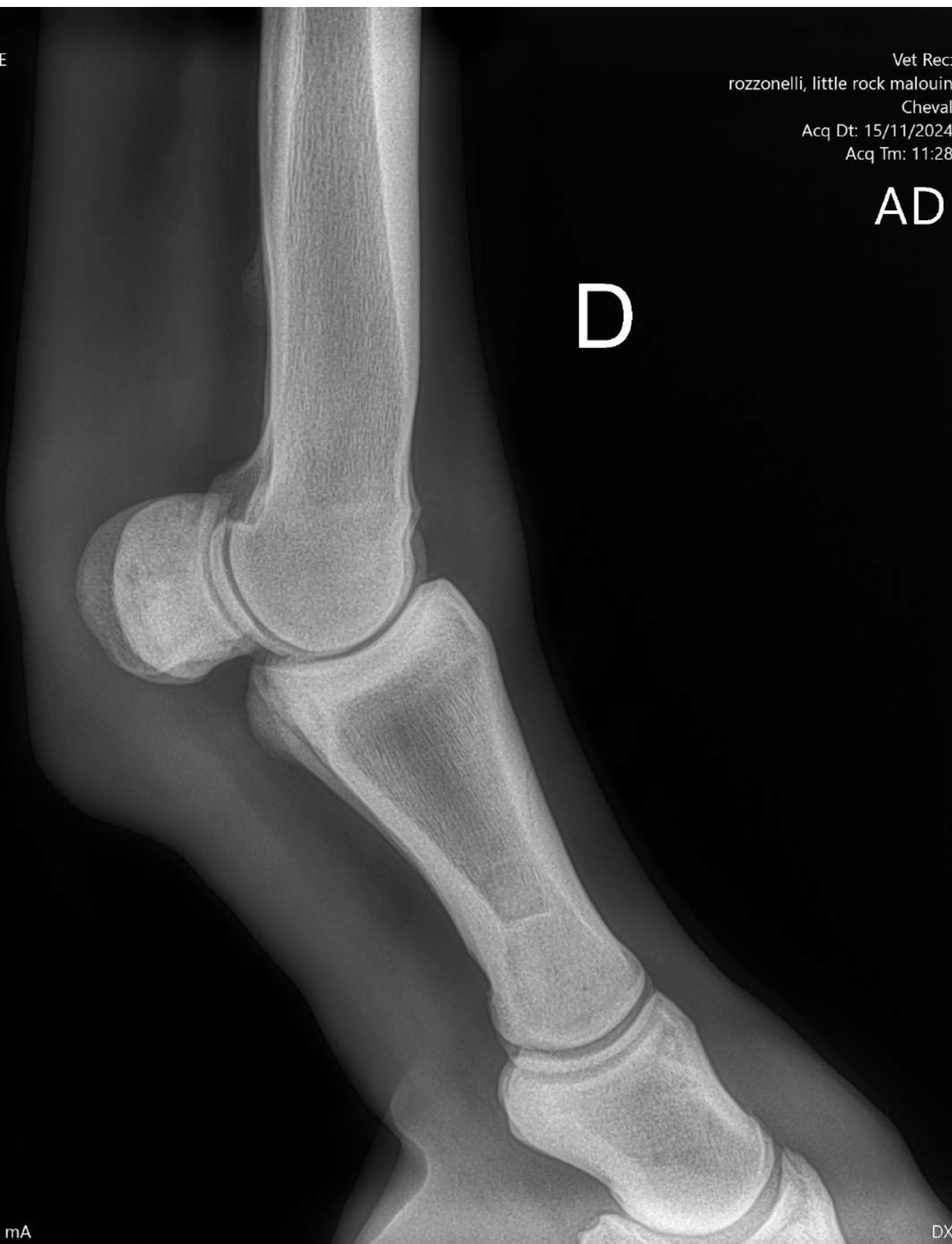

Clinique VETBRIERE
Img: 22
Anatomy: Boulet
View: DP
Lat: AD

Vet Rec:
rozzonelli, little rock malouin
Cheval
Acq Dt: 15/11/2024
Acq Tm: 11:29

AD

D

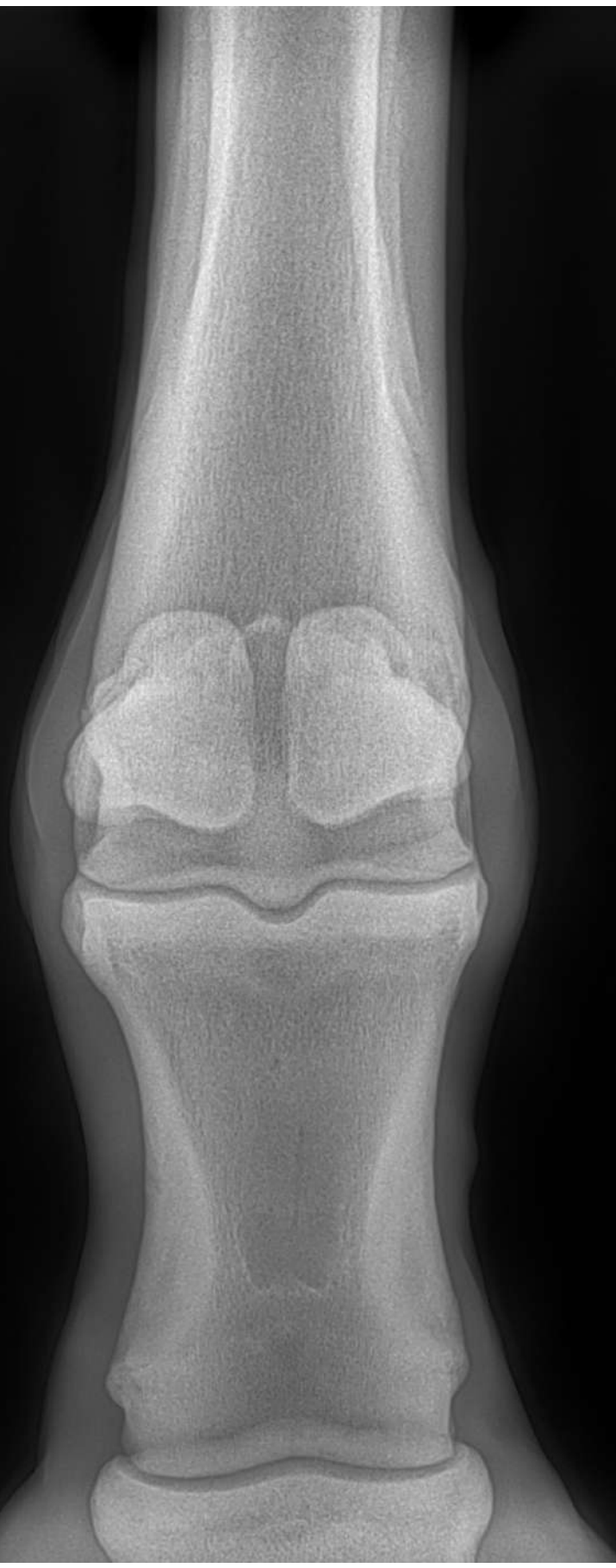

76 kVp 1,6 mAs 15 mA

DX