

Patient ID : 276094500545776
Diapezi Beerbaum, Ludger
Patient Name : Diapezi Beerbaum, Ludger
Birth: 05.07.2018
Sex : Weiblich

Series Description : Hufbein, vo. li. ap.
Tierarztpraxis Knut von Lützu
Series Date : 17.10.2024
Series Time : 16:59:16

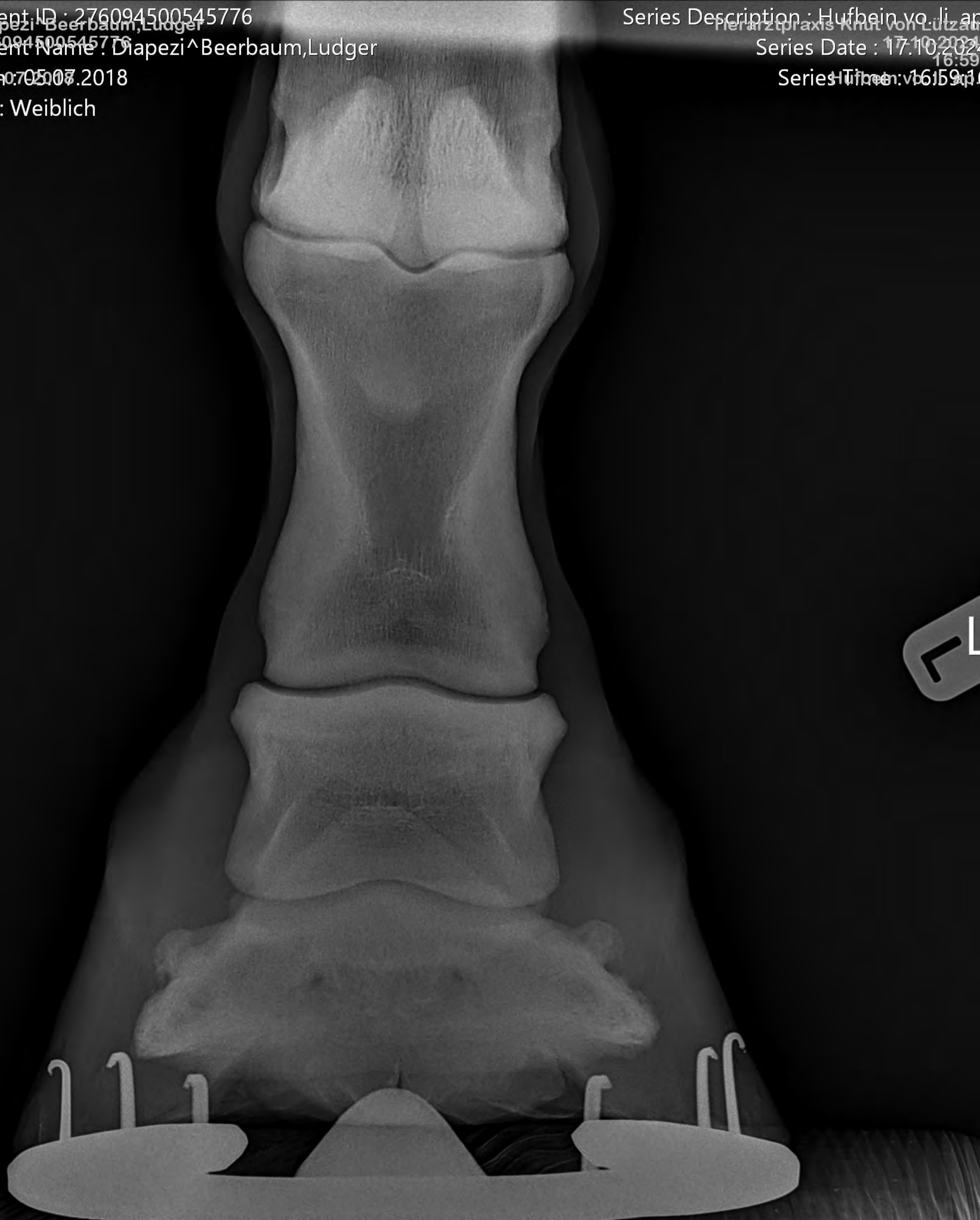

Patient ID : 276094500545776
Diapezi^Beerbaum,Ludger
276094500545776
Patient Name : Diapezi^Beerbaum,Ludger
F
Birth: 05.07.2018
Sex : Weiblich

Series Description : Hufbein von re. ap.
Tierarztpraxis Knut von Lützu
Series Date : 17.10.2024
17:00
Series Time : 16:59:29



R

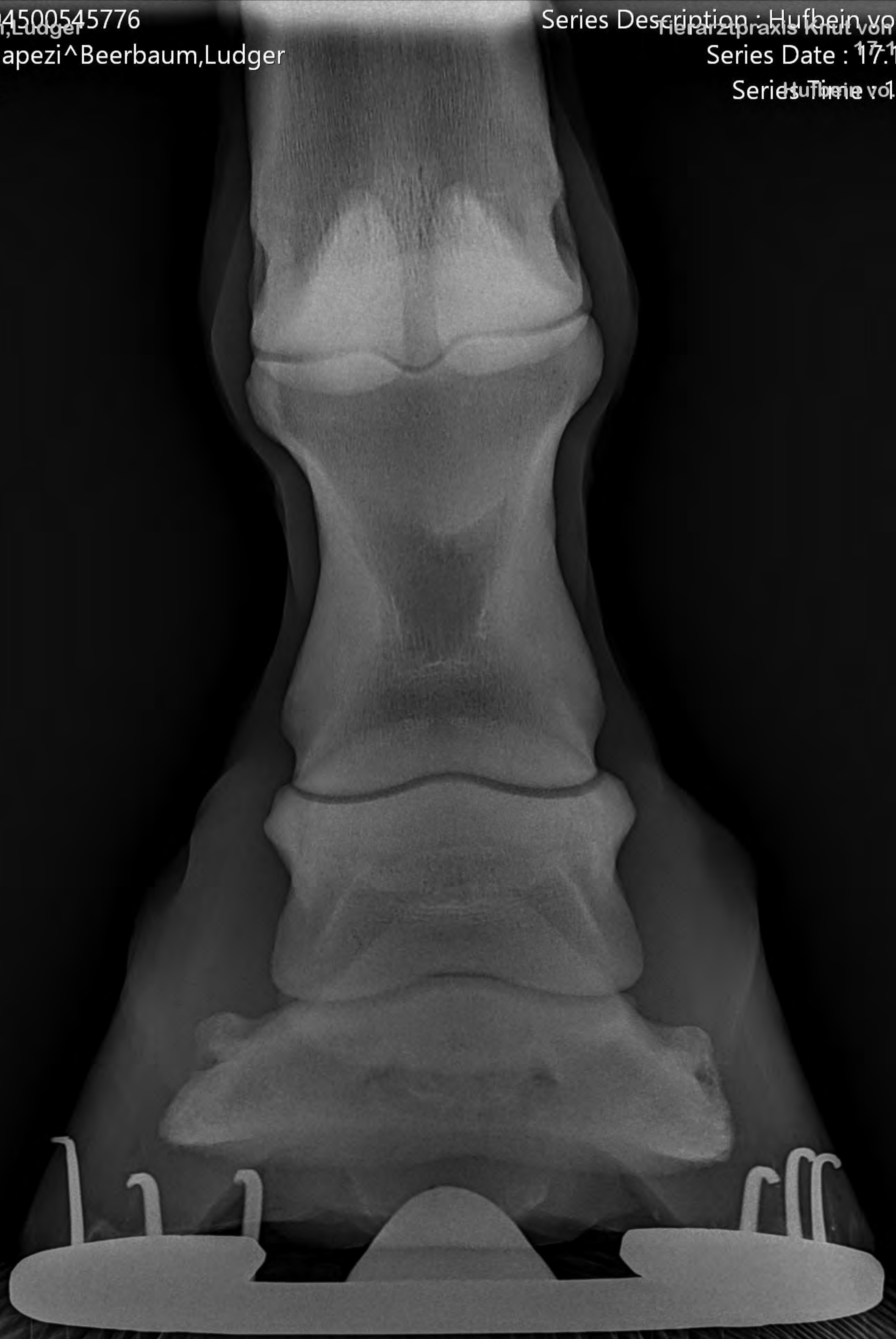

Institution Name : Tierarztpraxis Knut von Lützu

Patient ID : 276094500545776
Diapezi^Beerbaum,Ludger
276094500545776
Patient Name : Diapezi^Beerbaum,Ludger
Birth: 05.07.2018
Sex : Weiblich

Series Description : Hufbein vo.re lat. 90°
Tierarztpraxis Knut von Lützu
Series Date : 17.10.2024
17:00
Series Time : 17:00:22

R

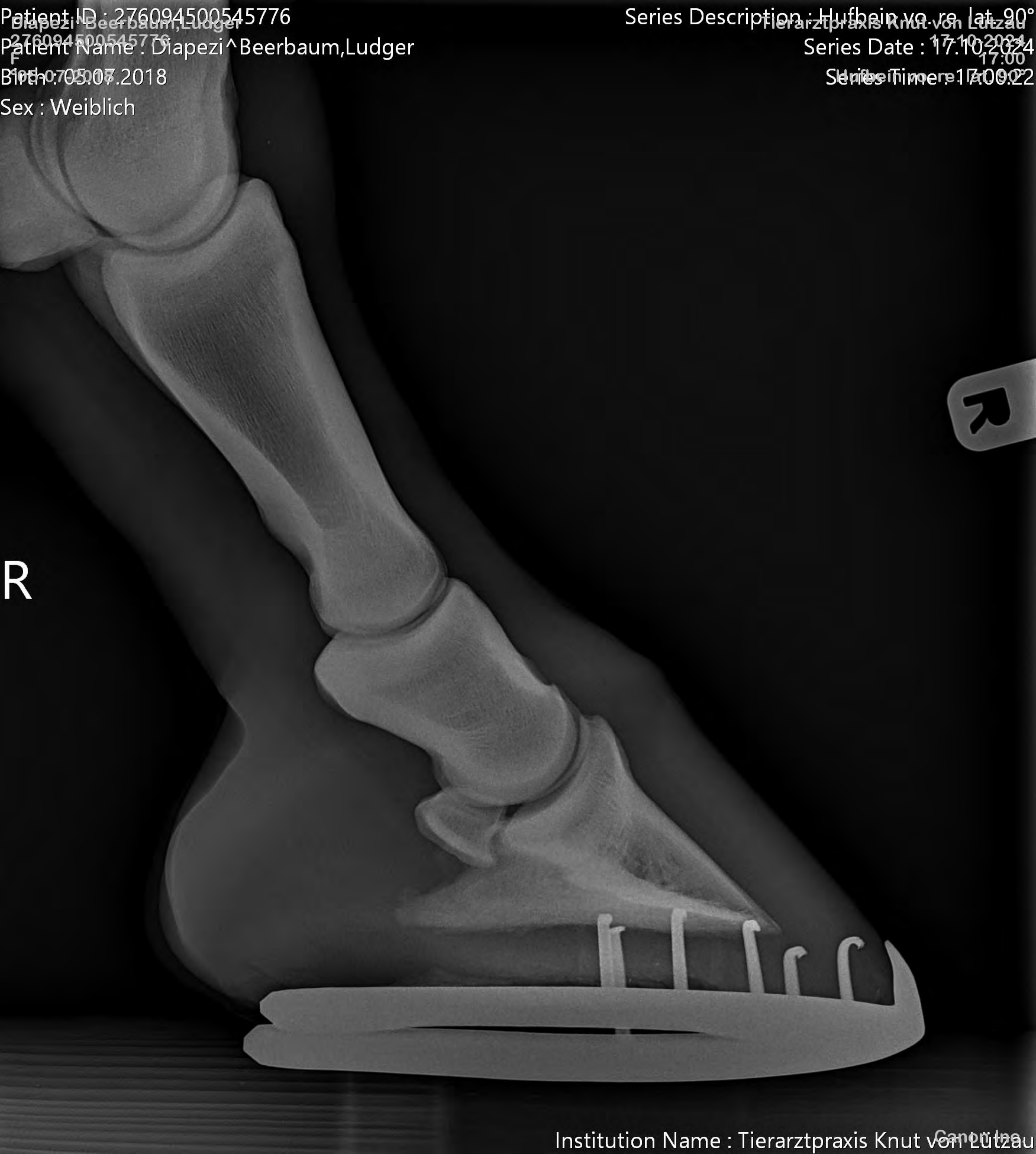

Patient ID : 276094500545776
Diapezi^Beerbaum,Ludger
276094500545776
Patient Name : Diapezi^Beerbaum,Ludger
Birth: 05.07.2018
Sex : Weiblich

Series Description : Fesselgelenk vo li lat_90°
Tierarztpraxis Knut von Lützu
Series Date : 17.10.2024
17:01
Series Time : 17:00:36

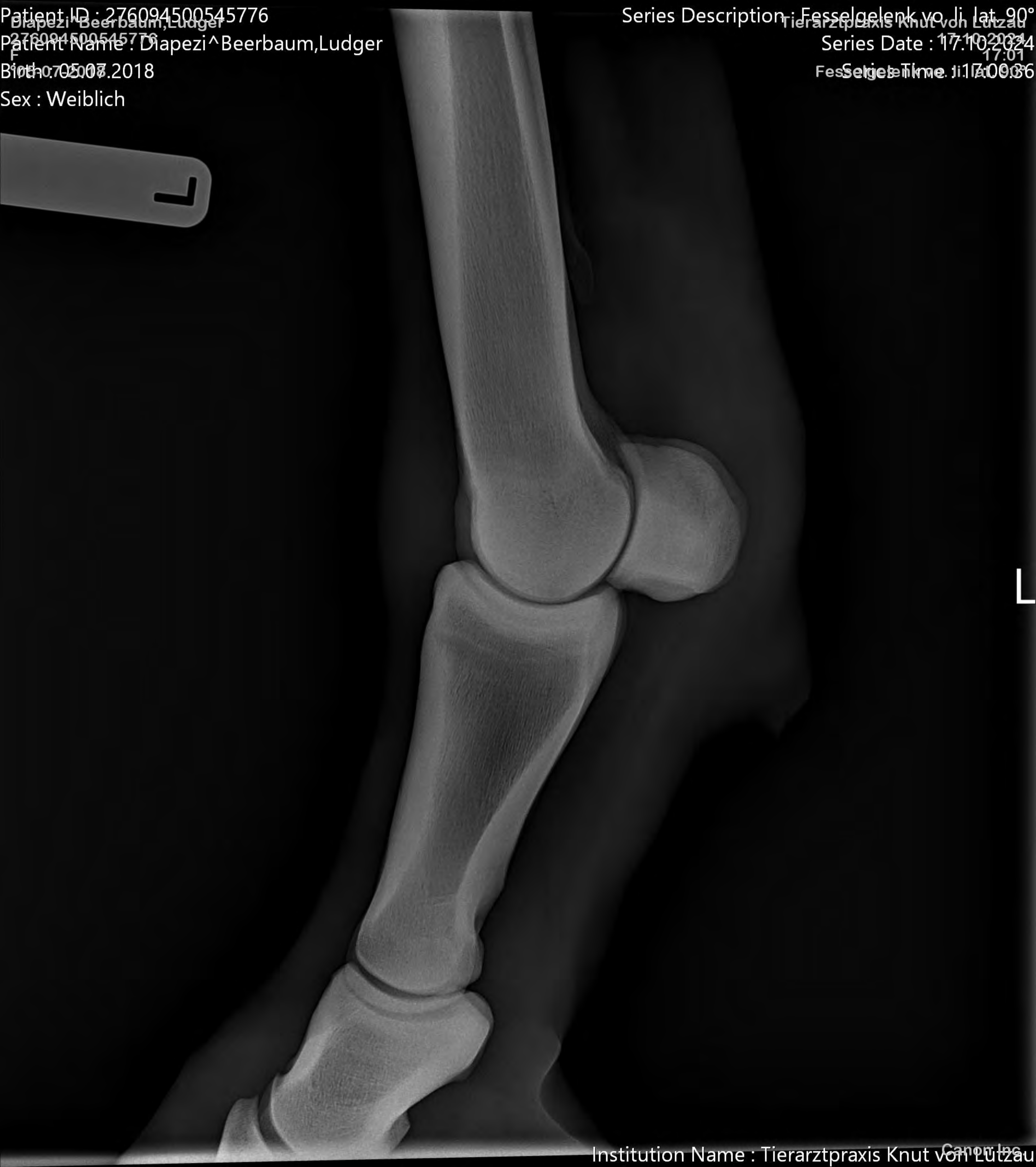

Patient ID : 276094500545776

Series Description : Fesselgelenk vo li ap_0°

Diapezi^Beerbaum
Patient Name : Diapezi^Beerbaum,Ludger

Tierarztpraxis Knut von Lützu

Series Date : 17.10.2024

Birth: 05.07.2018

Series Time: 17:01:51

Sex : Weiblich

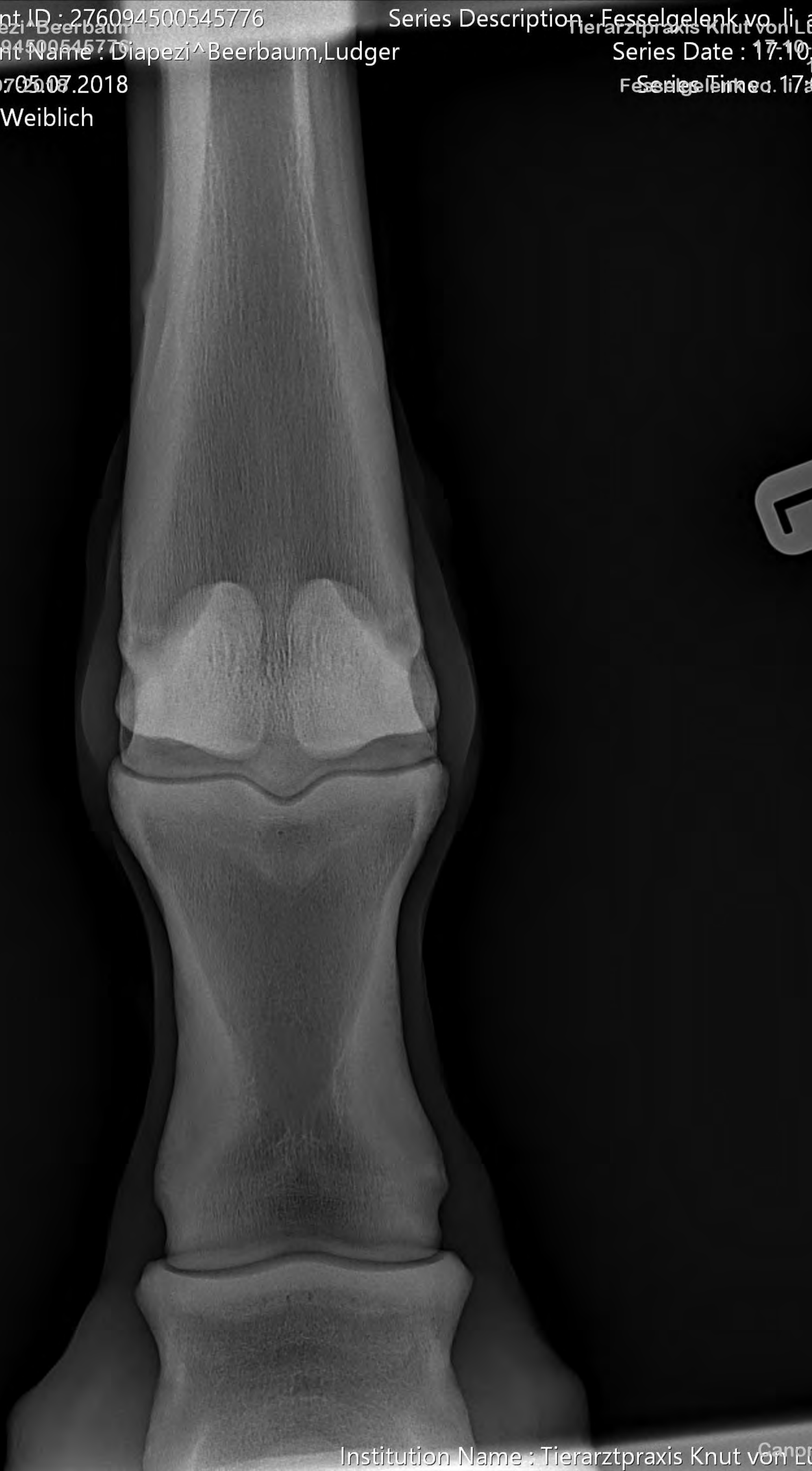

Patient ID : 276094500545776

Series Description : Fesselgelenk yo_re_ap_0°

Diapezi^Beerbaum,Ludger

Tierarztpraxis Knut von Lutzu

Patient Name : Diapezi^Beerbaum,Ludger

Series Date : 17:10:2024

Birth: 25.07.2018

17:02

Sex : Weiblich

Series Time : 17:02:09

R

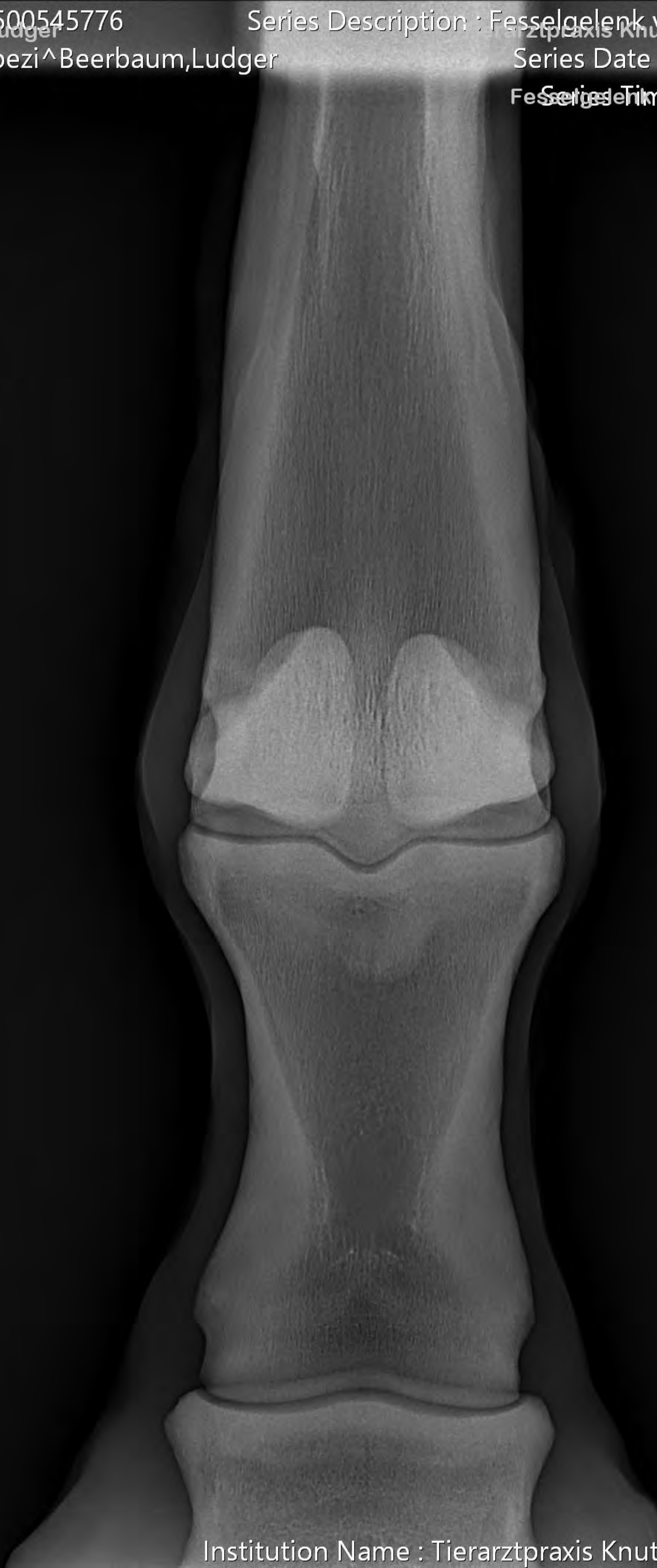

Patient ID : 276094500545776
Diapezi^Beerbaum,Ludger
Patient Name : Diapezi^Beerbaum,Ludger
Birth: 05.07.2018
Sex : Weiblich

Series Description : Fesselgelenk vo. re. lat. 90°
Tierarztpraxis Knut von Lützu
Series Date : 17.10.2024
17:03
Fesselgelenk Serie: 17:03:44

R



Institution Name : Tierarztpraxis Knut von Lützu

Patient ID : 276094500545776
Diapezi ^ Beerbaum, Ludger
Patient Name : Diapezi ^ Beerbaum, Ludger
Birth: 05.07.2018
Sex : Weiblich

Series Description : Fesselgelenk hi. li. ap. 0°
Tierarztpraxis Knut von Lützu
Series Date : 17.10.2024
Series Time : 17:04:03

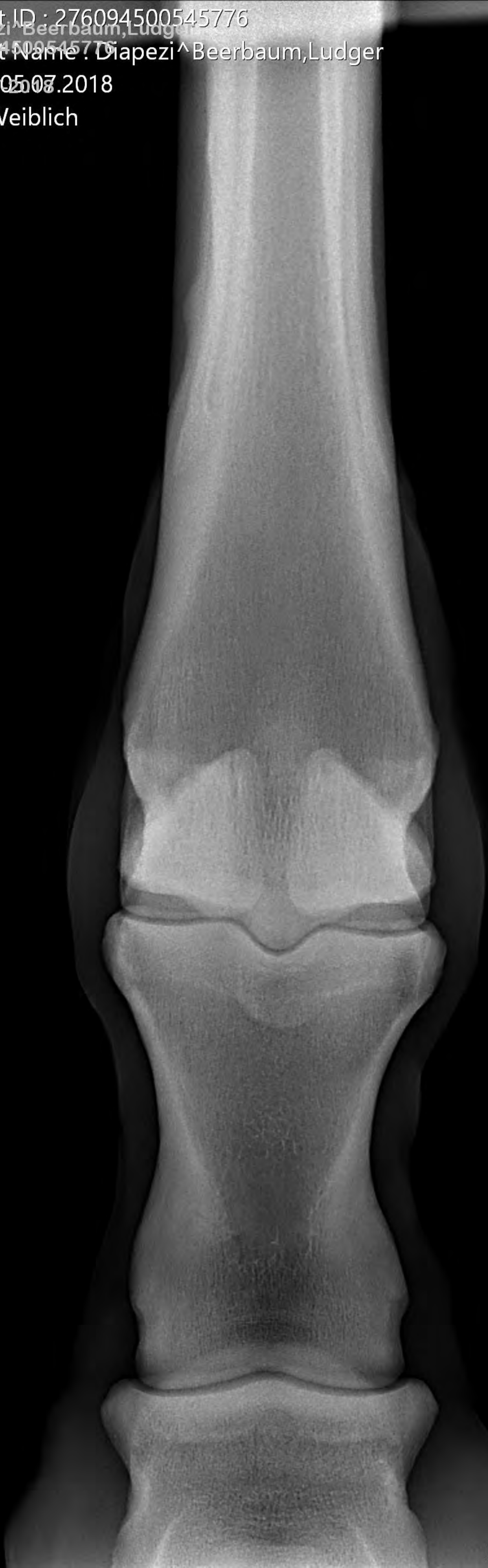

Patient ID : 276094500545776

Diapezi^Beerbaum,Ludger

Patient Name : Diapezi^Beerbaum,Ludger

Birth: 05.07.2018

Sex: Weiblich

Series Description : Fesselgelenk hi, li, lat, 90°

Tierarztpraxis Knut von Lützu

Series Date : 17.10.2024

17:05

Series Time : 17.10.2024

Fesselgelenk

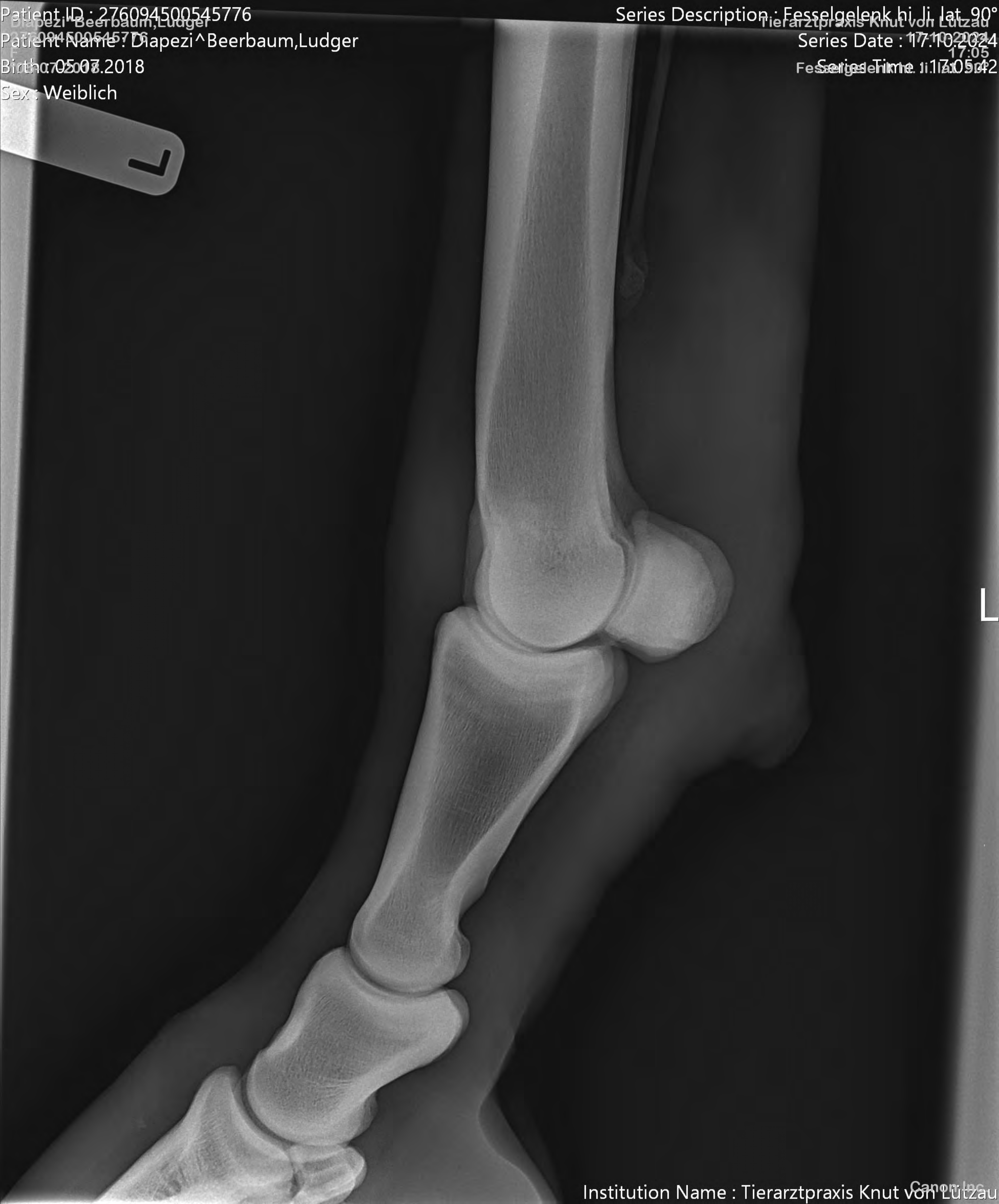

Patient ID : 276094500545776

Series Description : Tarsus li, ap, 0°

Diapezi^Beerbaum,Ludger

Tierarztpraxis Knut von Lutzau

Patient Name : Diapezi^Beerbaum,Ludger

Series Date : 17:10:2024

Birth : 05.07.2018

Series Time : 17:06:03

Sex : Weiblich

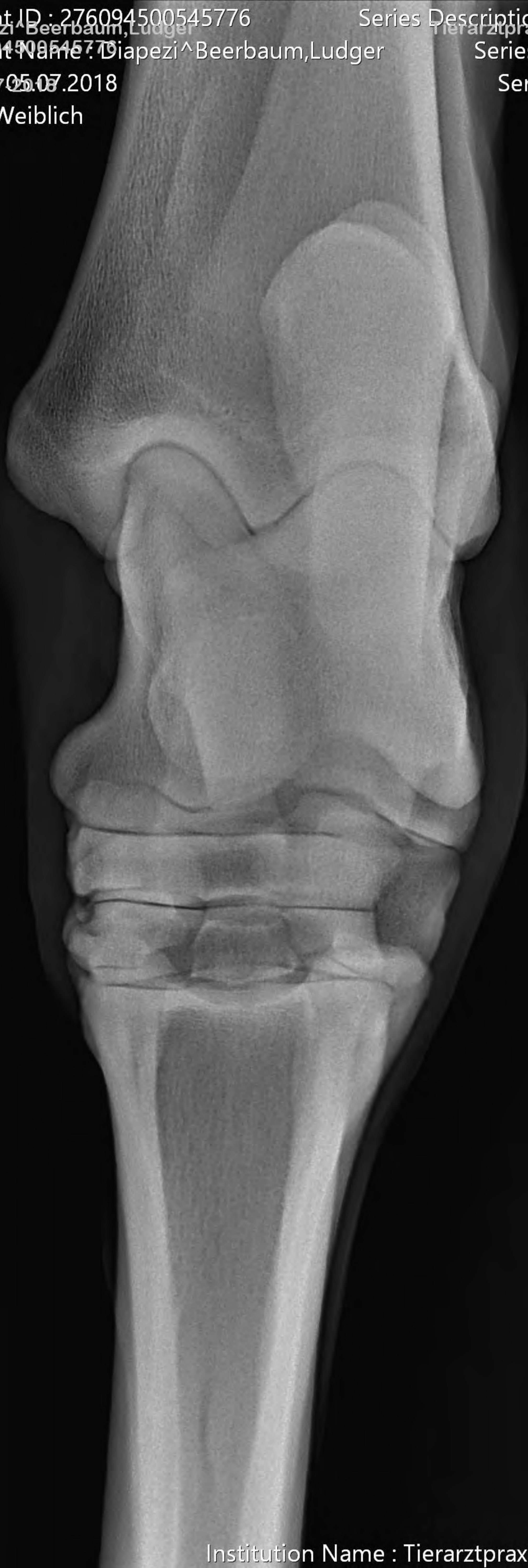

Patient ID : 276094500545776
Diapezi^Beerbaum^Ludger
Patient Name : Diapezi^Beerbaum,Ludger
F
Birth: 05.07.2018
Sex : Weiblich

Series Description : Tarsus li. 135°
Tierarztpraxis Knut von Lützu
Series Date : 17.10.2024
17:08
Series Time : 17:08:31

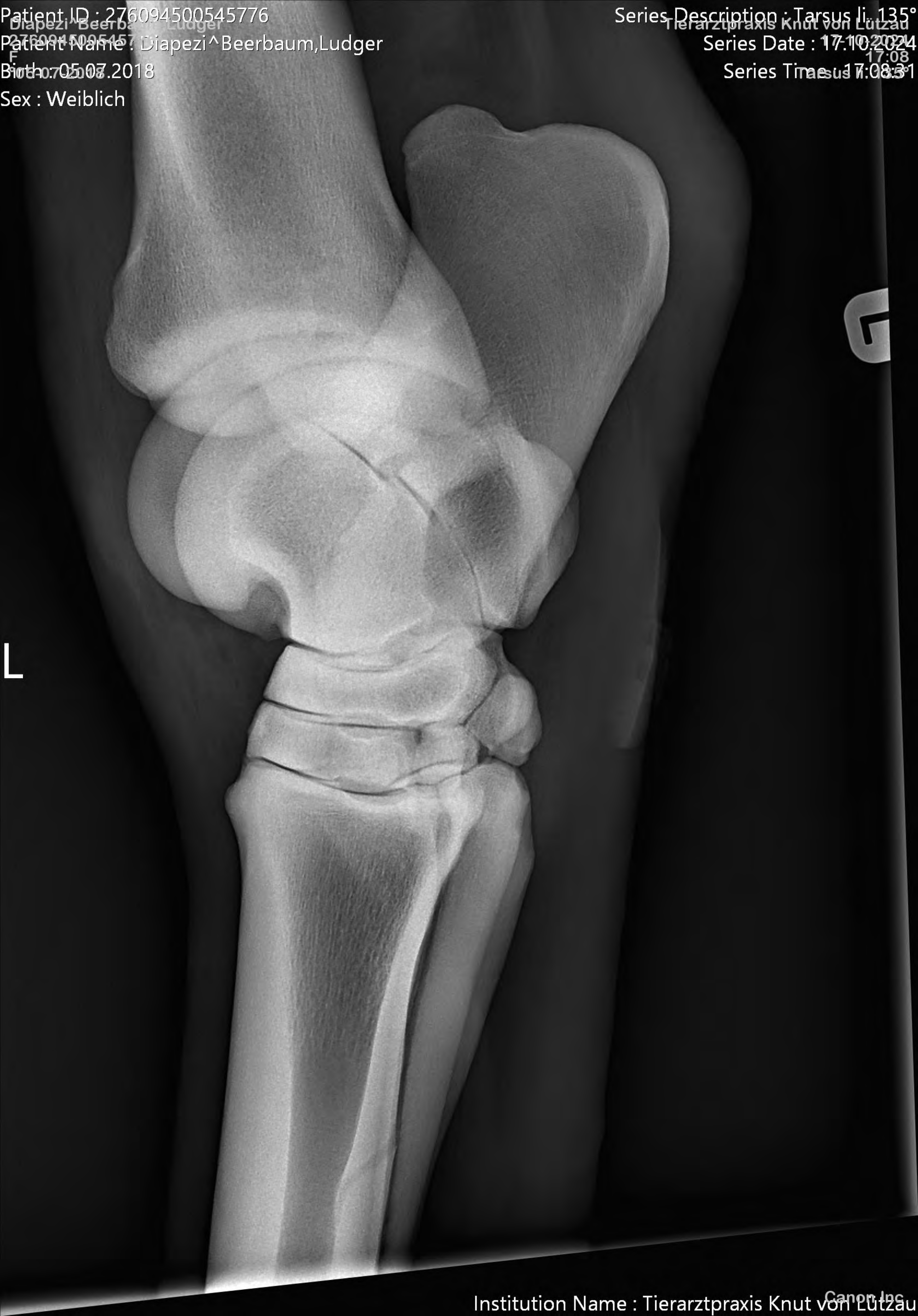

Patient ID : 276094500545776

Patient Name : Diapezi^Beerbaum,Ludger

Birth: 05.07.2018

Sex : Weiblich

Series Description : Knie li. lat. 90°

Series Date : 17.10.2024

Series Time : 17:10:45

L

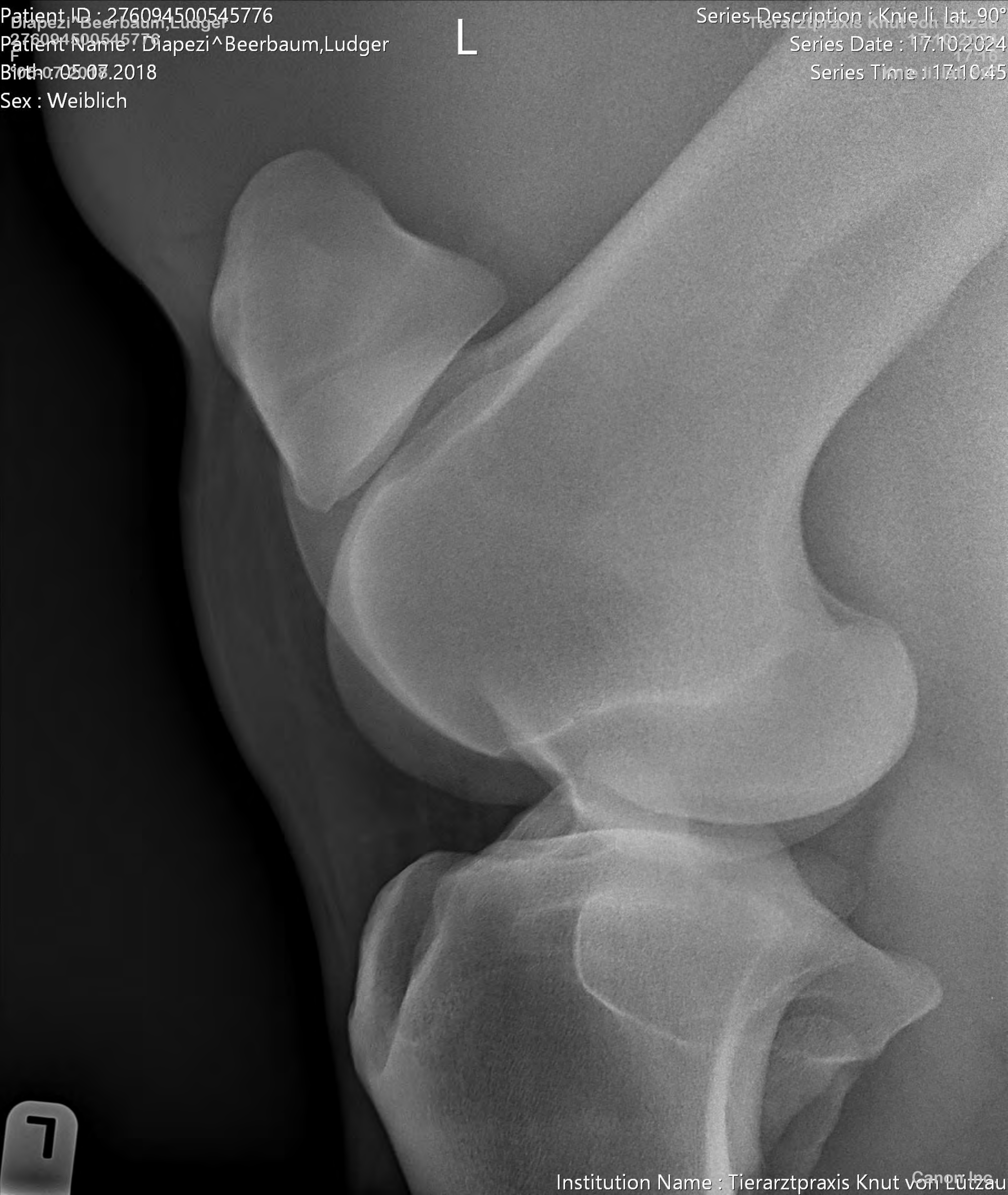

Patient ID : 276094500545776

Series Description : Knie li, pa, 180°

Patient Name : Diapezi^Beerbaum,Ludger

Series Date : 17.10.2024

Birth: 05.07.2018

Series Time: 17:16:47

Sex : Weiblich

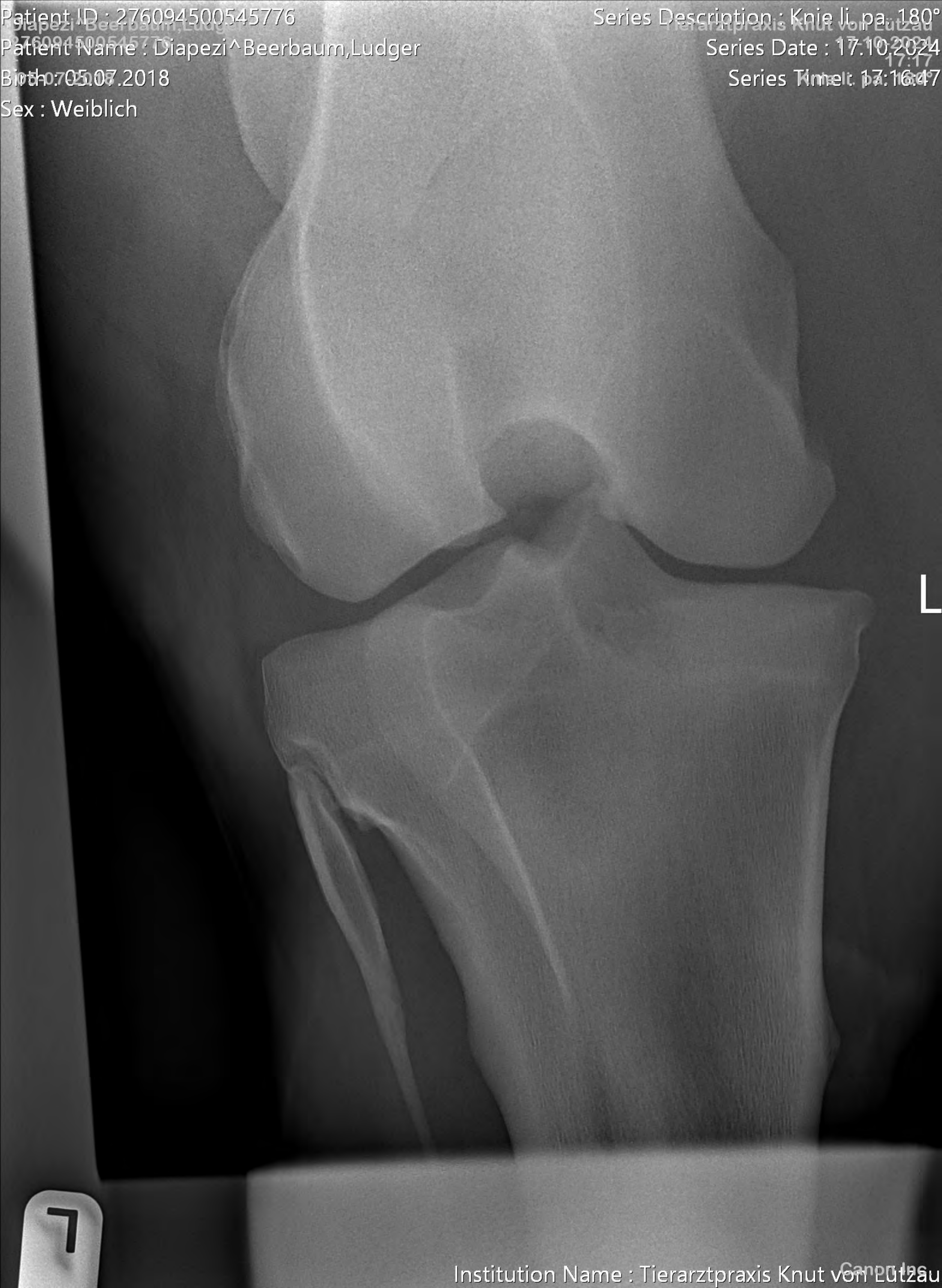

Institution Name : Tierarztpraxis Knut von Lützu

Patient ID : 276094500545776

Diapezi^Beerbaum,Ludger

Patient Name : Diapezi^Beerbaum,Ludger

Birth: 05.07.2018

Sex : Weiblich

Series Description : Knie re. pa. 180°

Series Date : 17.10.2024

Series Time : 17:17:06

R

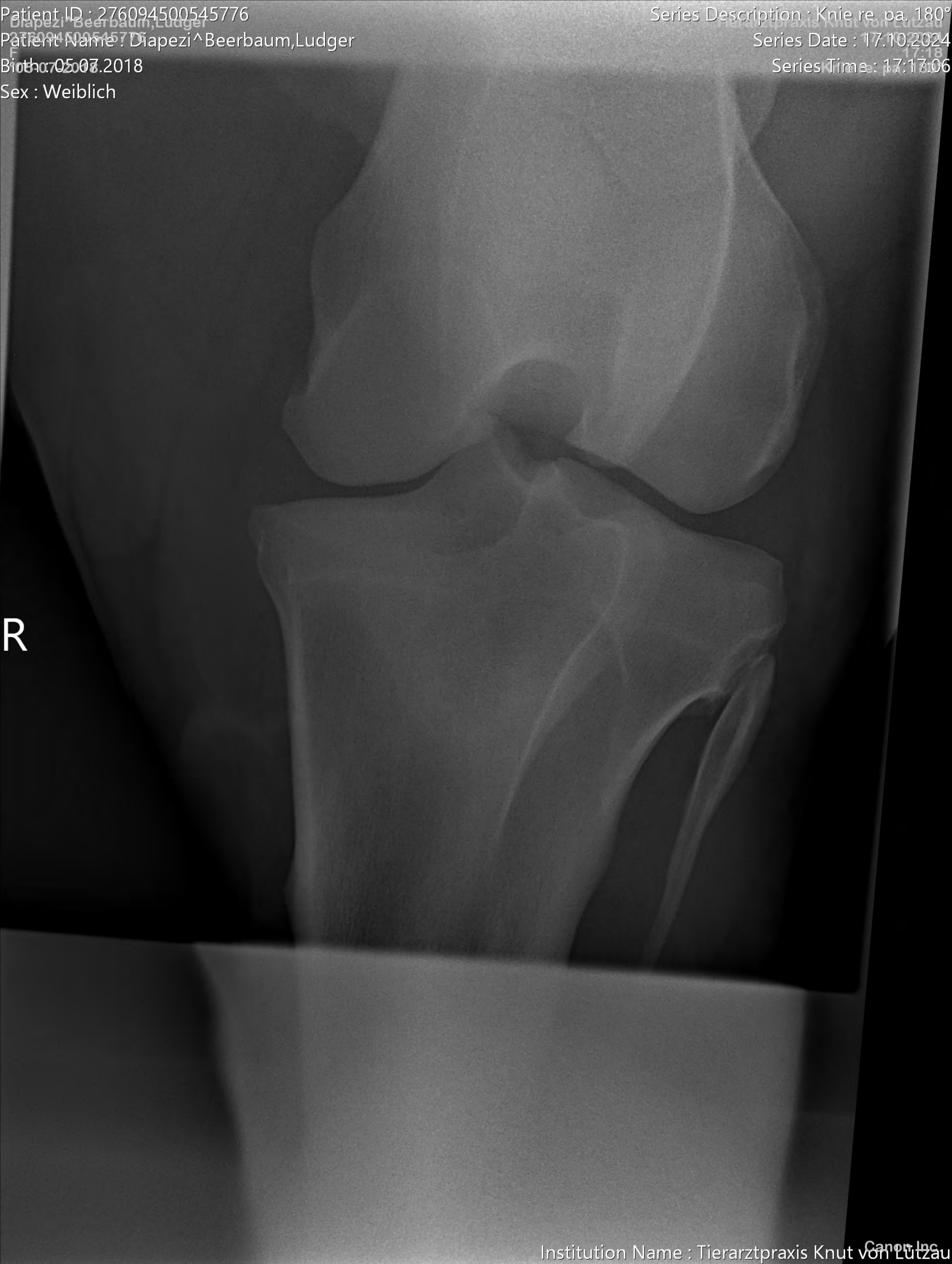

Patient ID : 276094500545776

Patient Name : Diapezi^Beerbaum,Ludger

Birth: 05.07.2018

Sex : Weiblich

Series Description : Knie re. lat. 90°

Series Date : 17.10.2024

Series Time : 17:18:14

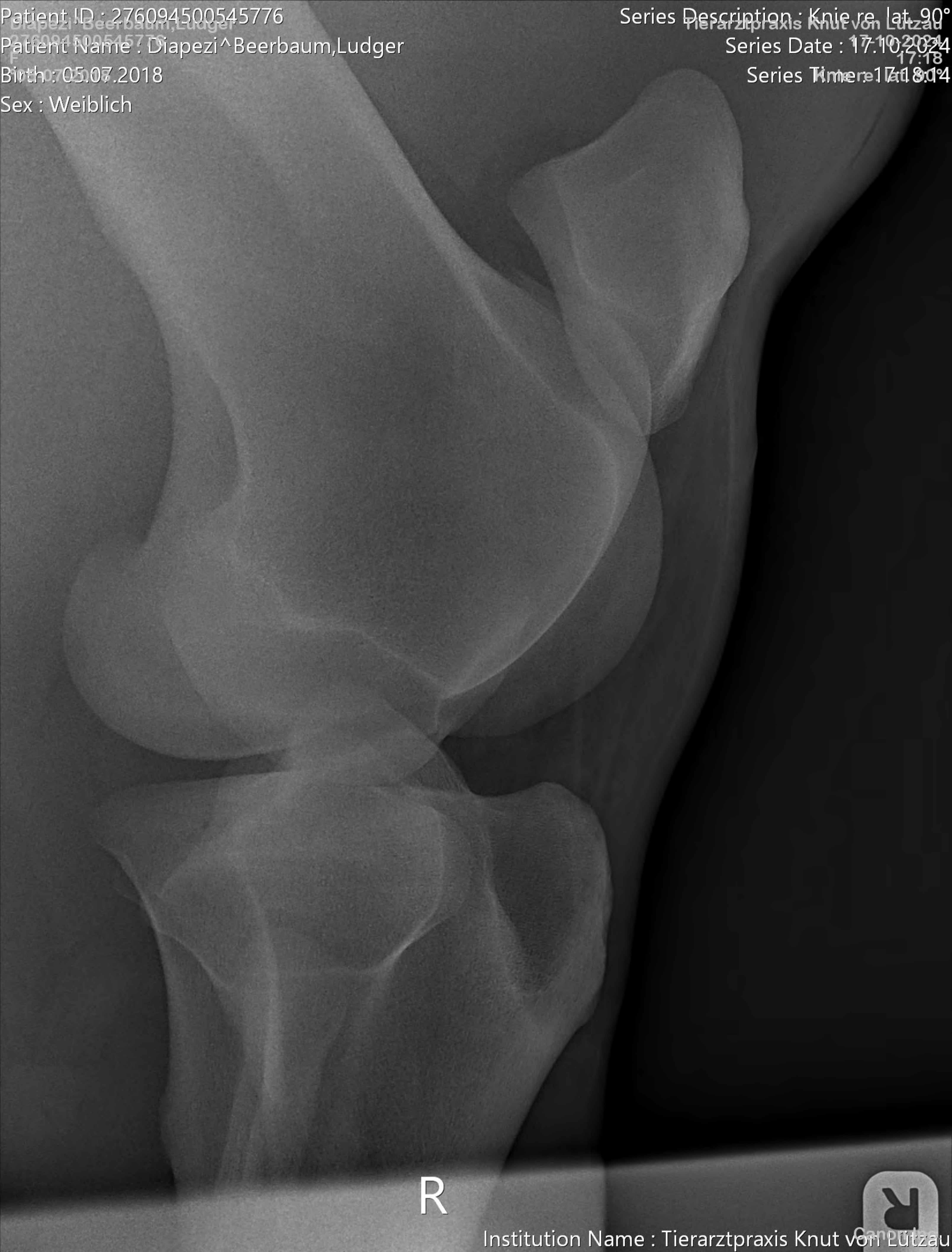

R



Institution Name : Tierarztpraxis Knut von Lützu

Patient ID : 276094500545776

Diapezi^Beerbaum,Ludger

Patient Name : Diapezi^Beerbaum,Ludger

Birth: 05.07.2018

Sex : Weiblich

Series Description : Tarsus re. ap. 0°

Tierarztpraxis Knut von Lützu

Series Date : 17.10.2024

Series Time : 17:18:27

R

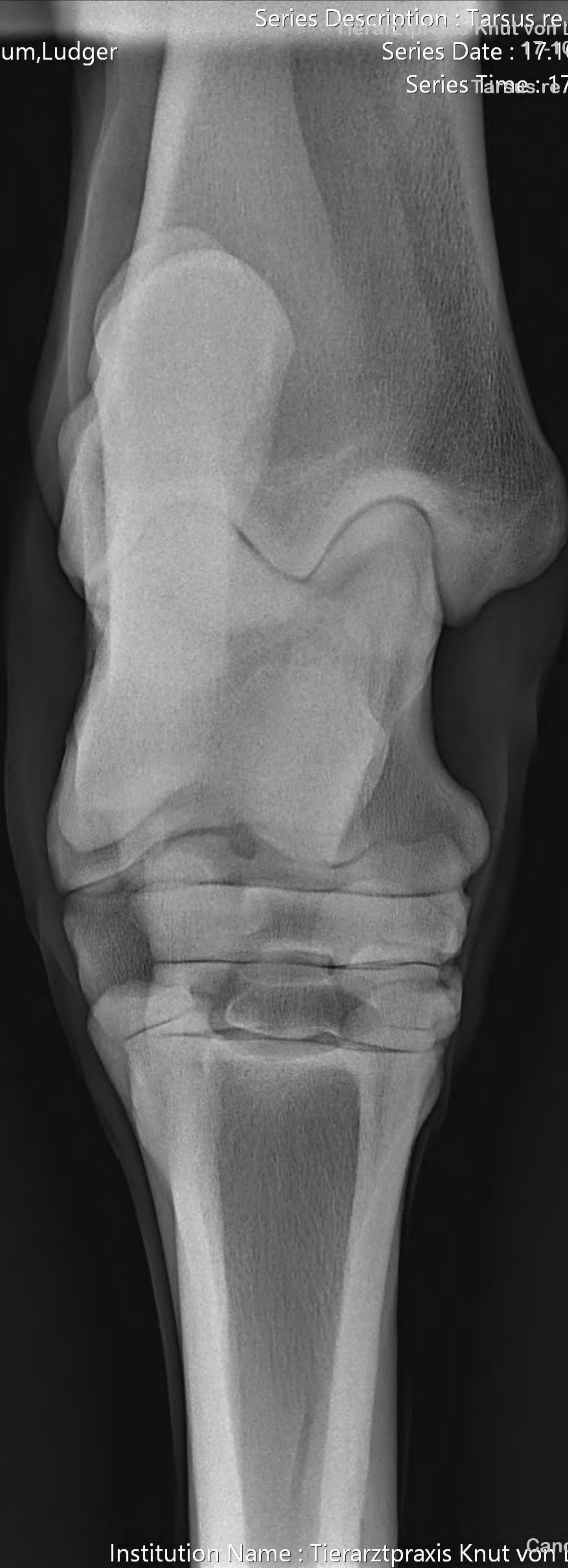

Patient ID : 276094500545776
Diapezi^Beerbaum,Ludger
Patient Name : Diapezi^Beerbaum,Ludger
Birth: 05.07.2018
Sex : Weiblich

Series Description : Tarsus.re. 135°
Tierarztpraxis Knut von Lützu
Series Date : 17.10.2024
Series Time : 17:19:13

R
R

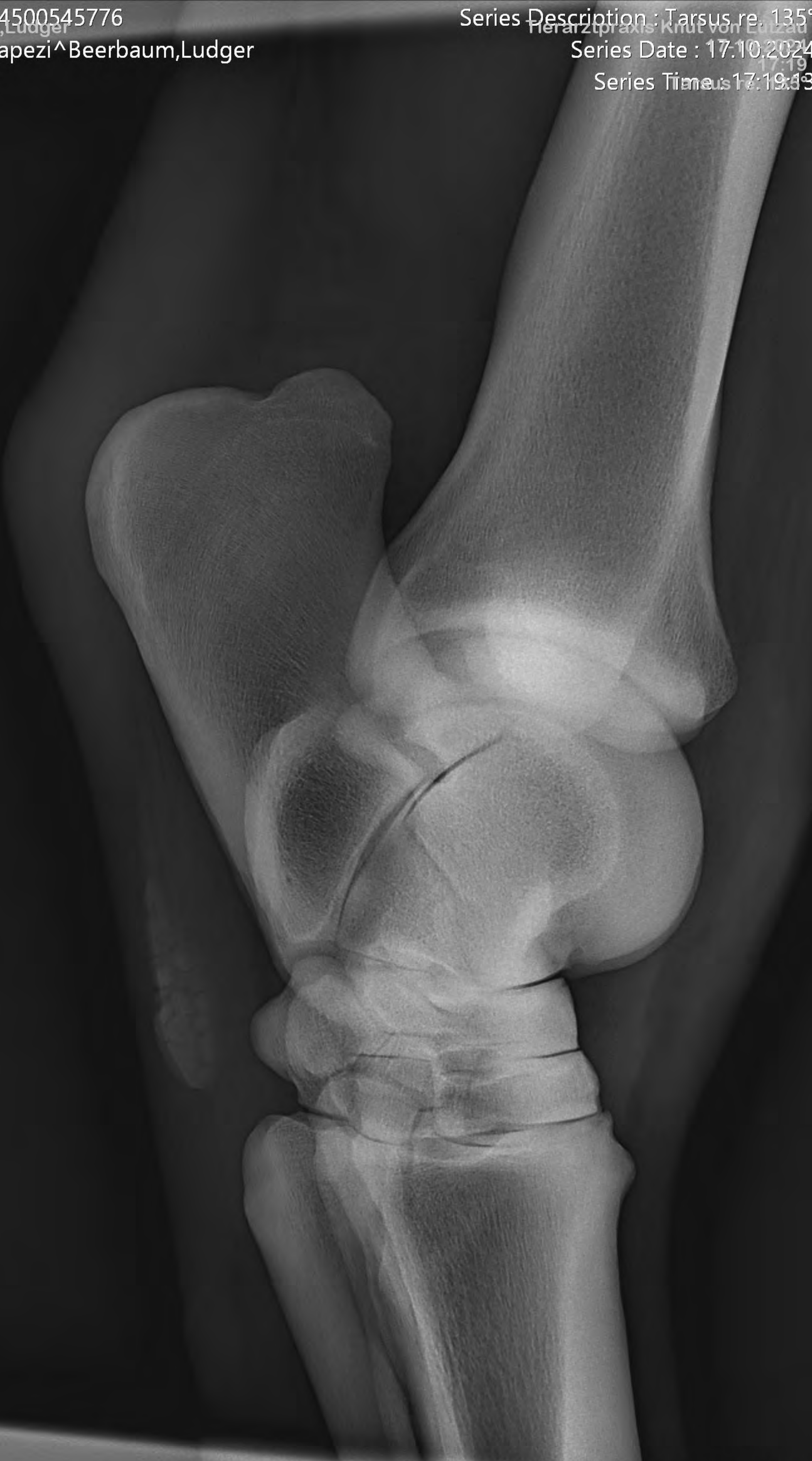

Patient ID : 276094500545776

Diapezi Beerbaum, Ludger
Patient Name : Diapezi Beerbaum, Ludger

Birth: 05.07.2018

Sex : Weiblich

Series Description : Fesselgelenk, hi, re, ap, 0°

Tierarztpraxis Knut von Lützu
Series Date : 17.10.2024

17:20
Series Time : 17.10.24



R

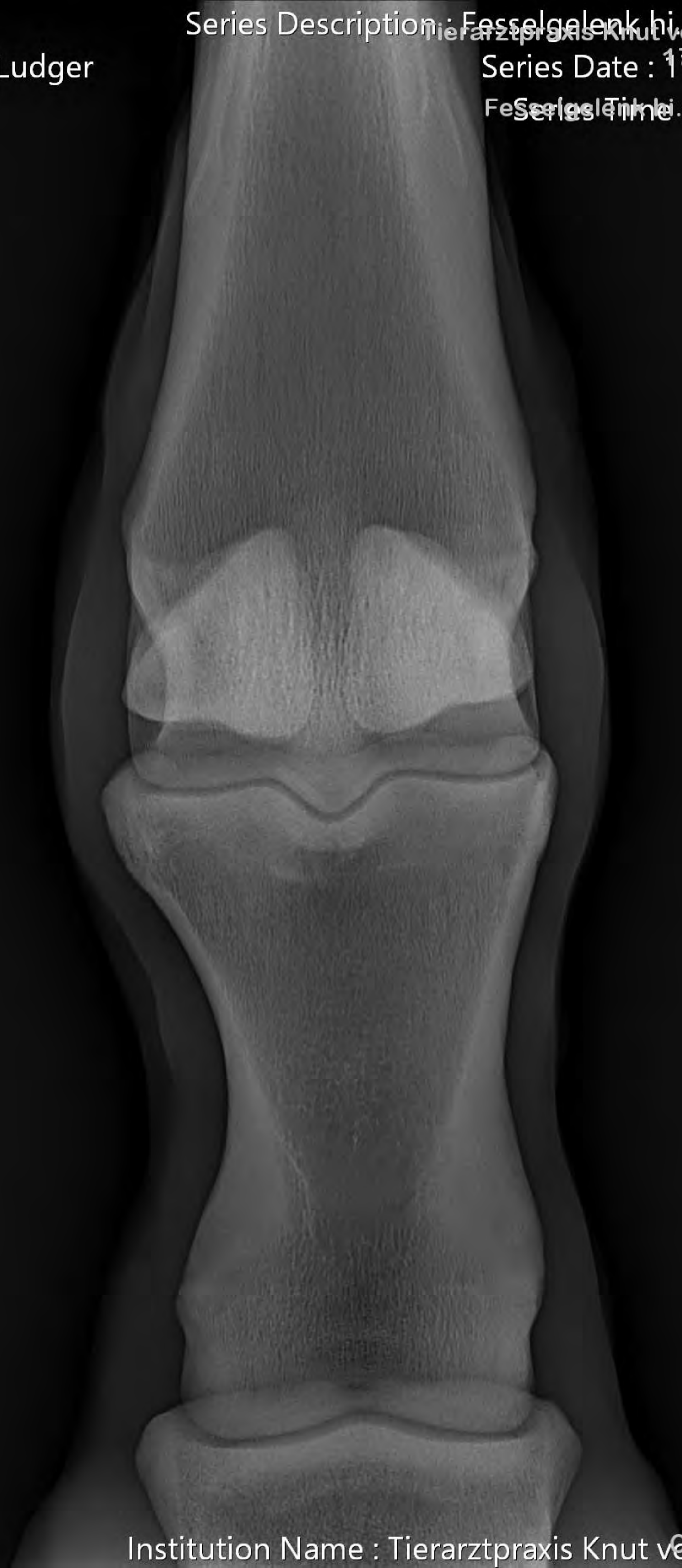

Institution Name : Tierarztpraxis Knut von Lützu

Patient ID : 276094500545776

Patient Name : Diapezi^Beerbaum,Ludger

Birth: 05.07.2018

Sex : Weiblich

Series Description : Fesselgelenk hi. re. lat. 90°

Tierarztpraxis Knut von Lützu

Series Date : 17.10.2024

Series Time : 17:20

Fesselgelenk hi. re. 17.10.2024

R

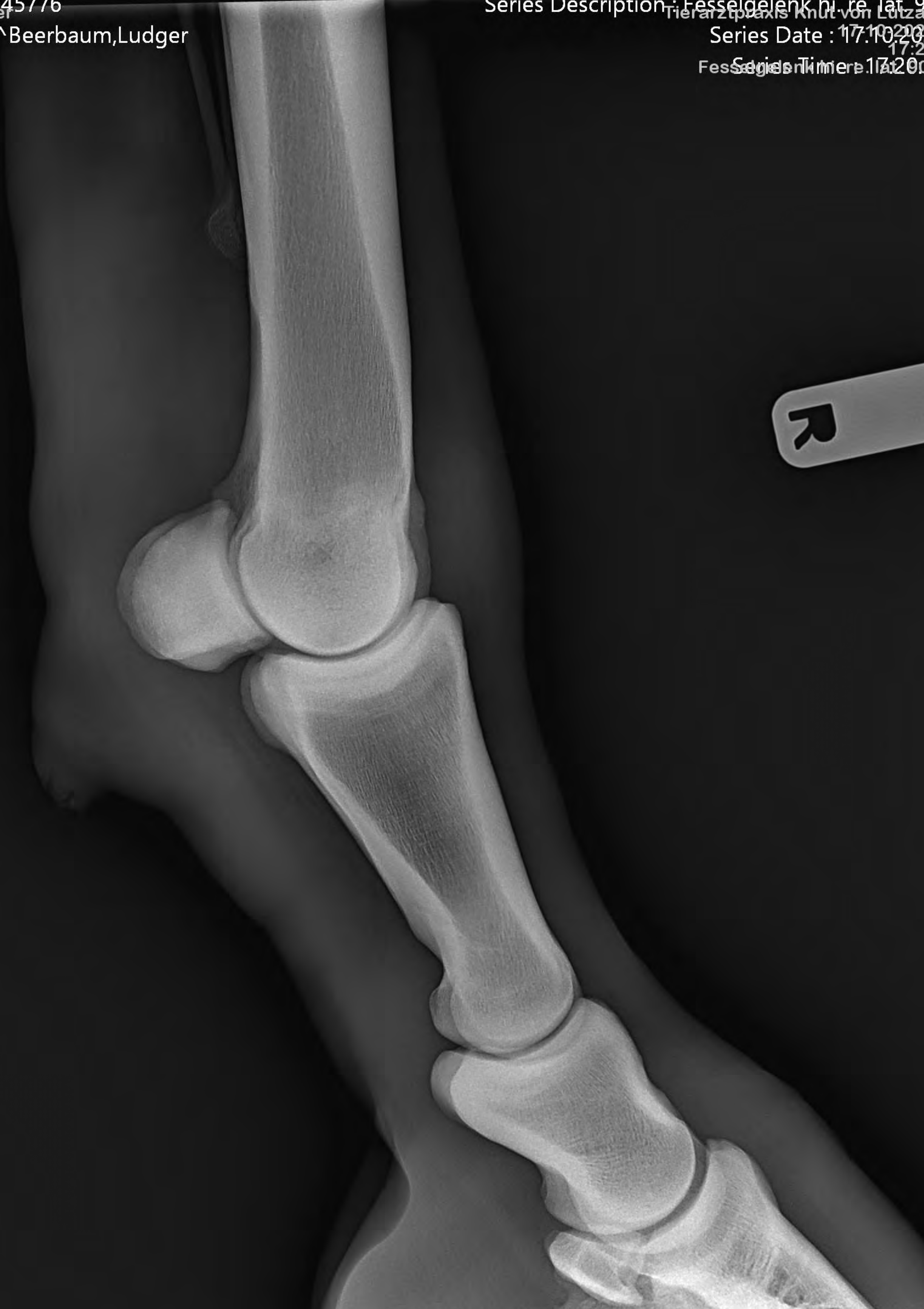

Institution Name : Tierarztpraxis Knut von Lützu

Patient ID : 276094500545776

Patient Name : Diapezi^Beerbaum,Ludger

Birth : 05.07.2018

Sex : Weiblich

Series Description : Dorrafortsätze, Widerrist

Series Date : 17.10.2024

Series Time : 17:20:43



Institution Name : Tierarztpraxis Knut von Lützu

Patient ID: 276094500545776

276094500545776

Patient Name : Diapezi^Beerbaum,Ludger

Birth : 05.07.2018

Sex : Weiblich

Series Description: Dornfortsätze Sattellage

Series Date : 17.10.2024

Series Time : 17:21:30

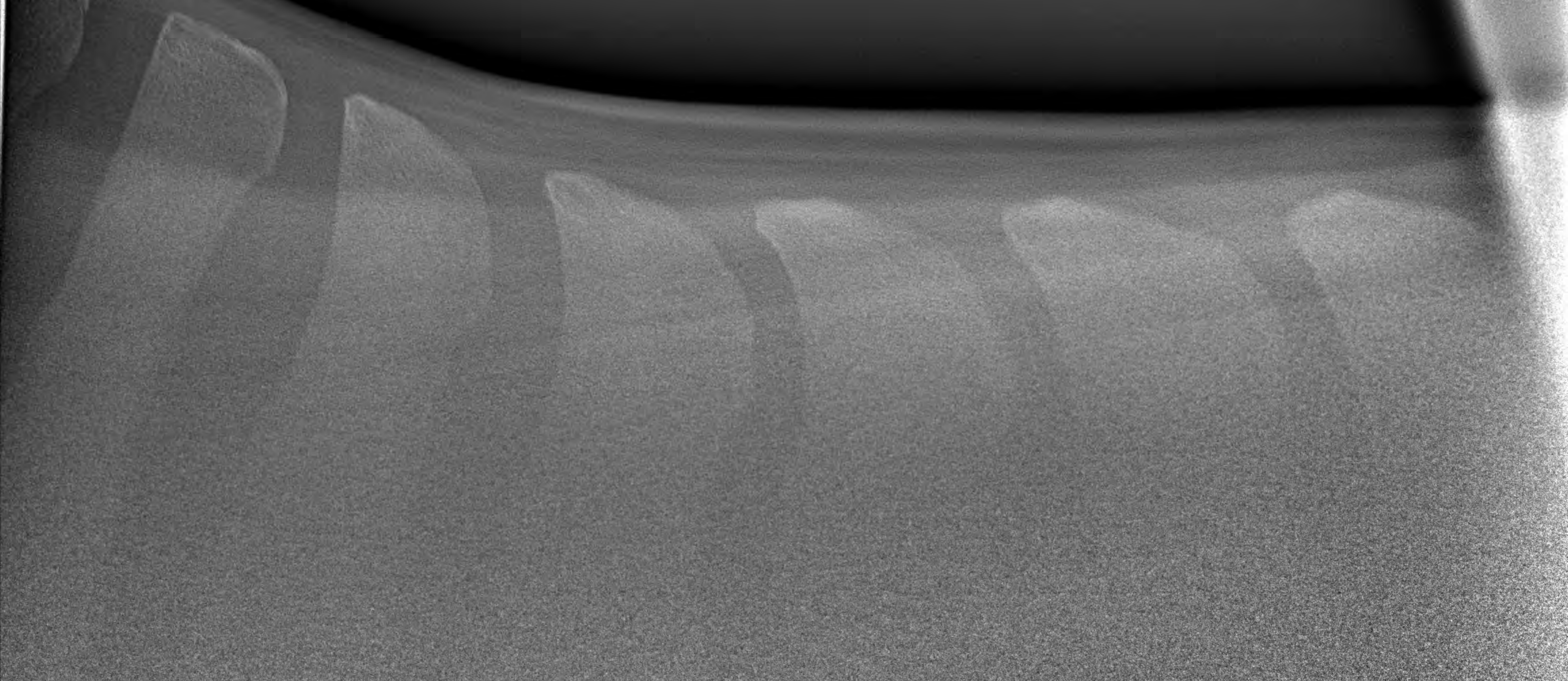

Institution Name : Tierarztpraxis Knut von Lützu

Patient ID: 276094500545776

Patient Name: Diapezi^Beerbaum,Ludger

Birth: 05.07.2018

Sex: Weiblich

Series Description: Dornfortsätze LWS

Series Date: 17.10.2024

Series Time: 17:21:42

Institution Name: Tierarztpraxis Knut von Lützu

Patient ID : 276094500545776

Patient Name : Diapezi^Beerbaum,Ludger

Birth : 05.07.2018

Sex : Weiblich

Series Description : HWS caud.

Series Date : 17.10.2024

Series Time : 17:21:51

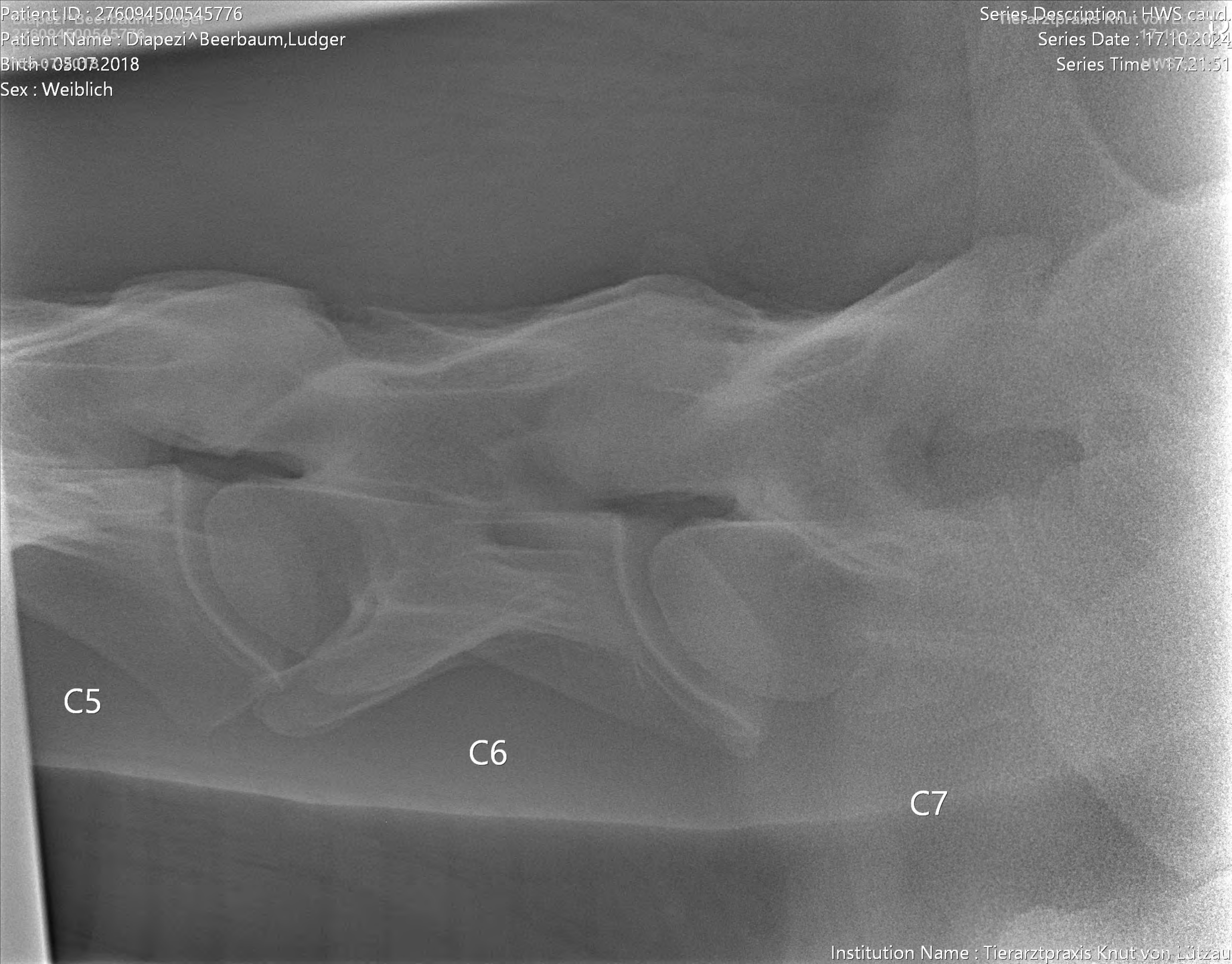

C5

C6

C7

Patient ID : 276094500545776

Patient Name : Diapezi^Beerbaum,Ludger

Birth : 05.07.2018

Sex : Weiblich

Series Description : HWS caud.

Series Date : 17.10.2024

Series Time : 17:23:04



C4

C5

Patient ID : 276094500545776
Diapezi^Beerbaum,Ludger
276094500545776
Patient Name : Diapezi^Beerbaum,Ludger
F
Birth : 05.07.2018
Sex : Weiblich

Series Description : HWS.med.
Tierarztpraxis Knut von Lützu
Series Date : 17.10.2024
17:25
Series Time : 17:23:17

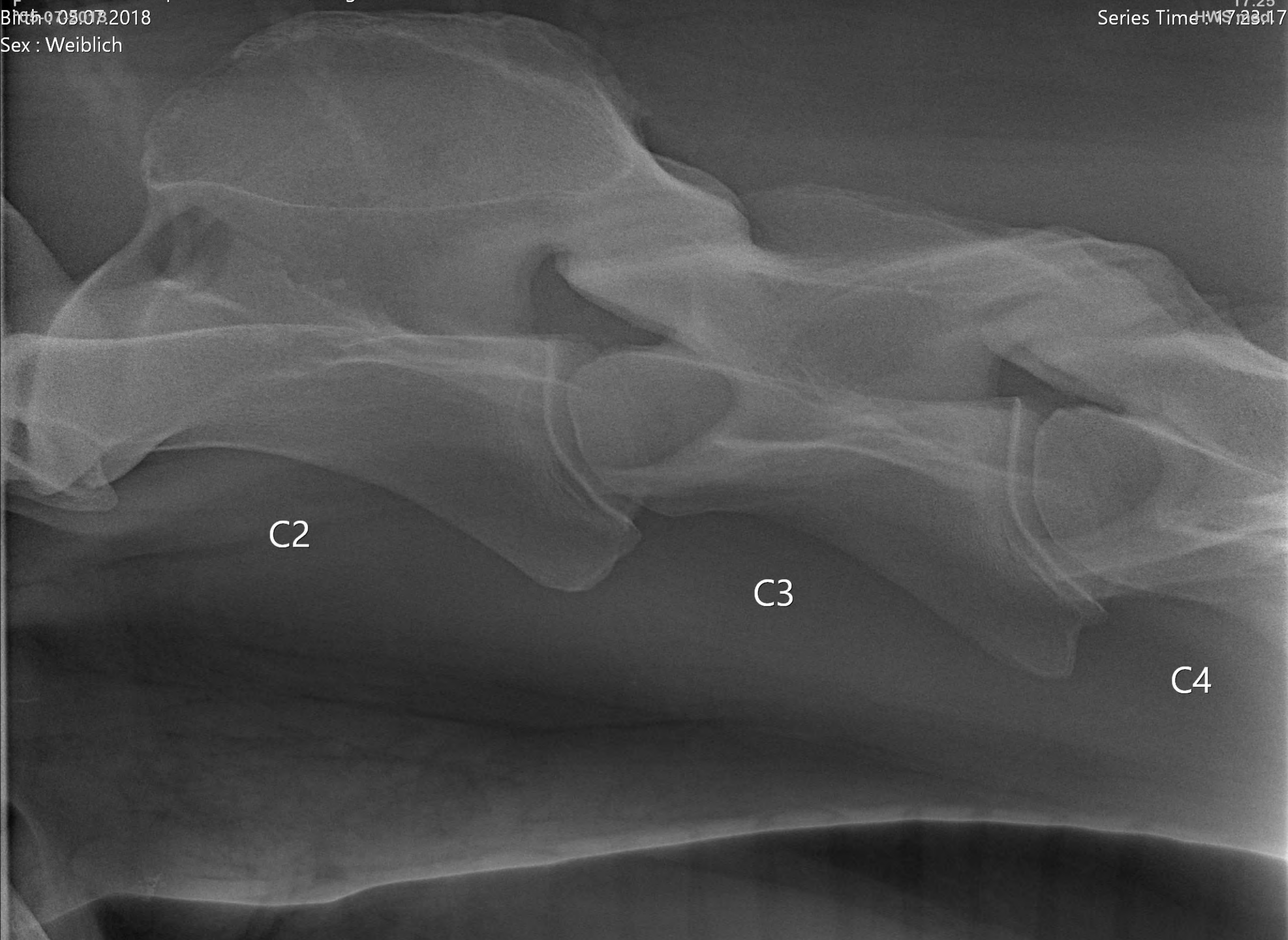

Patient ID: 276094500545776
Diapezi^Beerbaum,Ludger
276094500545776
Patient Name : Diapezi^Beerbaum,Ludger
Birth: 05.07.2018
Sex : Weiblich

Series Description: HWS cran.
Series Date : 17.10.2024
Series Time : 17:25:53

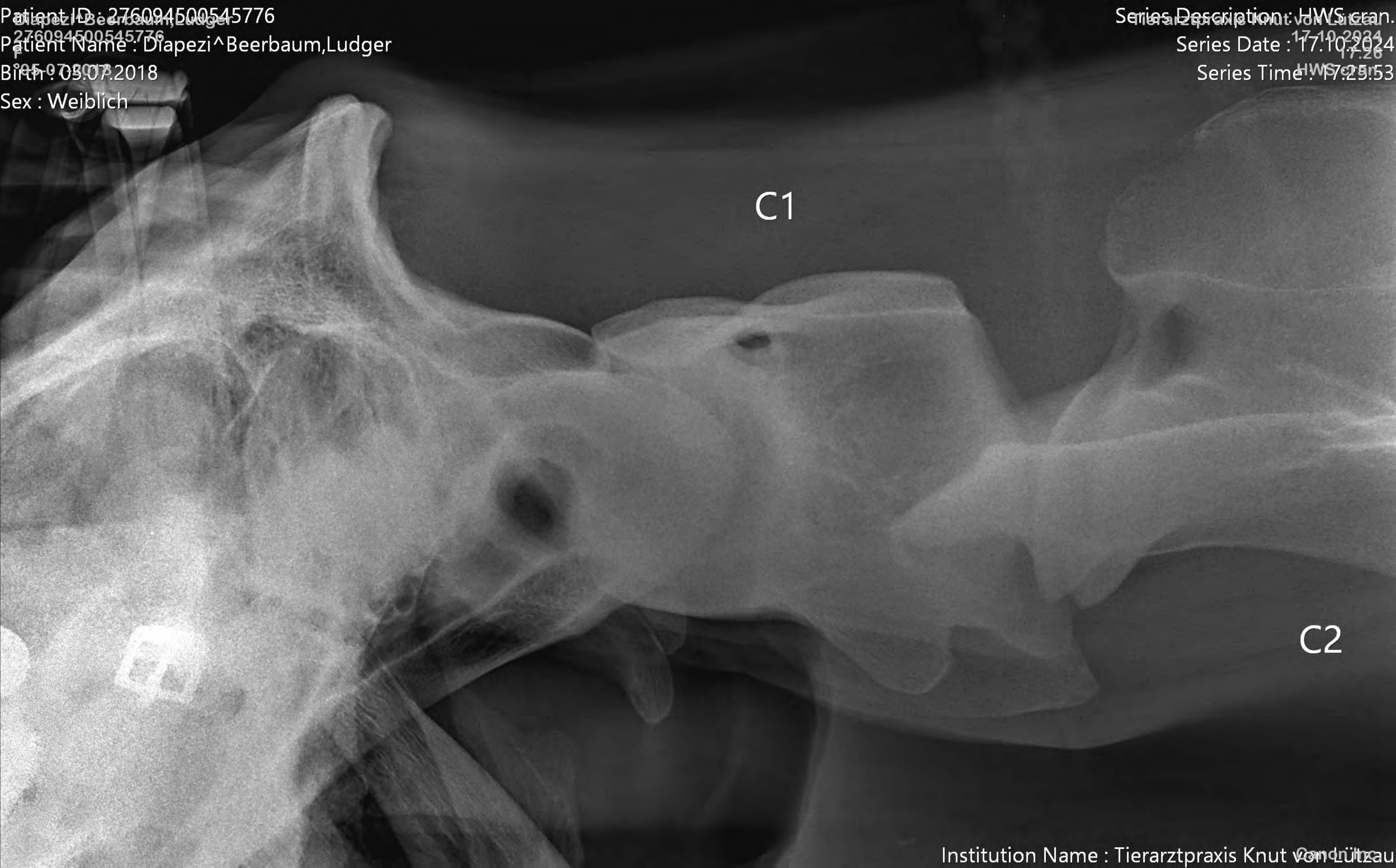

C1

C2

Institution Name : Tierarztpraxis Knut von Lützu

Patient ID : 276094500545776

Diapezi^Beerbaum,Ludger

Patient Name : Diapezi^Beerbaum,Ludger

Birth : 25.07.2018

Sex : Weiblich

Series Description : Oxspring vo. re.

Tierarztpraxis Knut von Lützu

Series Date : 17.10.2024

17:32

Series Time : 17.10.2024

R



Patient ID : 276094500545776

Patient Name : Diapezi^Beerbaum,Ludger

Birth : 25.07.2018

Sex : Weiblich

Series Description : Oxspring vo li

Tierarztpraxis Knut von Lützu

Series Date : 17.10.2024

Series Time : 17:32:05

